Axial Image



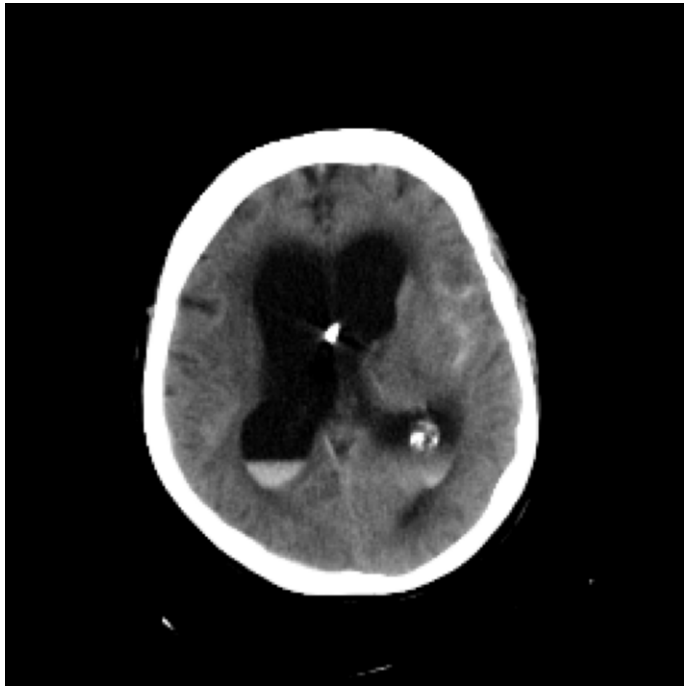

Axial Ground Truth



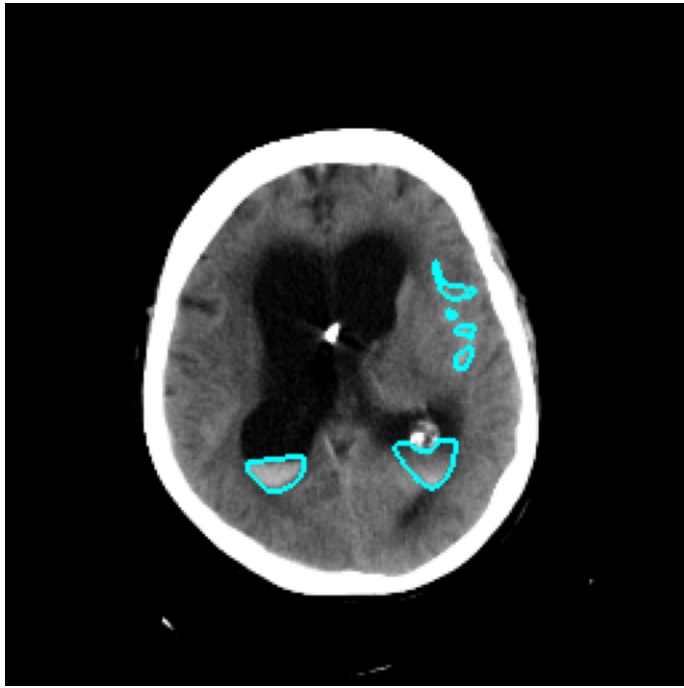

Axial Eval Composite

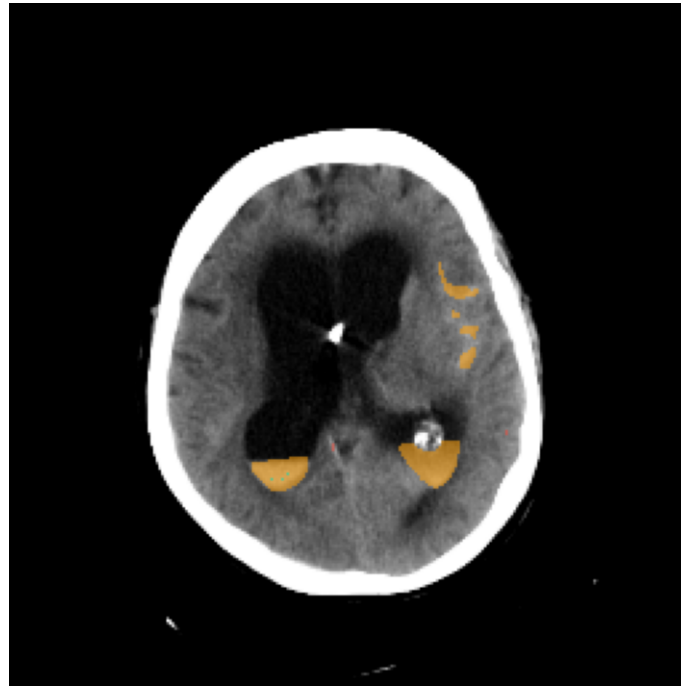

Patient: BHSD_0148
 Dice: 0.1274 | IoU: 0.0681
 Prec: 0.1426 | Rec: 0.1152 | Spec: 0.9993
 TP: 469 | FP: 2821 | FN: 3601 | TN: 4187413
 GT Vol: 4070 | Pred Vol: 3290
 Over-seg: +69.3% | Under-seg: -88.5%

Diagnosis:
 Severe under-segmentation; missed significant
 hemorrhage portions.

True Positive (TP)
 False Positive (FP)
 False Negative (FN)
 Ground Truth

Coronal Image



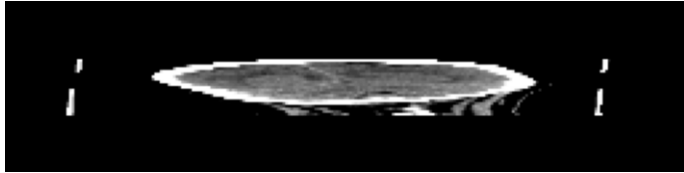

Coronal Ground Truth



Coronal Eval Composite



Sagittal Image



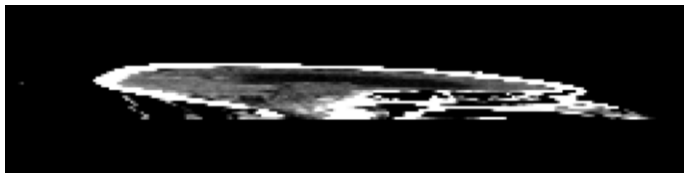

Sagittal Ground Truth



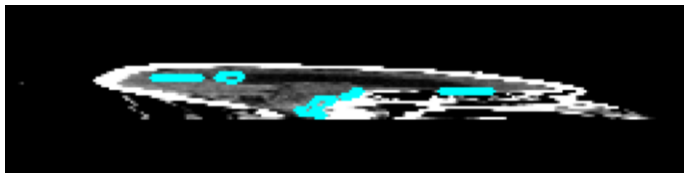

Sagittal Eval Composite

