Axial Image



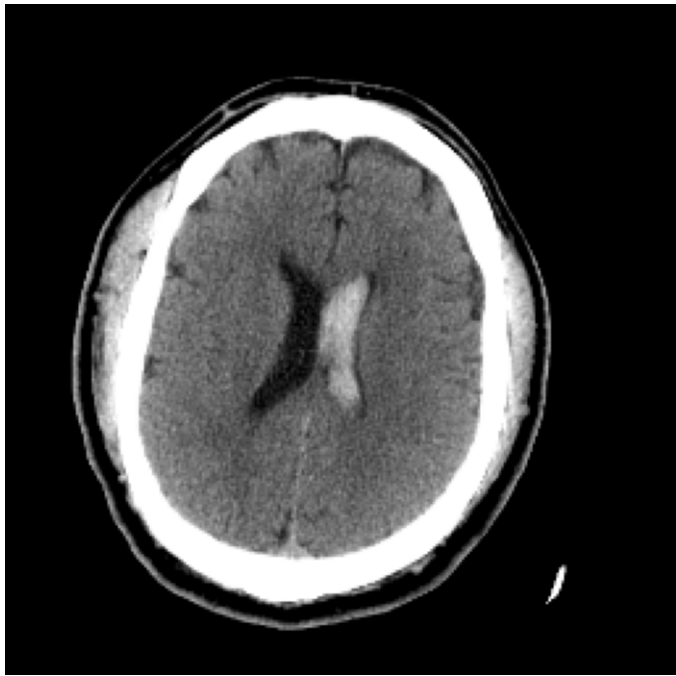

Axial Ground Truth



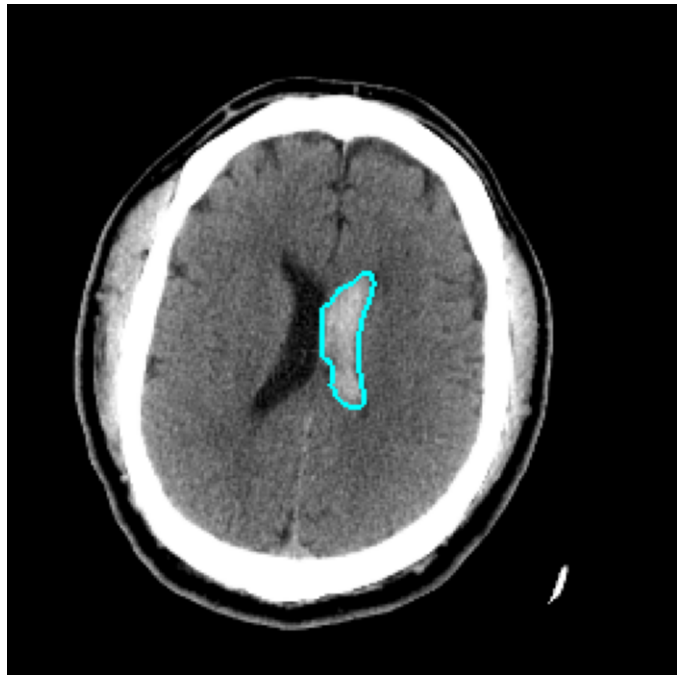

Axial Eval Composite

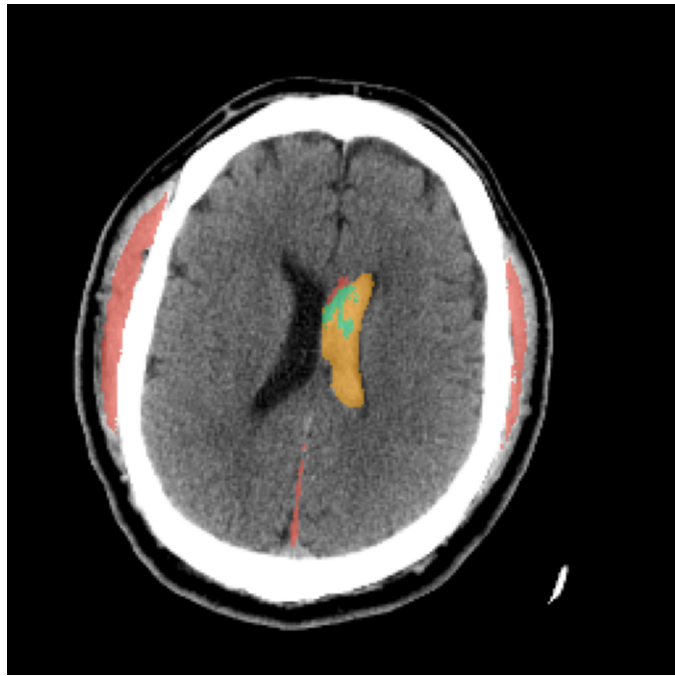

Patient: BHSD_0151
Dice: 0.0555 | IoU: 0.0285
Prec: 0.0317 | Rec: 0.2240 | Spec: 0.9960
TP: 549 | FP: 16783 | FN: 1902 | TN: 4175070
GT Vol: 2451 | Pred Vol: 17332
Over-seg: +684.7% | Under-seg: -77.6%

Diagnosis:
Severe over-segmentation; spurious false-positive clusters present.

True Positive (TP)
False Positive (FP)
False Negative (FN)
Ground Truth

Coronal Image



Coronal Ground Truth



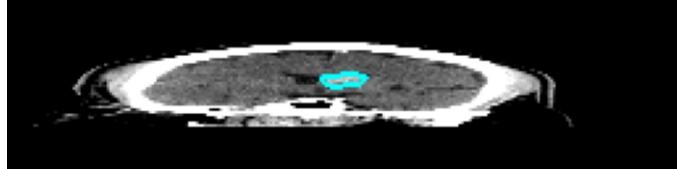

Coronal Eval Composite



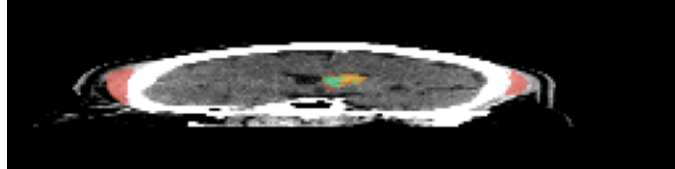

Sagittal Image



Sagittal Ground Truth



Sagittal Eval Composite

