Axial Image



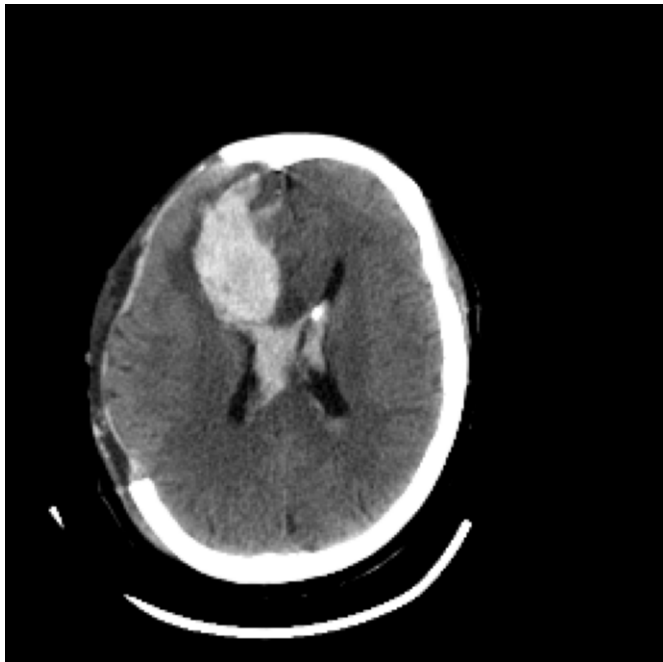

Axial Ground Truth



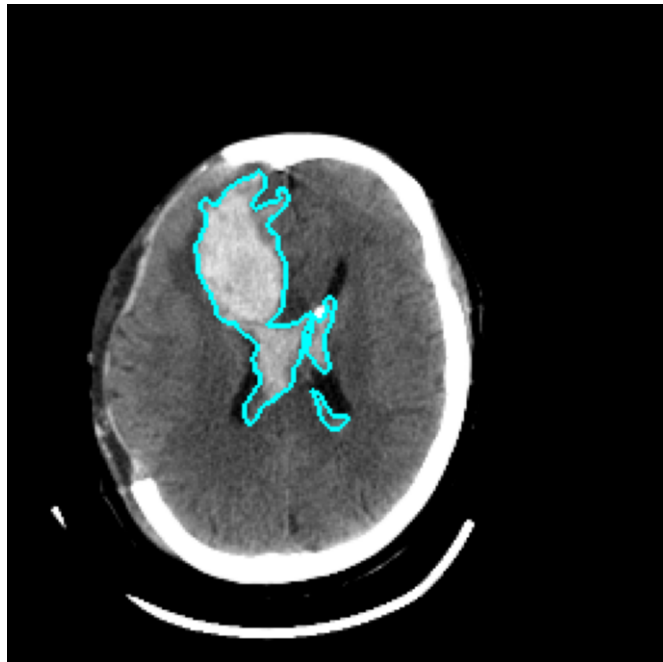

Axial Eval Composite



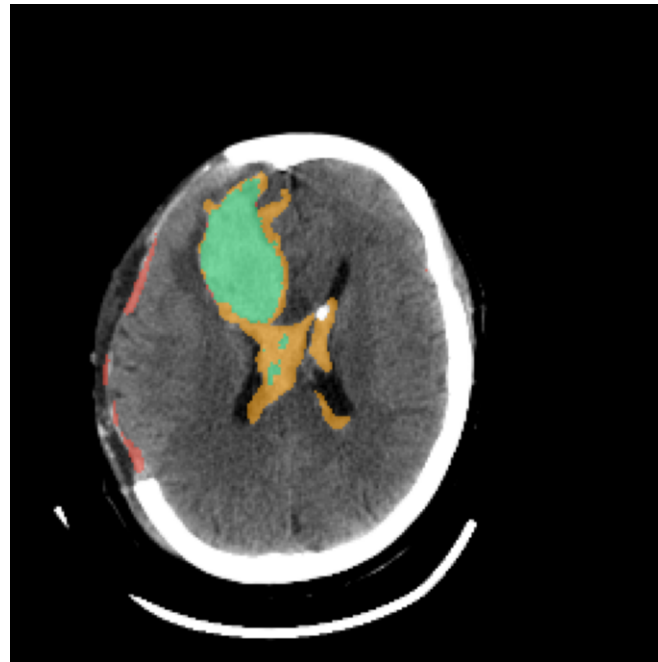

Patient: BHSD_0153
Dice: 0.5933 | IoU: 0.4217
Prec: 0.6911 | Rec: 0.5197 | Spec: 0.9990
TP: 9367 | FP: 4187 | FN: 8656 | TN: 4172094
GT Vol: 18023 | Pred Vol: 13554
Over-seg: +23.2% | Under-seg: -48.0%

Diagnosis:
Tendency toward under-segmentation; missing lesion boundaries.

True Positive (TP)
False Positive (FP)
False Negative (FN)
Ground Truth

Coronal Image



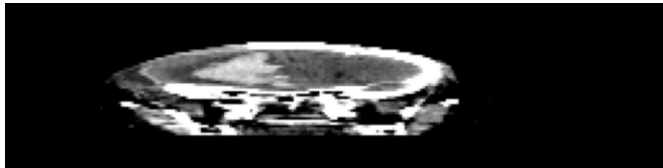

Coronal Ground Truth



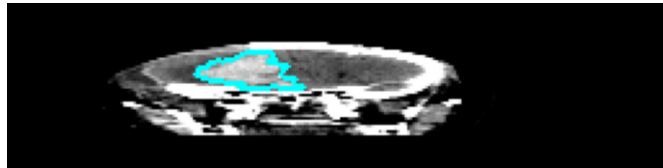

Coronal Eval Composite



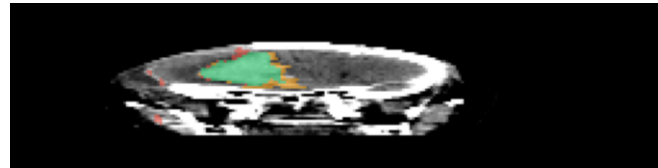

Sagittal Image



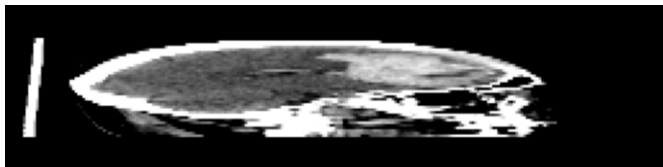

Sagittal Ground Truth



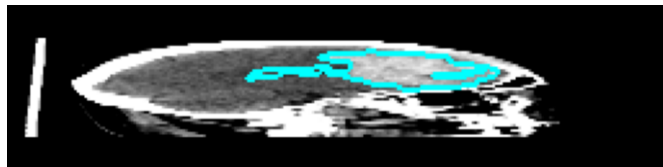

Sagittal Eval Composite

