Axial Image



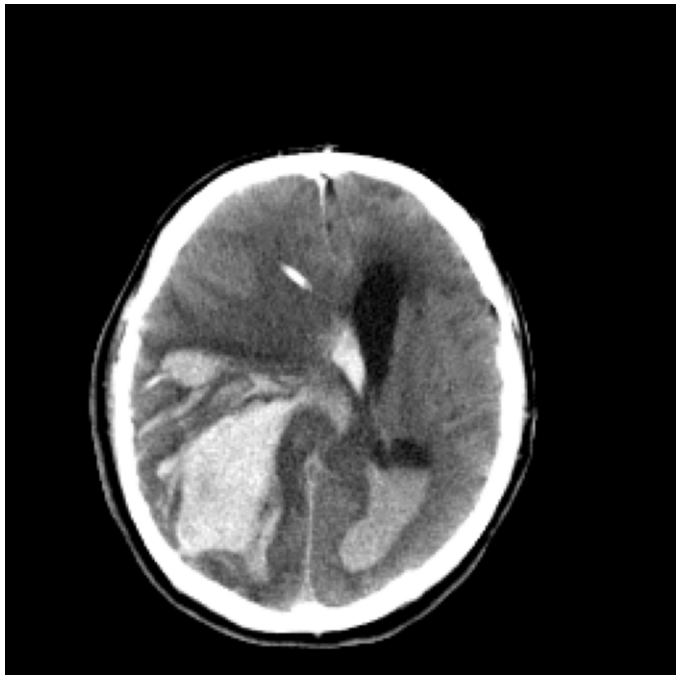

Axial Ground Truth



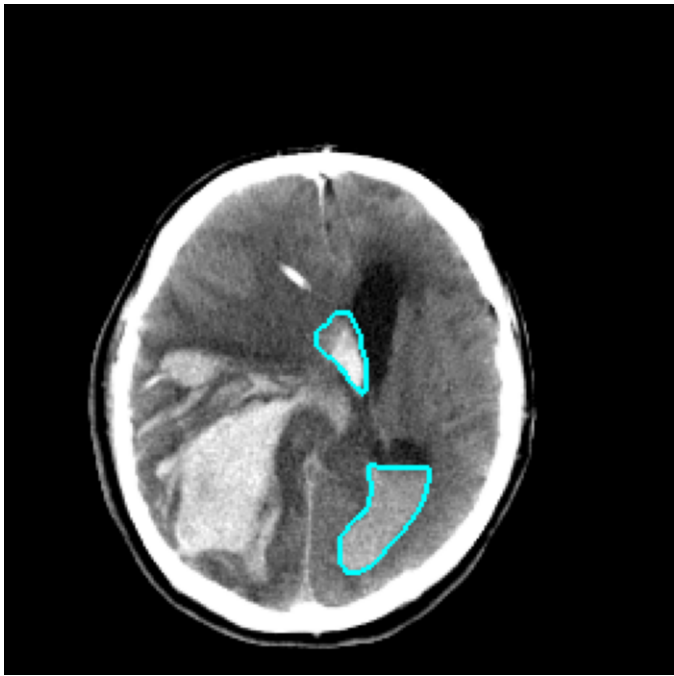

Axial Eval Composite

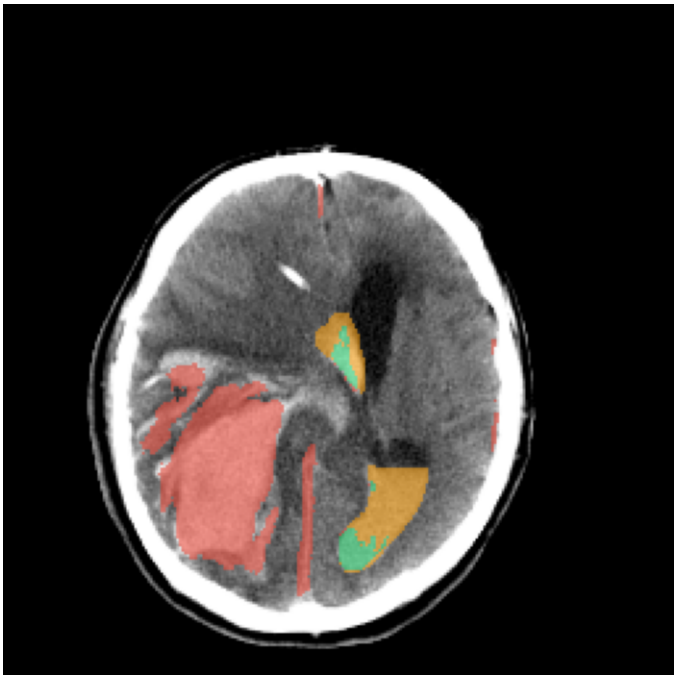

Patient: BHSD_0154
Dice: 0.0557 | IoU: 0.0287
Prec: 0.0331 | Rec: 0.1763 | Spec: 0.9915
TP: 1223 | FP: 35741 | FN: 5713 | TN: 4151627
GT Vol: 6936 | Pred Vol: 36964
Over-seg: +515.3% | Under-seg: -82.4%

Diagnosis:
Severe over-segmentation; spurious false-positive clusters present.

- True Positive (TP)
- False Positive (FP)
- False Negative (FN)
- Ground Truth

Coronal Image



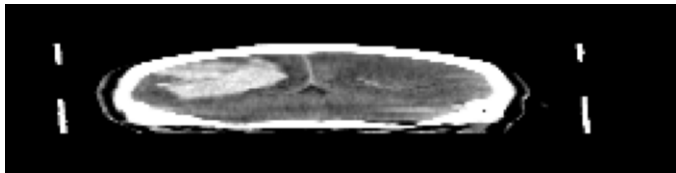

Coronal Ground Truth



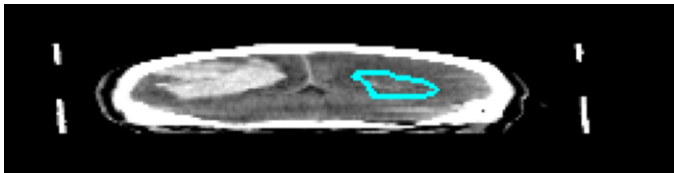

Coronal Eval Composite



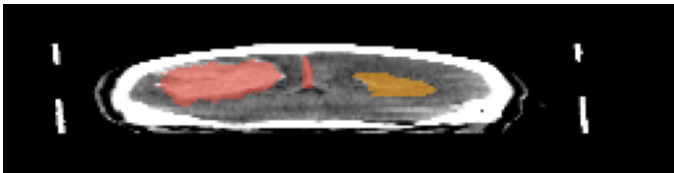

Sagittal Image



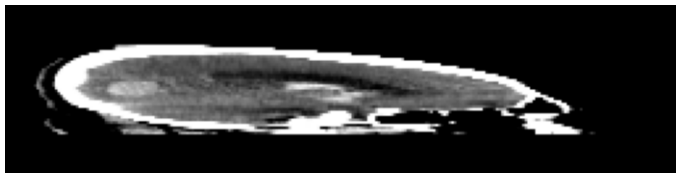

Sagittal Ground Truth



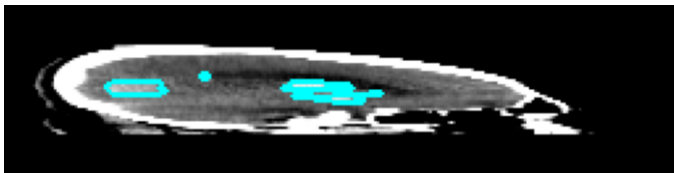

Sagittal Eval Composite

