Axial Image



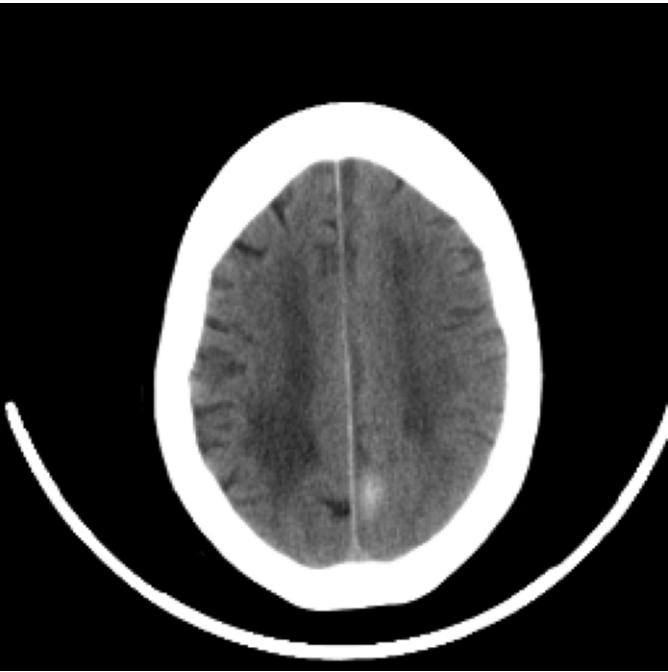

Axial Ground Truth



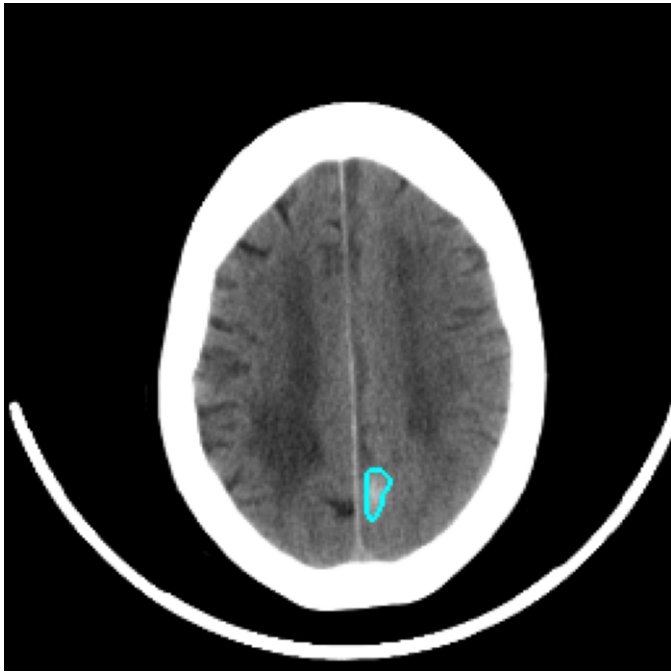

Axial Eval Composite



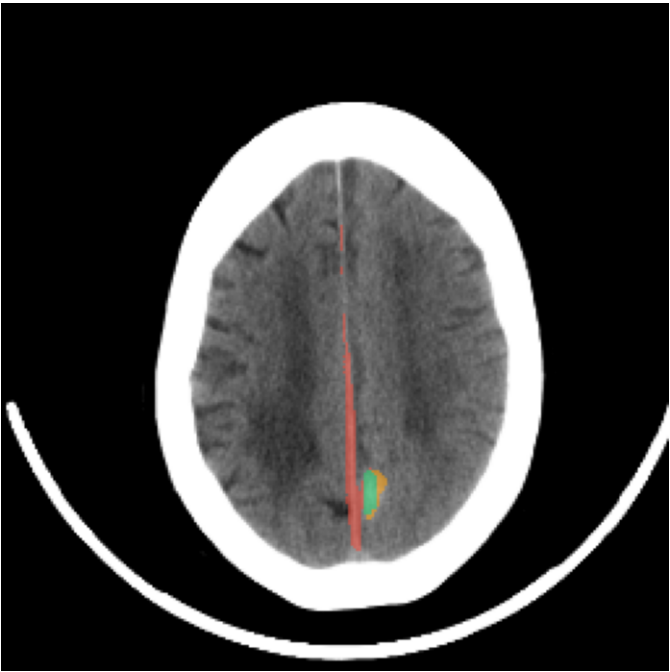

Patient: BHSD_0159
Dice: 0.1116 | IoU: 0.0591
Prec: 0.0604 | Rec: 0.7297 | Spec: 0.9987
TP: 351 | FP: 5461 | FN: 130 | TN: 4188362
GT Vol: 481 | Pred Vol: 5812
Over-seg: +1135.3% | Under-seg: -27.0%

Diagnosis:
Model struggled to segment small lesion structure.

- True Positive (TP)
- False Positive (FP)
- False Negative (FN)
- Ground Truth

Coronal Image



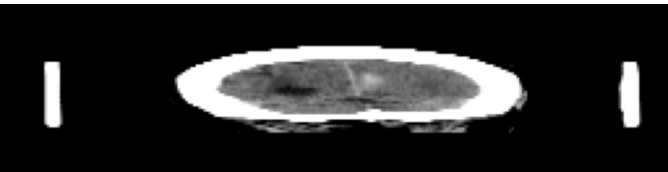

Coronal Ground Truth



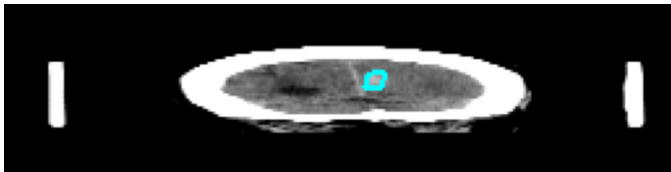

Coronal Eval Composite



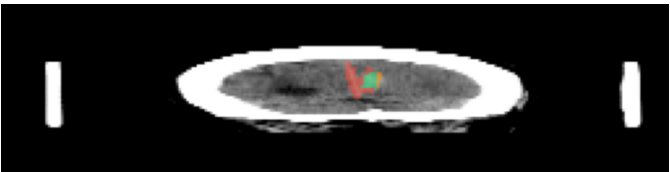

Sagittal Image



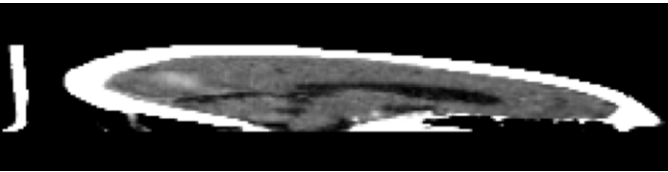

Sagittal Ground Truth



Sagittal Eval Composite

