Axial Image



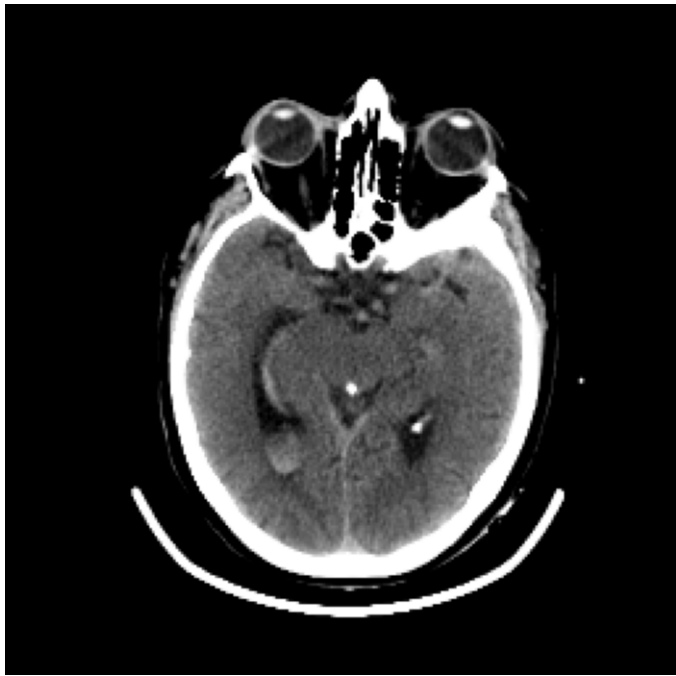

Axial Ground Truth



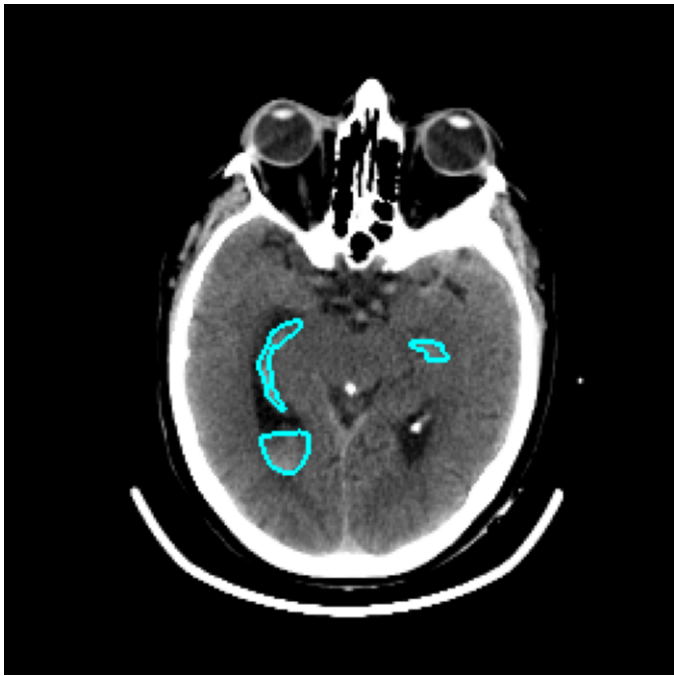

Axial Eval Composite

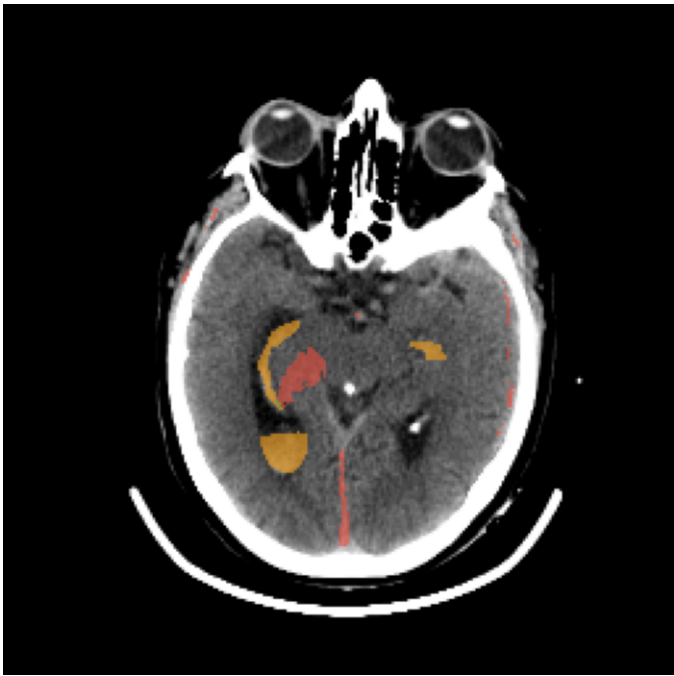

Patient: BHSD_0164
Dice: 0.0500 | IoU: 0.0257
Prec: 0.0313 | Rec: 0.1249 | Spec: 0.9977
TP: 305 | FP: 9441 | FN: 2137 | TN: 4182421
GT Vol: 2442 | Pred Vol: 9746
Over-seg: +386.6% | Under-seg: -87.5%

Diagnosis:
Severe over-segmentation; spurious false-positive clusters present.

- True Positive (TP)
- False Positive (FP)
- False Negative (FN)
- Ground Truth

Coronal Image



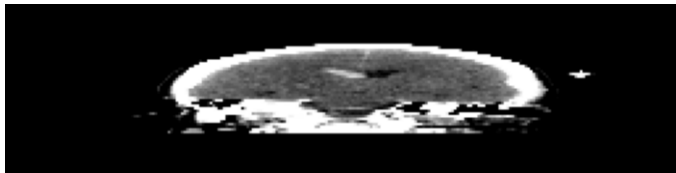

Coronal Ground Truth



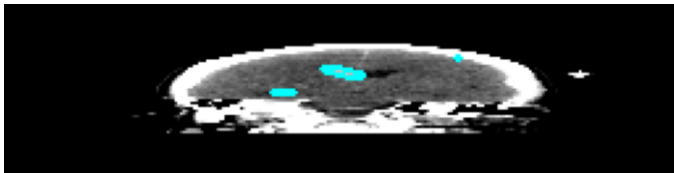

Coronal Eval Composite



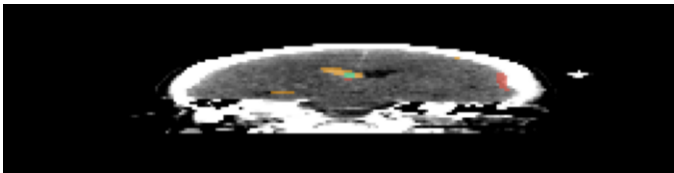

Sagittal Image



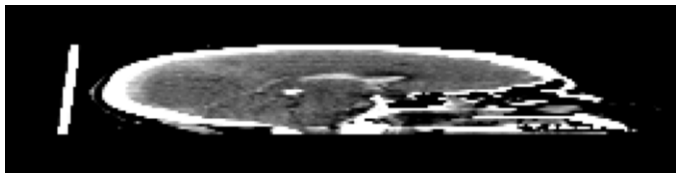

Sagittal Ground Truth



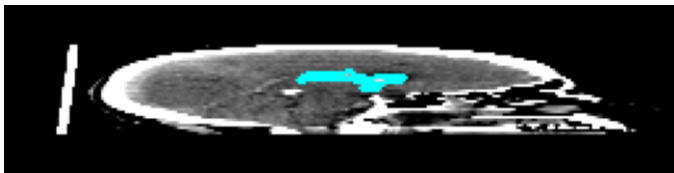

Sagittal Eval Composite

