Axial Image



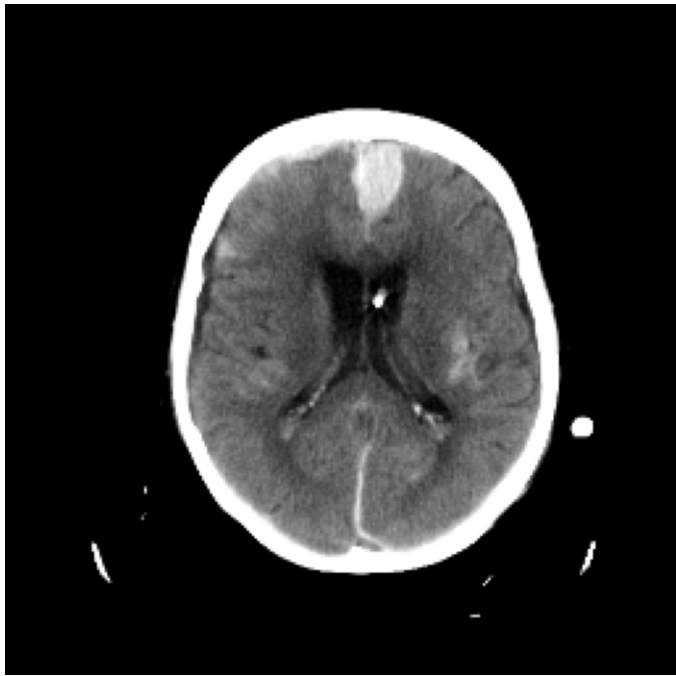

Axial Ground Truth



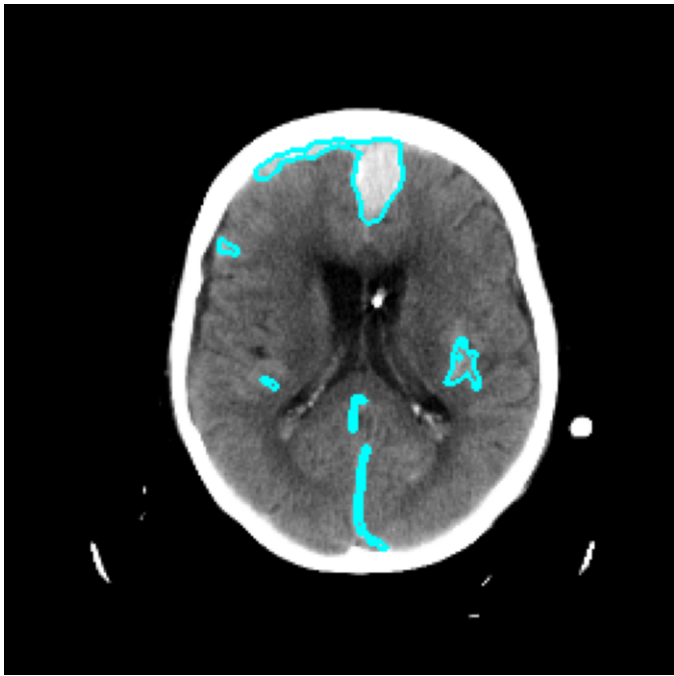

Axial Eval Composite



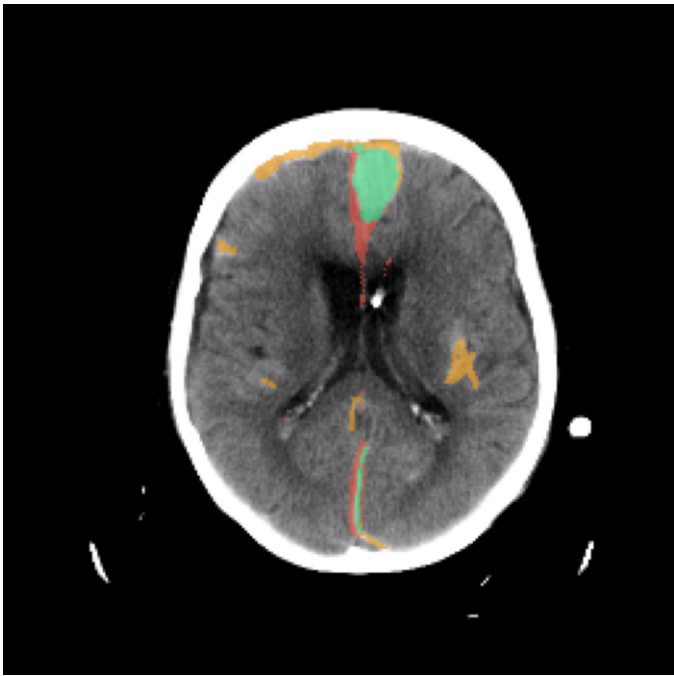

Patient: BHSD_0170
Dice: 0.4259 | IoU: 0.2706
Prec: 0.3718 | Rec: 0.4983 | Spec: 0.9984
TP: 3913 | FP: 6611 | FN: 3939 | TN: 4179841
GT Vol: 7852 | Pred Vol: 10524
Over-seg: +84.2% | Under-seg: -50.2%

Diagnosis:
Severe over-segmentation; spurious false-positive clusters present.

- True Positive (TP)
- False Positive (FP)
- False Negative (FN)
- Ground Truth

Coronal Image



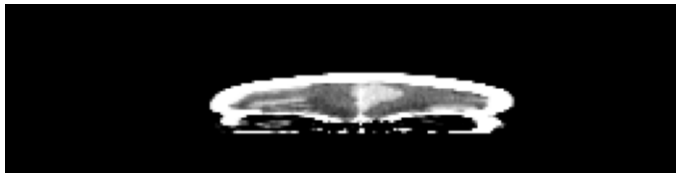

Coronal Ground Truth



Coronal Eval Composite



Sagittal Image



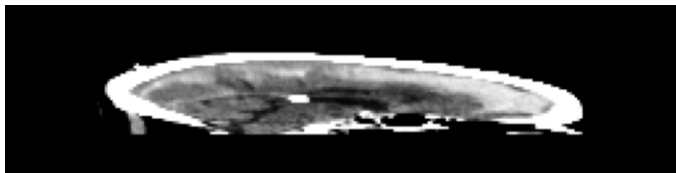

Sagittal Ground Truth



Sagittal Eval Composite

