Axial Image



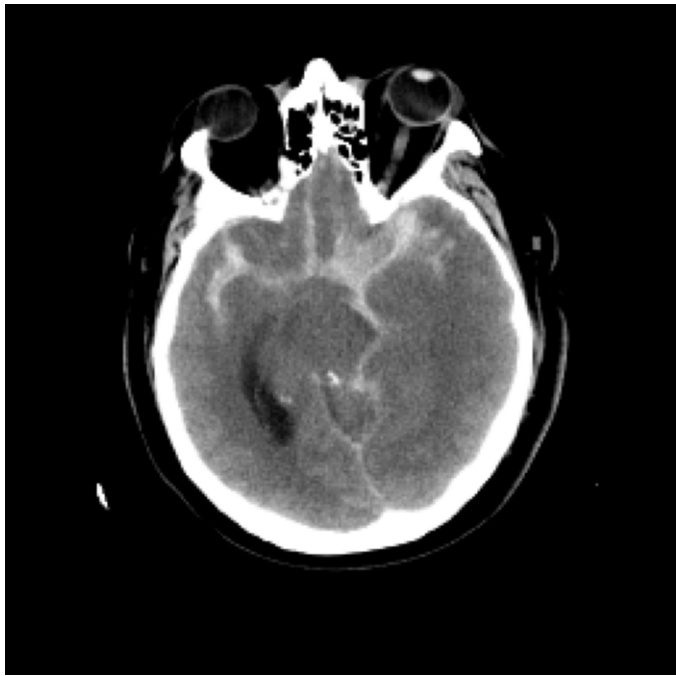

Axial Ground Truth



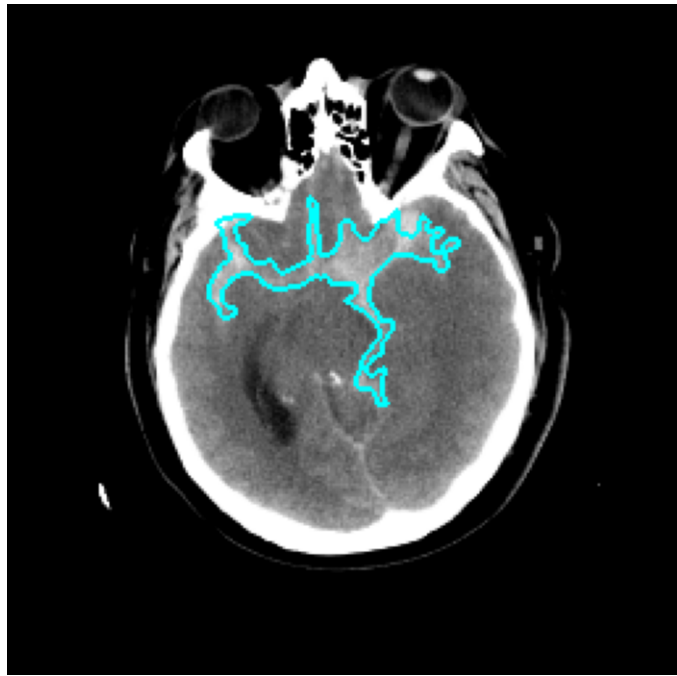

Axial Eval Composite



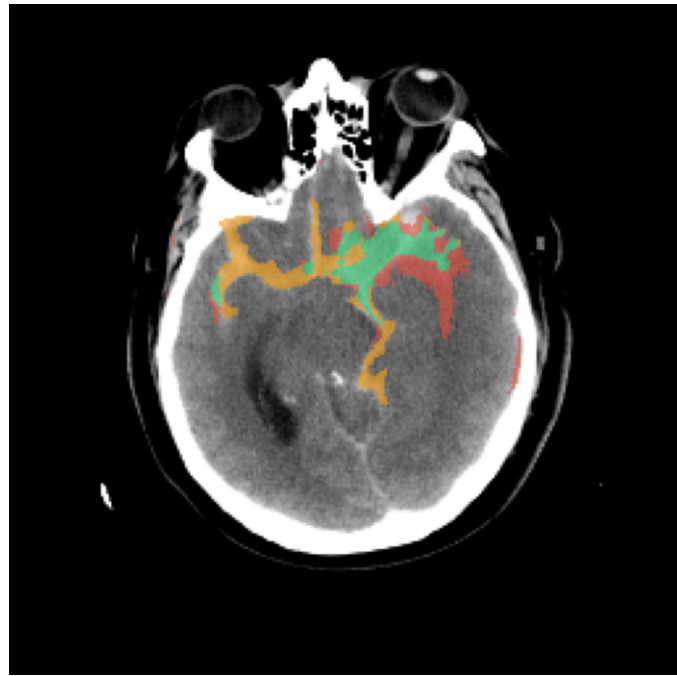

Patient: BHSD_0174
Dice: 0.1228 | IoU: 0.0654
Prec: 0.0838 | Rec: 0.2295 | Spec: 0.9951
TP: 1880 | FP: 20559 | FN: 6312 | TN: 4165553
GT Vol: 8192 | Pred Vol: 22439
Over-seg: +251.0% | Under-seg: -77.1%

Diagnosis:
Severe over-segmentation; spurious false-positive clusters present.

- True Positive (TP)
- False Positive (FP)
- False Negative (FN)
- Ground Truth

Coronal Image



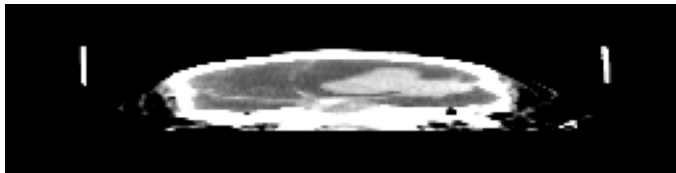

Coronal Ground Truth



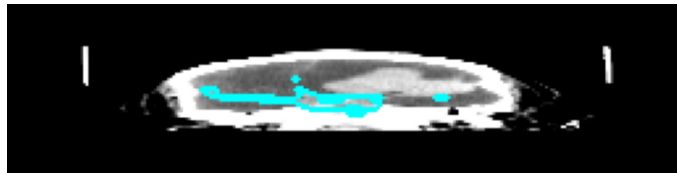

Coronal Eval Composite



Sagittal Image



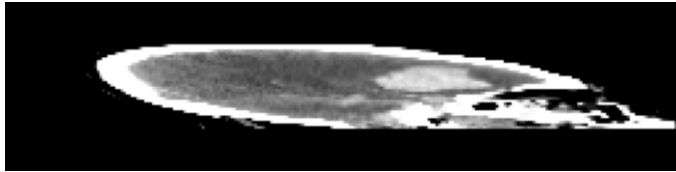

Sagittal Ground Truth



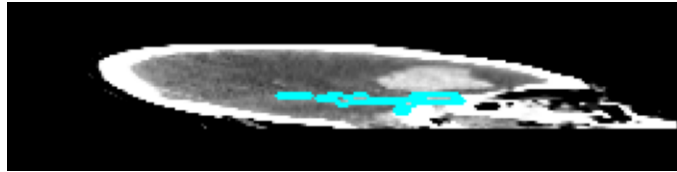

Sagittal Eval Composite

