Axial Image



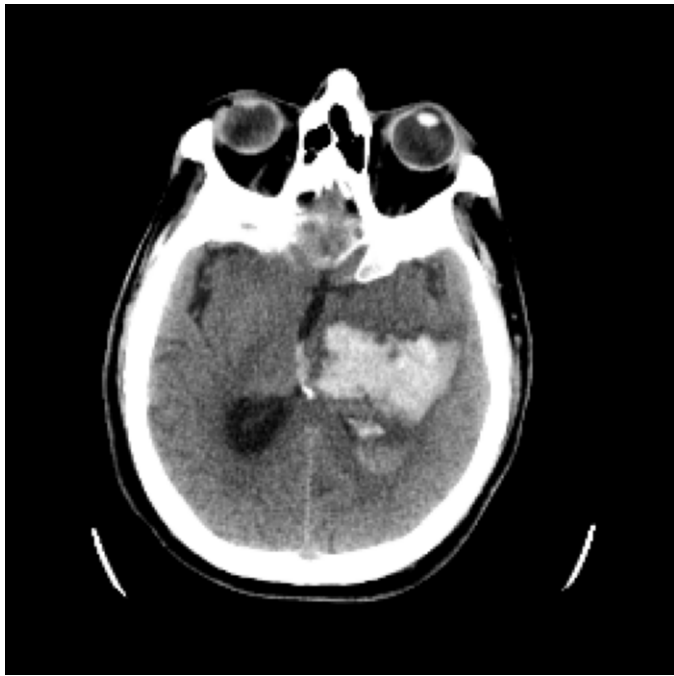

Axial Ground Truth



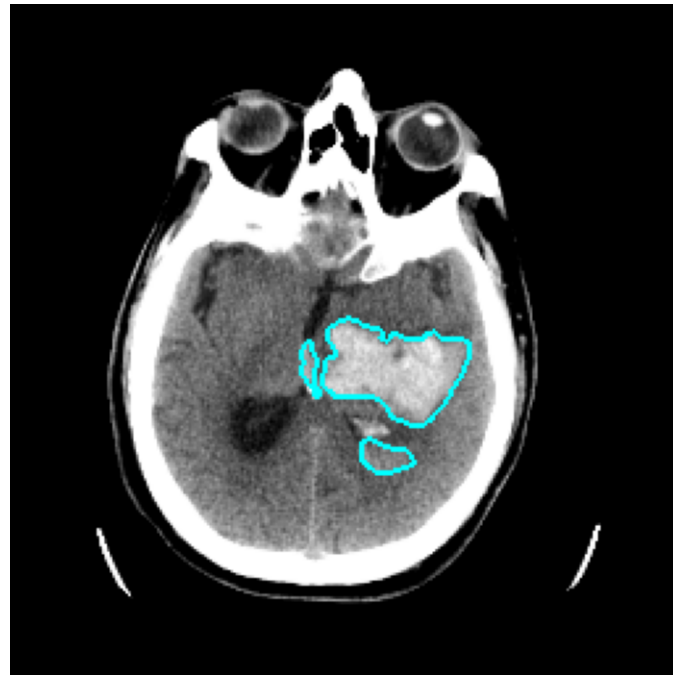

Axial Eval Composite



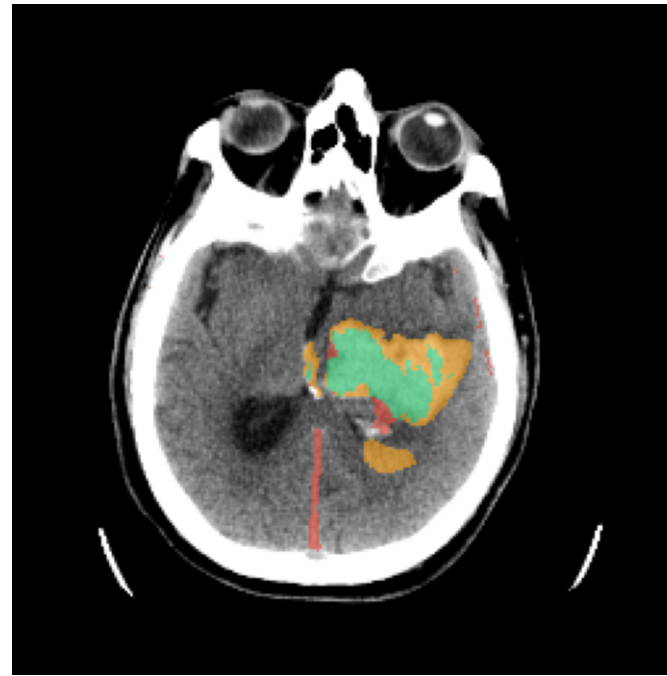

Patient: BHSD_0176
 Dice: 0.4763 | IoU: 0.3126
 Prec: 0.4541 | Rec: 0.5008 | Spec: 0.9987
 TP: 4383 | FP: 5270 | FN: 4369 | TN: 4180282
 GT Vol: 8752 | Pred Vol: 9653
 Over-seg: +60.2% | Under-seg: -49.9%

Diagnosis:
 Severe over-segmentation; spurious false-positive clusters present.

True Positive (TP)
 False Positive (FP)
 False Negative (FN)
 Ground Truth

Coronal Image



Coronal Ground Truth



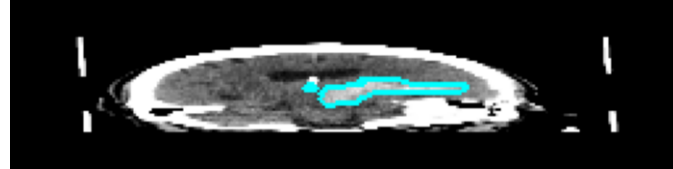

Coronal Eval Composite



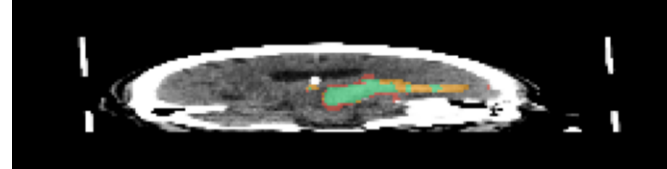

Sagittal Image



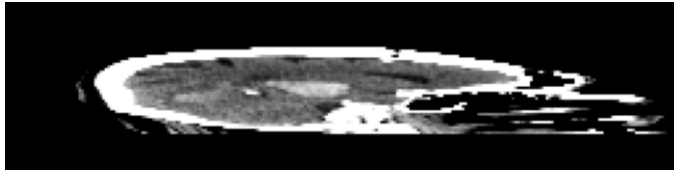

Sagittal Ground Truth



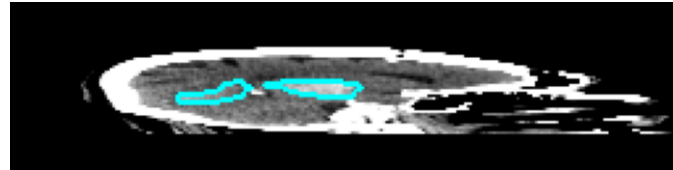

Sagittal Eval Composite

