Axial Image



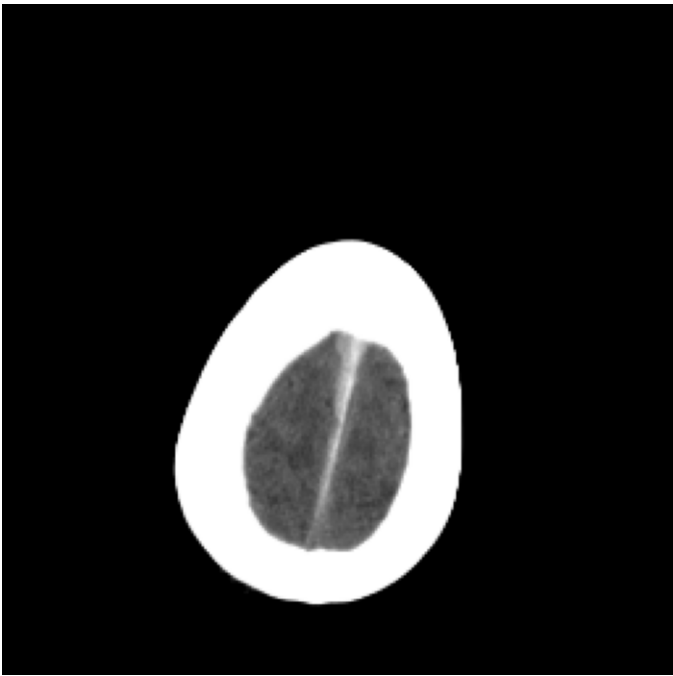

Axial Ground Truth



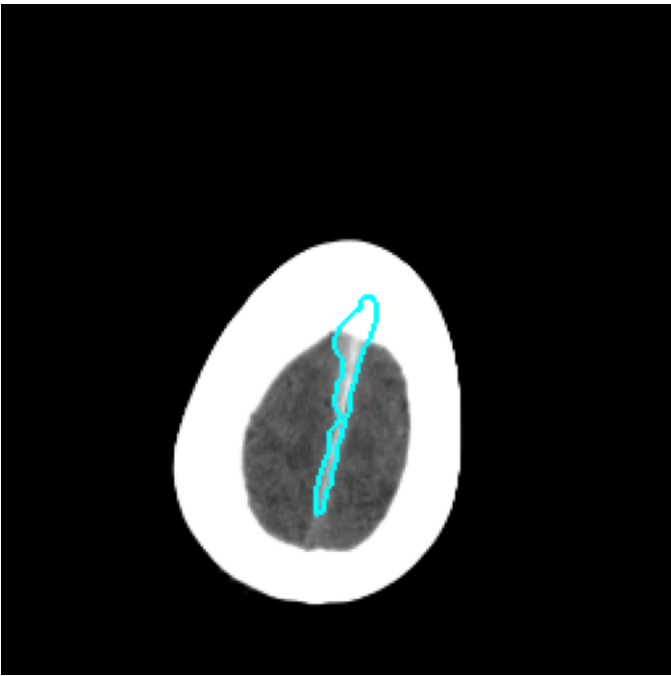

Axial Eval Composite

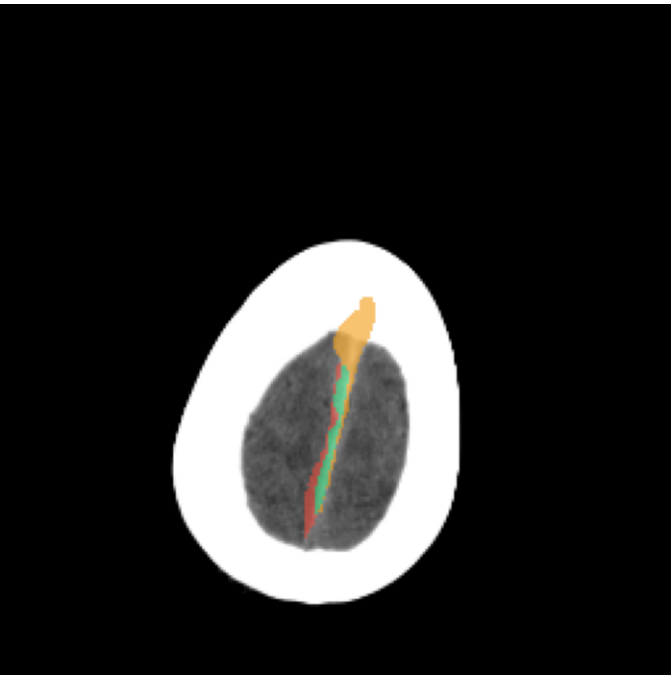

Patient: BHSD_0177
Dice: 0.3955 | IoU: 0.2465
Prec: 0.2742 | Rec: 0.7090 | Spec: 0.9985
TP: 2358 | FP: 6241 | FN: 968 | TN: 4184737
GT Vol: 3326 | Pred Vol: 8599
Over-seg: +187.6% | Under-seg: -29.1%

Diagnosis:
Severe over-segmentation; spurious false-positive clusters present.

- True Positive (TP)
- False Positive (FP)
- False Negative (FN)
- Ground Truth

Coronal Image



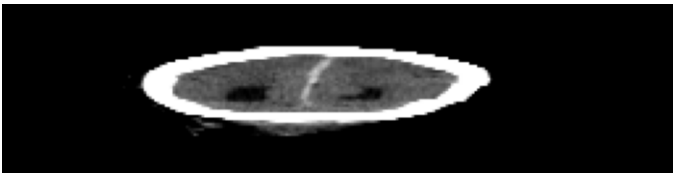

Coronal Ground Truth



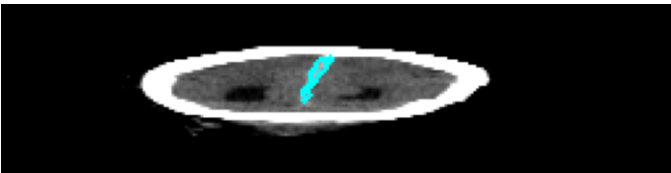

Coronal Eval Composite



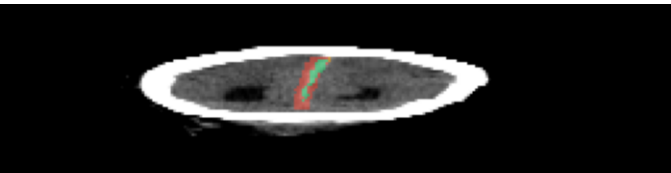

Sagittal Image



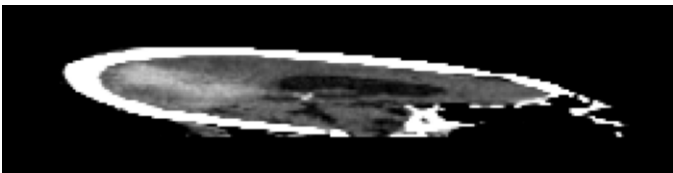

Sagittal Ground Truth



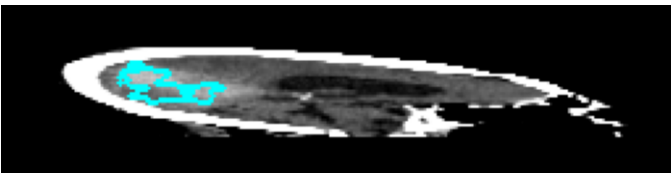

Sagittal Eval Composite

