Axial Image



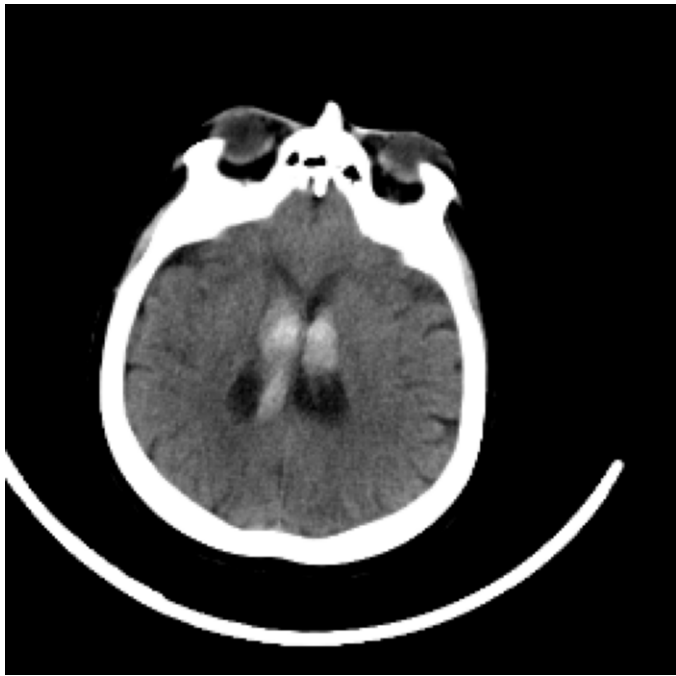

Axial Ground Truth



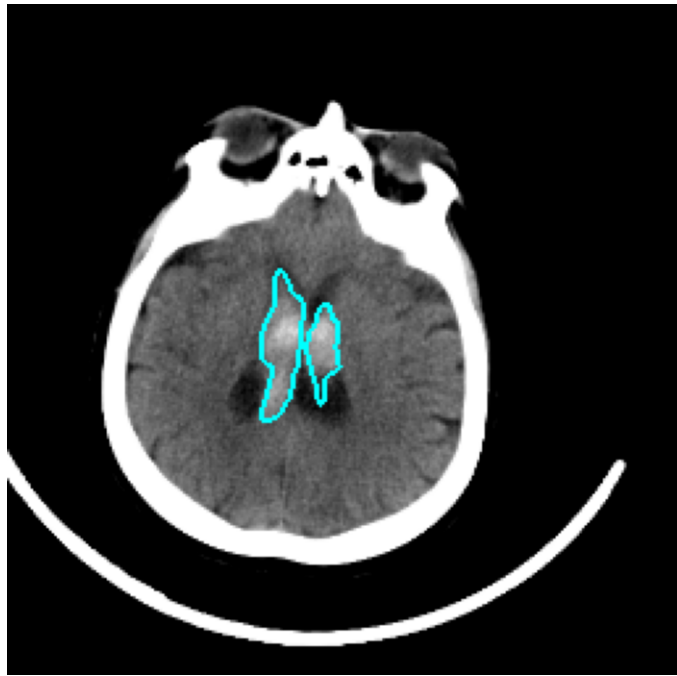

Axial Eval Composite



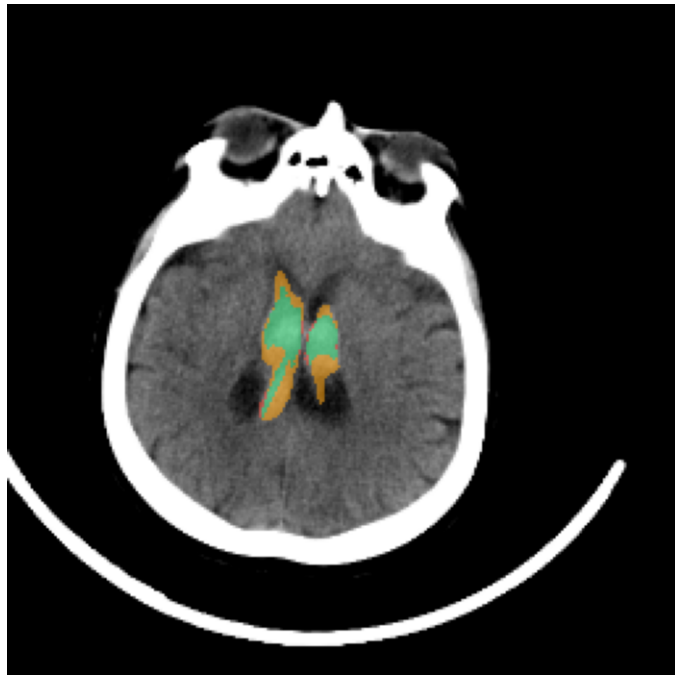

Patient: BHSD_0181
Dice: 0.3580 | IoU: 0.2180
Prec: 0.2989 | Rec: 0.4463 | Spec: 0.9983
TP: 3101 | FP: 7275 | FN: 3847 | TN: 4180081
GT Vol: 6948 | Pred Vol: 10376
Over-seg: +104.7% | Under-seg: -55.4%

Diagnosis:
Severe over-segmentation; spurious false-positive clusters present.

True Positive (TP)
False Positive (FP)
False Negative (FN)
Ground Truth

Coronal Image



Coronal Ground Truth



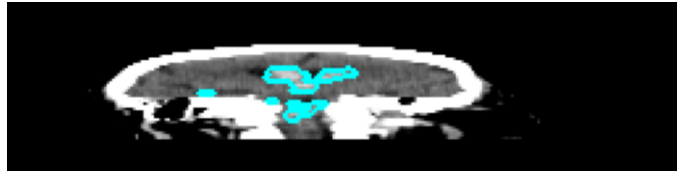

Coronal Eval Composite



Sagittal Image



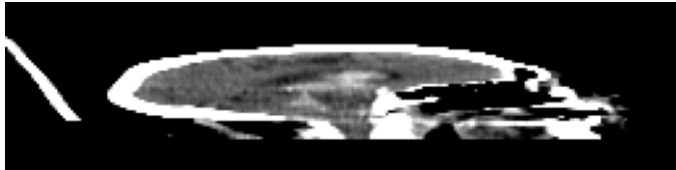

Sagittal Ground Truth



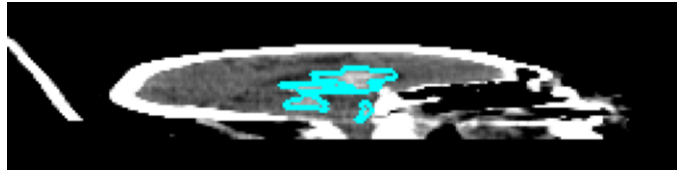

Sagittal Eval Composite

