Axial Image



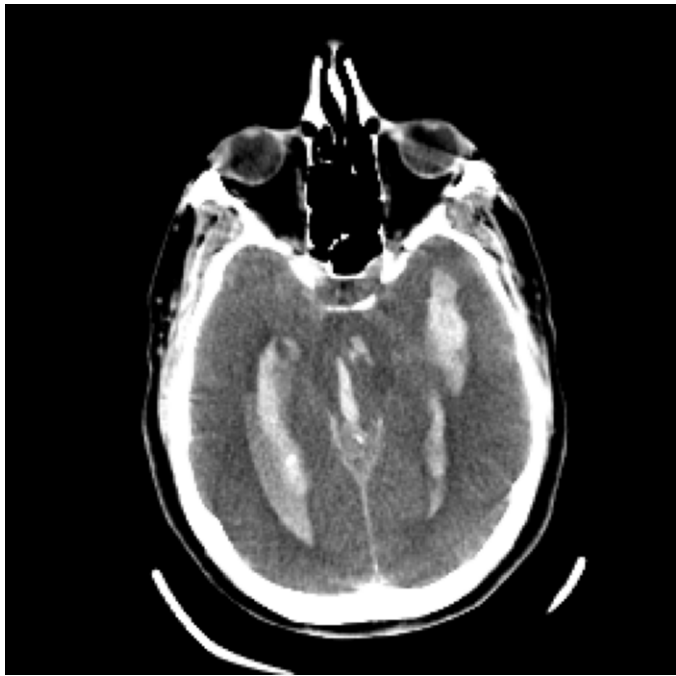

Axial Ground Truth



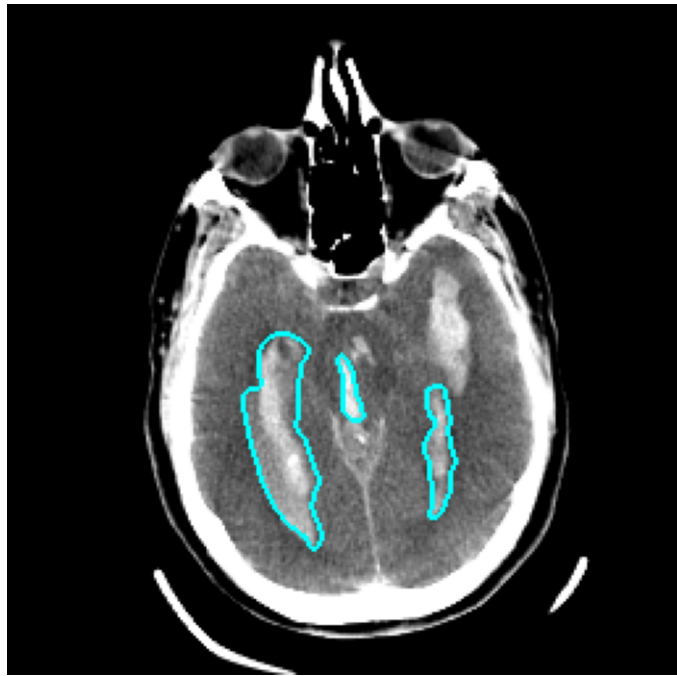

Axial Eval Composite

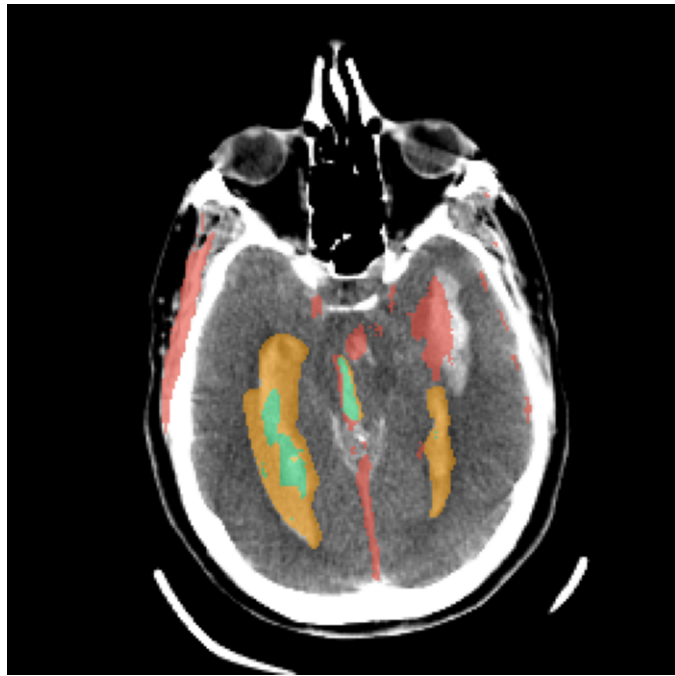

Patient: BHSD_0182
Dice: 0.2424 | IoU: 0.1379
Prec: 0.1731 | Rec: 0.4042 | Spec: 0.9945
TP: 4832 | FP: 23089 | FN: 7121 | TN: 4159262
GT Vol: 11953 | Pred Vol: 27921
Over-seg: +193.2% | Under-seg: -59.6%

Diagnosis:
Severe over-segmentation; spurious false-positive clusters present.

True Positive (TP)
False Positive (FP)
False Negative (FN)
Ground Truth

Coronal Image



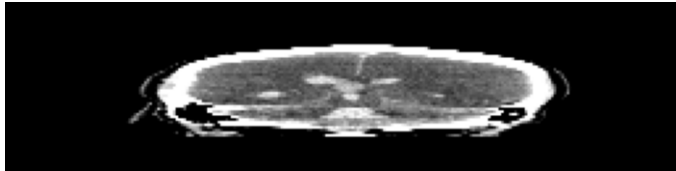

Coronal Ground Truth



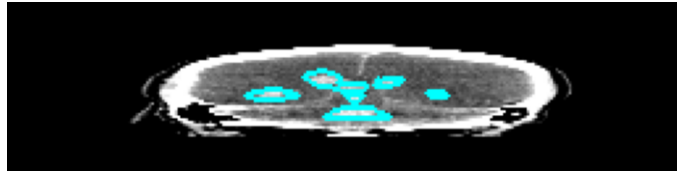

Coronal Eval Composite



Sagittal Image



Sagittal Ground Truth



Sagittal Eval Composite

