Axial Image



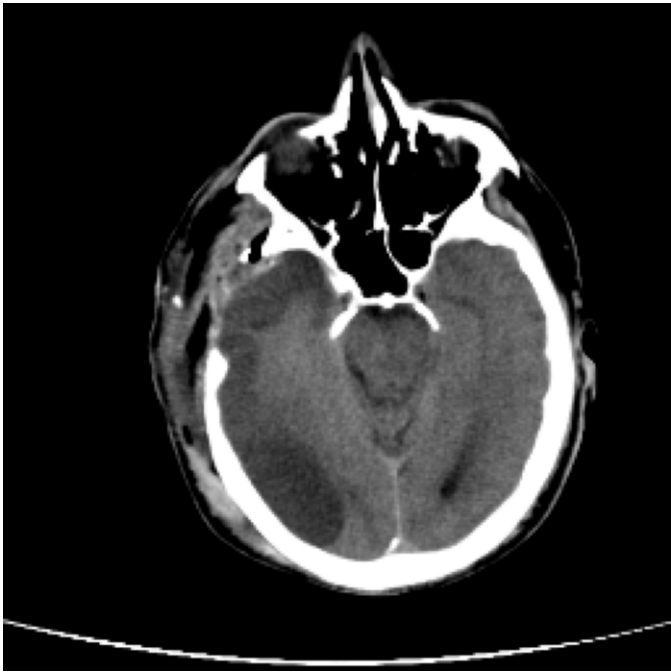

Axial Ground Truth



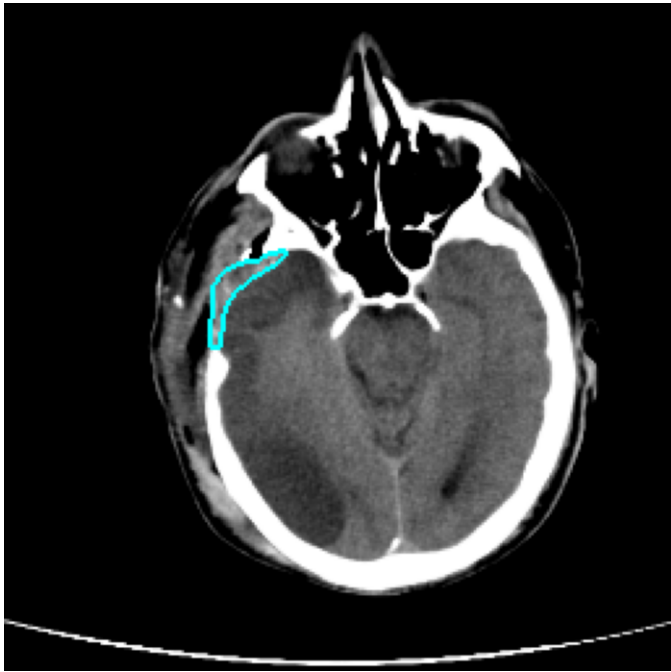

Axial Eval Composite



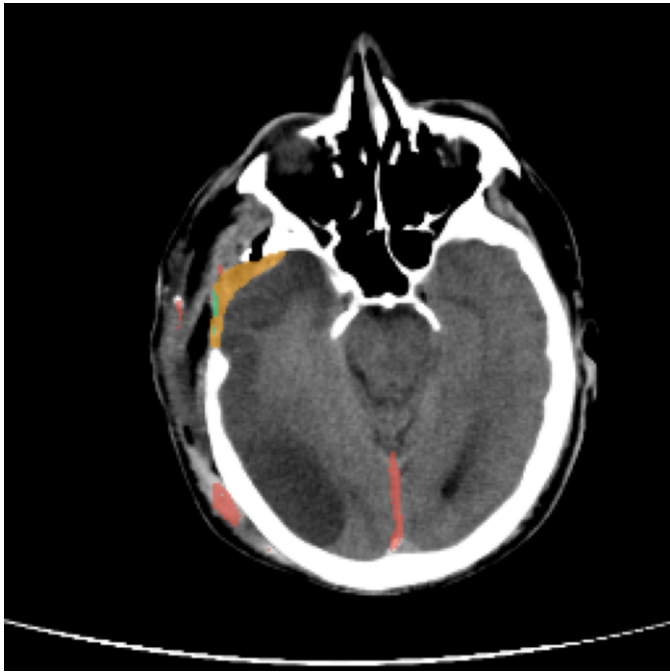

Patient: BHSD_0184
Dice: 0.0129 | IoU: 0.0065
Prec: 0.0072 | Rec: 0.0595 | Spec: 0.9982
TP: 56 | FP: 7698 | FN: 885 | TN: 4185665
GT Vol: 941 | Pred Vol: 7754
Over-seg: +818.1% | Under-seg: -94.0%

Diagnosis:
Model struggled to segment small lesion structure.

- True Positive (TP)
- False Positive (FP)
- False Negative (FN)
- Ground Truth

Coronal Image



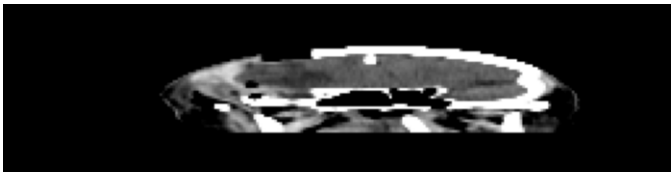

Coronal Ground Truth



Coronal Eval Composite



Sagittal Image



Sagittal Ground Truth



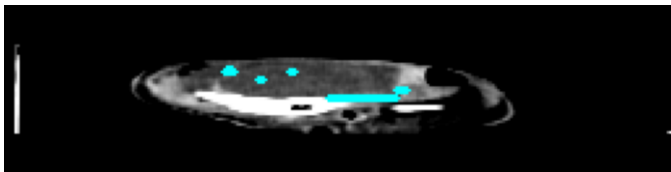

Sagittal Eval Composite

