Axial Image



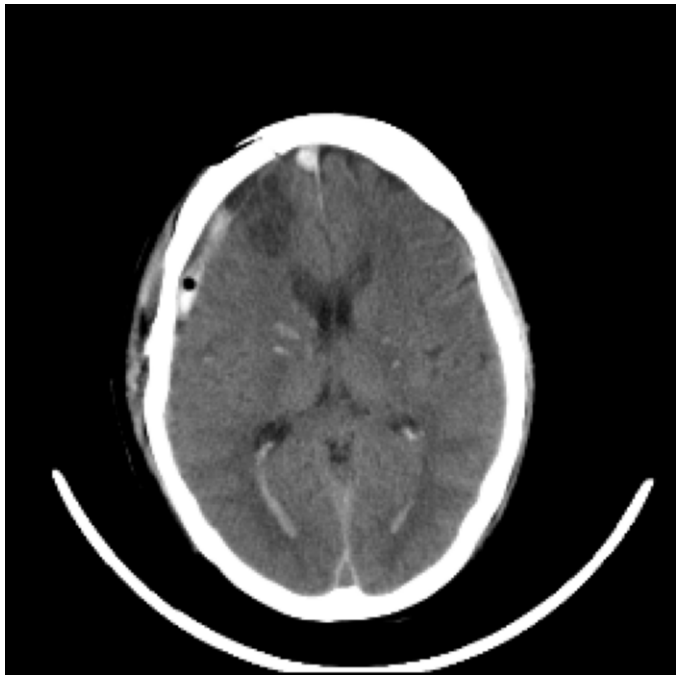

Axial Ground Truth



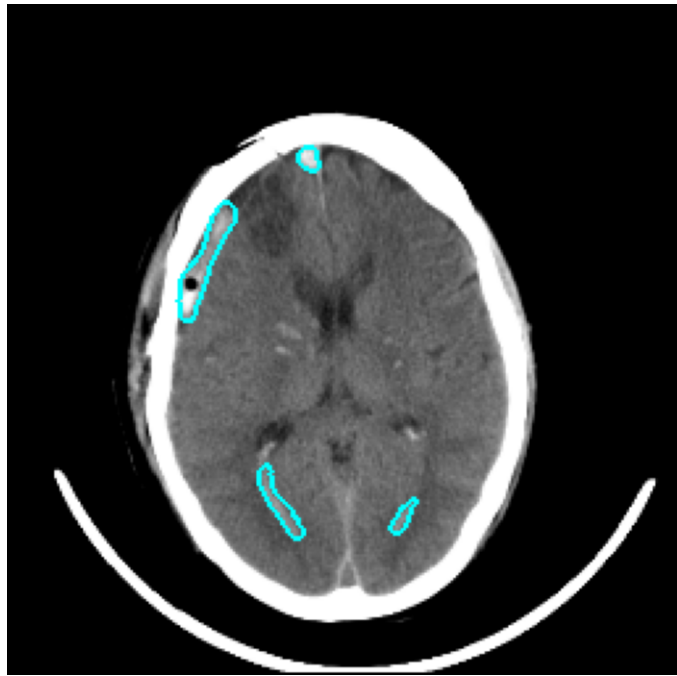

Axial Eval Composite

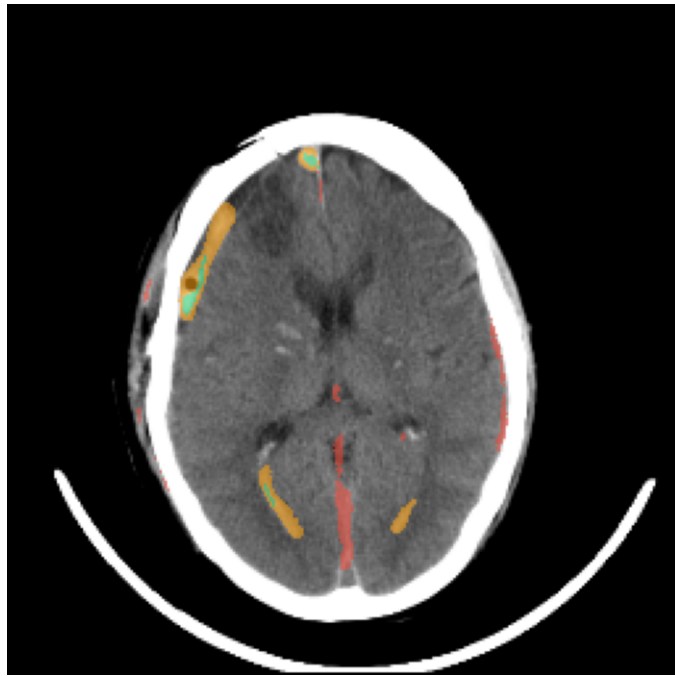

Patient: BHSD_0185
Dice: 0.0907 | IoU: 0.0475
Prec: 0.0802 | Rec: 0.1042 | Spec: 0.9984
TP: 589 | FP: 6751 | FN: 5065 | TN: 4181899
GT Vol: 5654 | Pred Vol: 7340
Over-seg: +119.4% | Under-seg: -89.6%

Diagnosis:
Severe over-segmentation; spurious false-positive clusters present.

True Positive (TP)
False Positive (FP)
False Negative (FN)
Ground Truth

Coronal Image



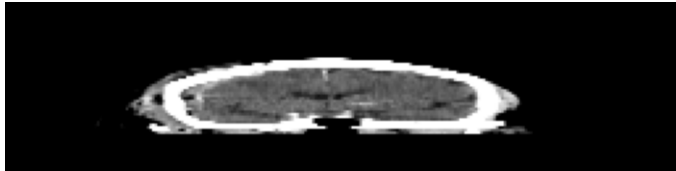

Coronal Ground Truth



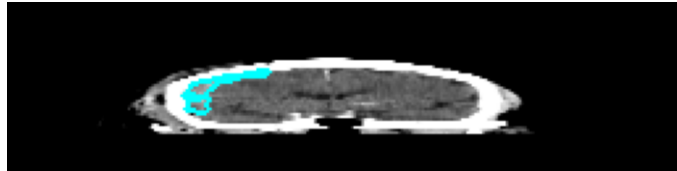

Coronal Eval Composite



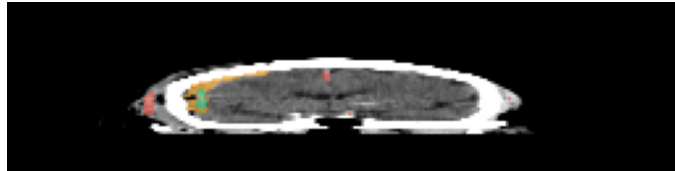

Sagittal Image



Sagittal Ground Truth



Sagittal Eval Composite

