Axial Image



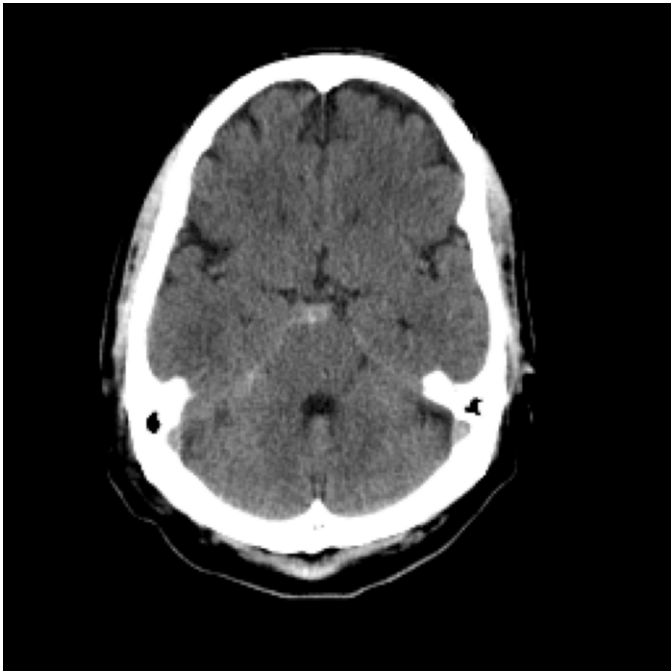

Axial Ground Truth



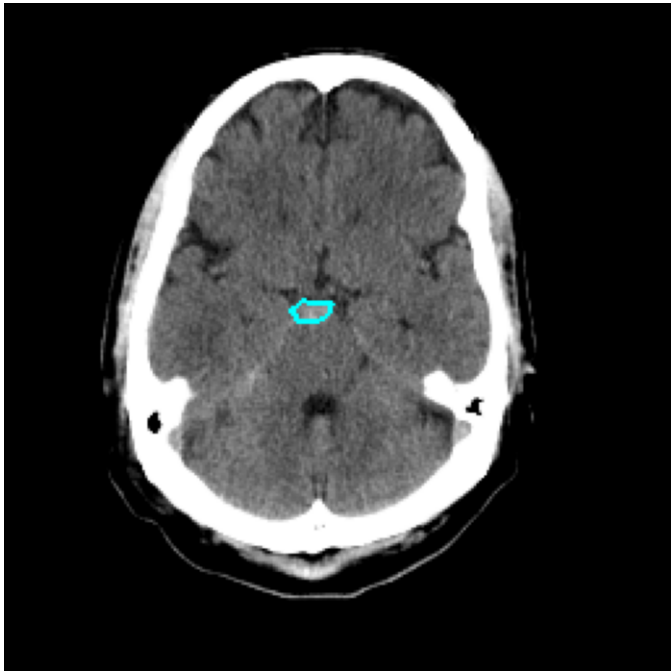

Axial Eval Composite

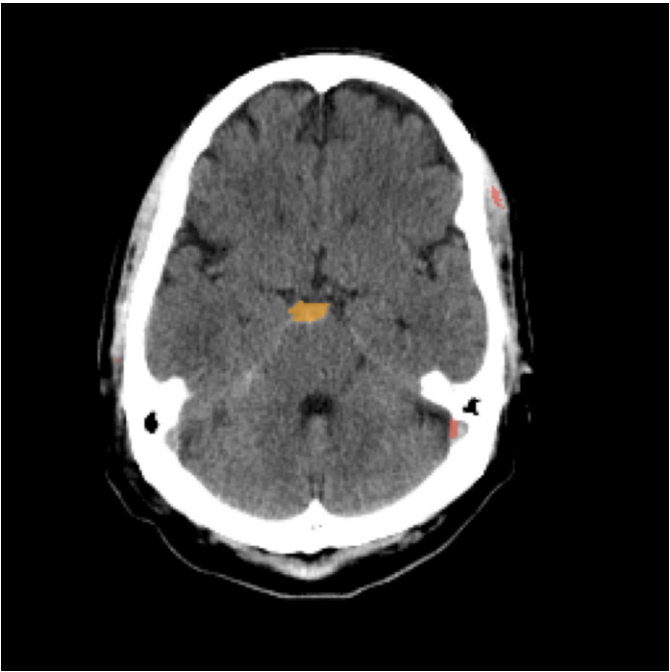

Patient: BHSD_0192
Dice: 0.0000 | IoU: 0.0000
Prec: 0.0000 | Rec: 0.0000 | Spec: 0.9996
TP: 0 | FP: 1754 | FN: 290 | TN: 4192260
GT Vol: 290 | Pred Vol: 1754
Over-seg: +604.8% | Under-seg: -100.0%

Diagnosis:
Model struggled to segment small lesion structure.

- True Positive (TP)
- False Positive (FP)
- False Negative (FN)
- Ground Truth

Coronal Image



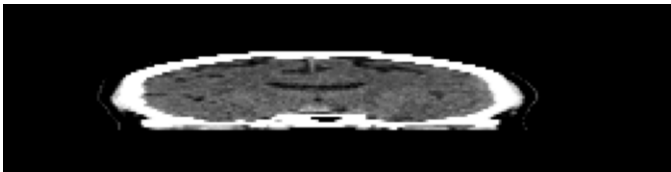

Coronal Ground Truth



Coronal Eval Composite



Sagittal Image



Sagittal Ground Truth



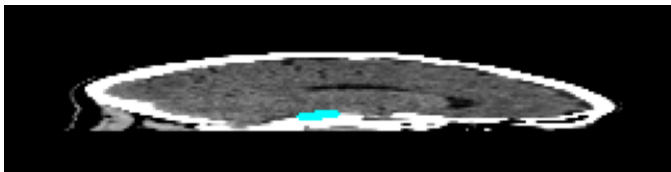

Sagittal Eval Composite

