Axial Image



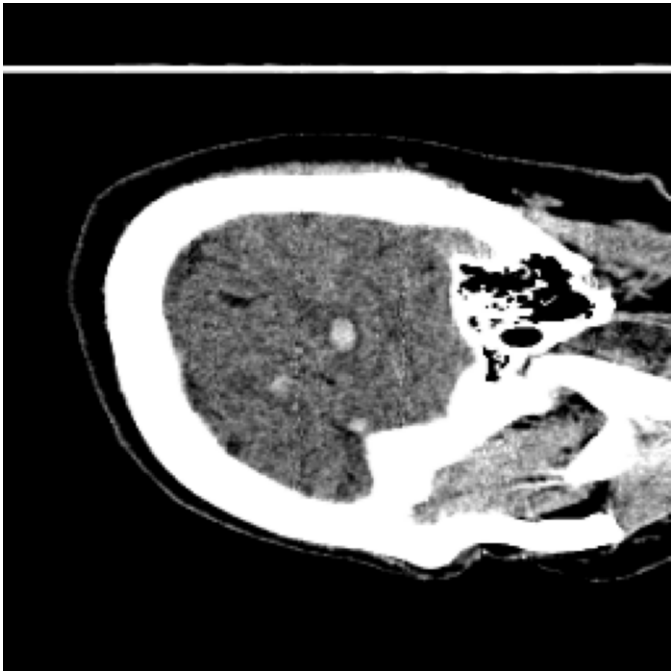

Axial Ground Truth



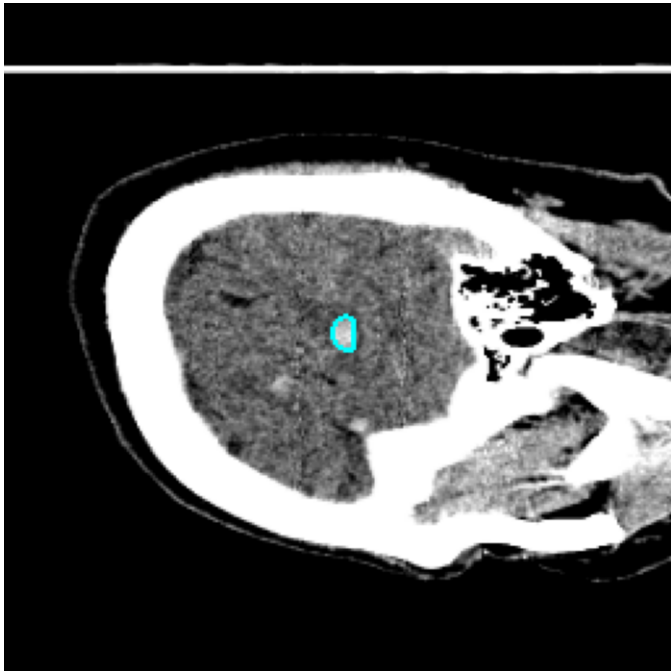

Axial Eval Composite

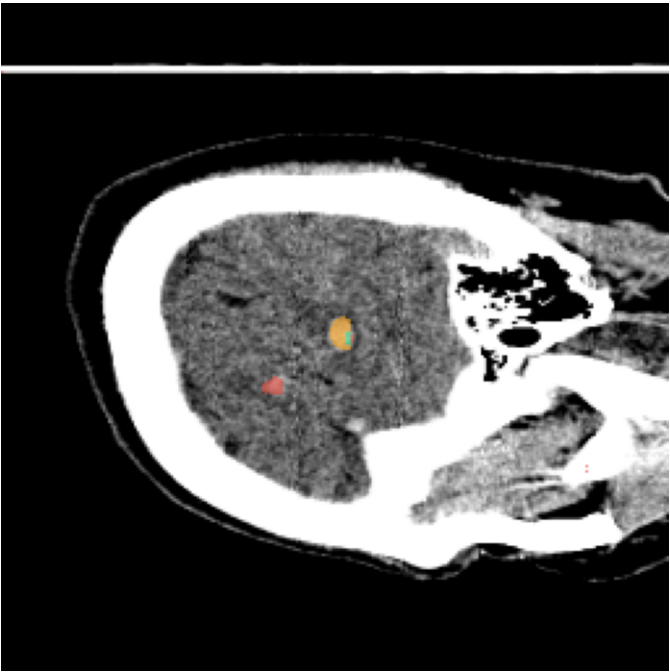

Patient: CQ500_0004
Dice: 0.1013 | $\bar{IoU}$: 0.0534
Prec: 0.0699 | Rec: 0.1845 | Spec: 0.9999
TP: 38 | FP: 506 | FN: 168 | TN: 4193592
GT Vol: 206 | Pred Vol: 544
Over-seg: +245.6% | Under-seg: -81.6%

Diagnosis:
Model struggled to segment small lesion structure.

- True Positive (TP)
- False Positive (FP)
- False Negative (FN)
- Ground Truth

Coronal Image



Coronal Ground Truth



Coronal Eval Composite



Sagittal Image



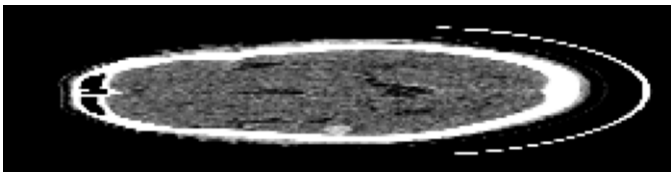

Sagittal Ground Truth



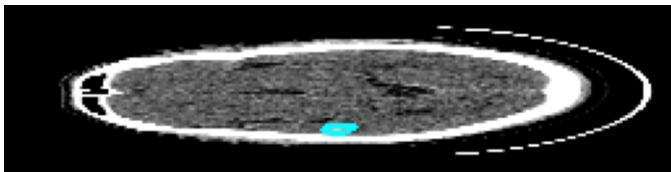

Sagittal Eval Composite

