Axial Image



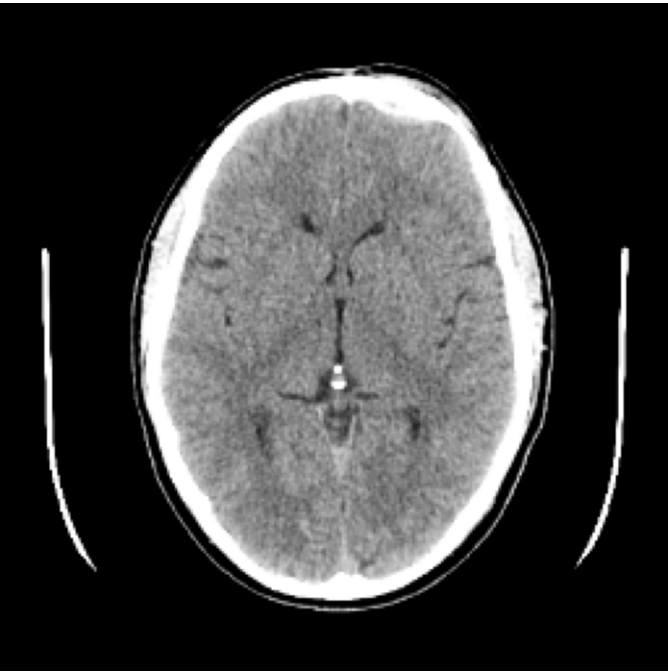

Axial Ground Truth



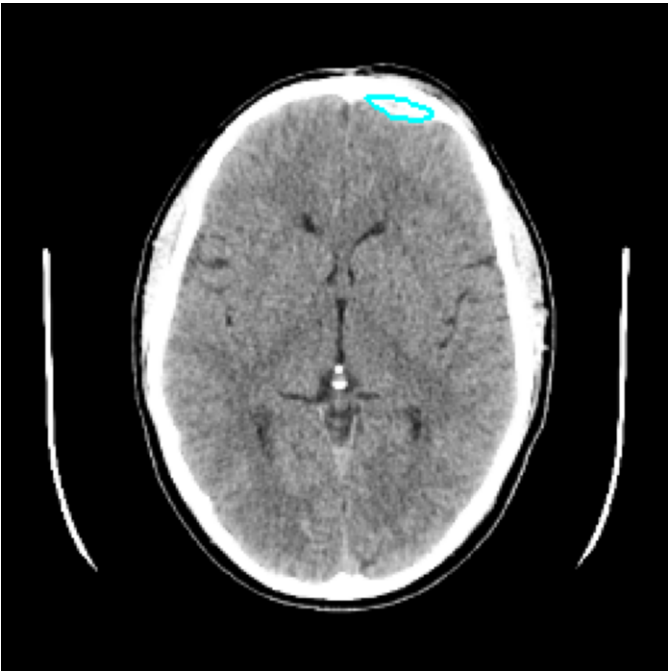

Axial Eval Composite



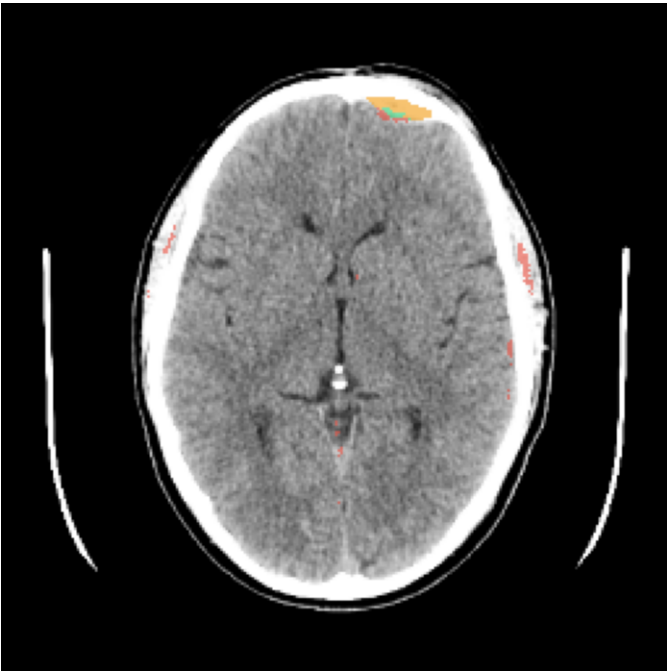

Patient: CQ500_0007
Dice: 0.0433 | IoU: 0.0221
Prec: 0.0309 | Rec: 0.0721 | Spec: 0.9996
TP: 49 | FP: 1535 | FN: 631 | TN: 4192089
GT Vol: 680 | Pred Vol: 1584
Over-seg: +225.7% | Under-seg: -92.8%

Diagnosis:
Model struggled to segment small lesion structure.

- True Positive (TP)
- False Positive (FP)
- False Negative (FN)
- Ground Truth

Coronal Image



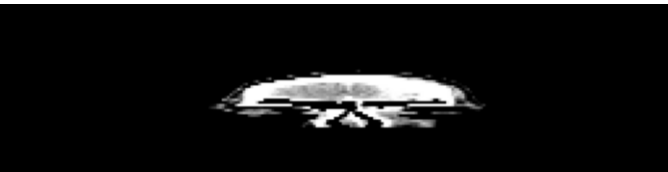

Coronal Ground Truth



Coronal Eval Composite



Sagittal Image



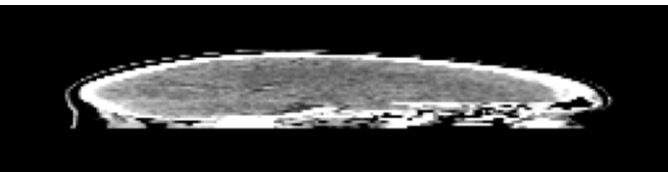

Sagittal Ground Truth



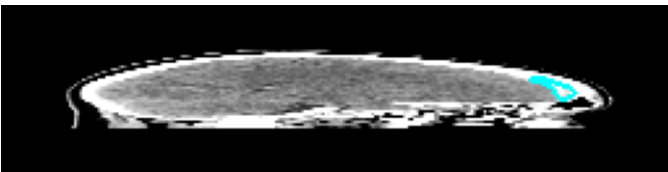

Sagittal Eval Composite

