Axial Image



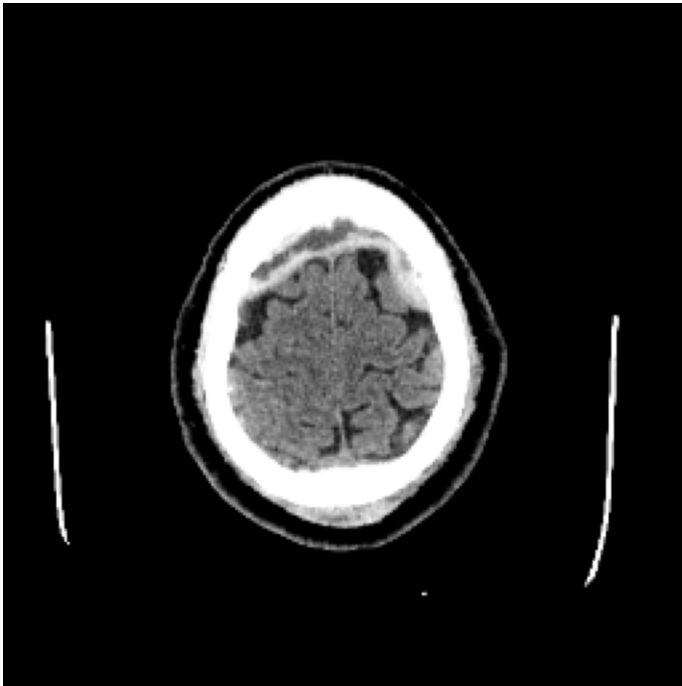

Axial Ground Truth



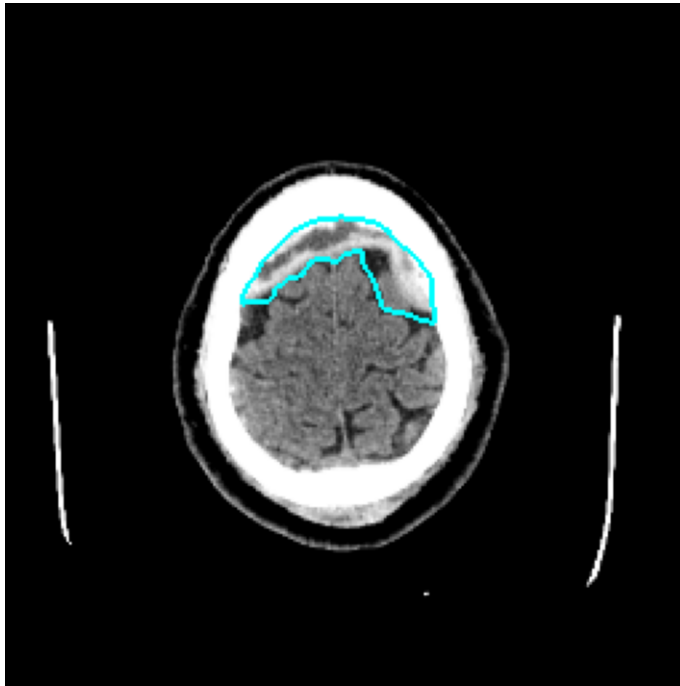

Axial Eval Composite

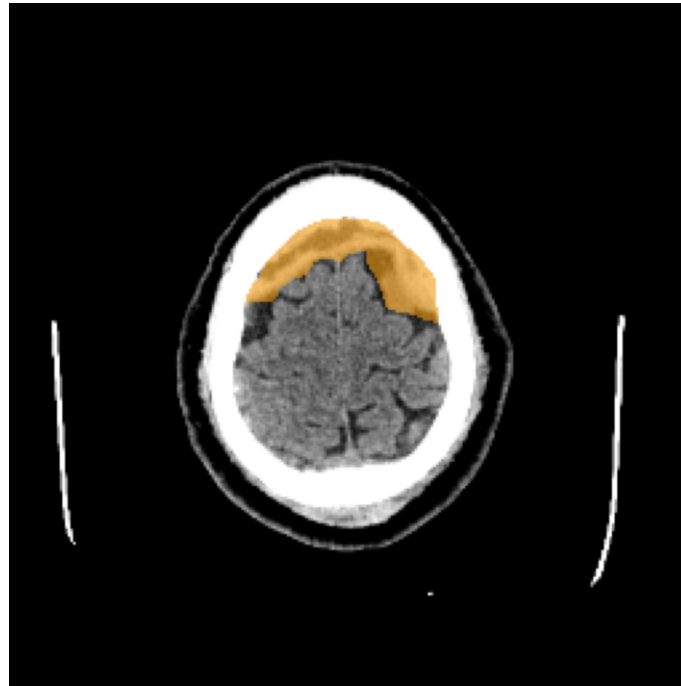

Patient: CQ500_0008
Dice: 0.0000 | IoU: 0.0000
Prec: 0.0000 | Rec: 0.0000 | Spec: 0.9995
TP: 0 | FP: 1937 | FN: 4942 | TN: 4187425
GT Vol: 4942 | Pred Vol: 1937
Over-seg: +39.2% | Under-seg: -100.0%

Diagnosis:
Severe under-segmentation; missed significant hemorrhage portions.

True Positive (TP)
False Positive (FP)
False Negative (FN)
Ground Truth

Coronal Image



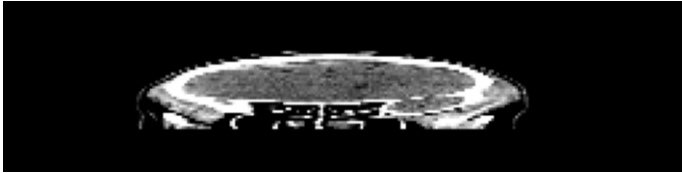

Coronal Ground Truth



Coronal Eval Composite



Sagittal Image



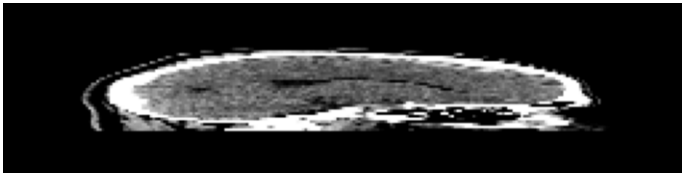

Sagittal Ground Truth



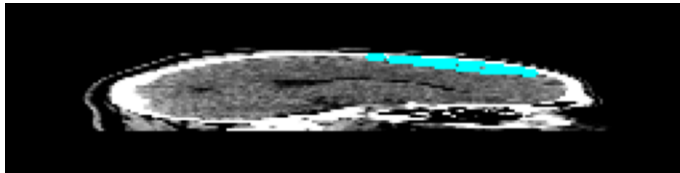

Sagittal Eval Composite

