Axial Image



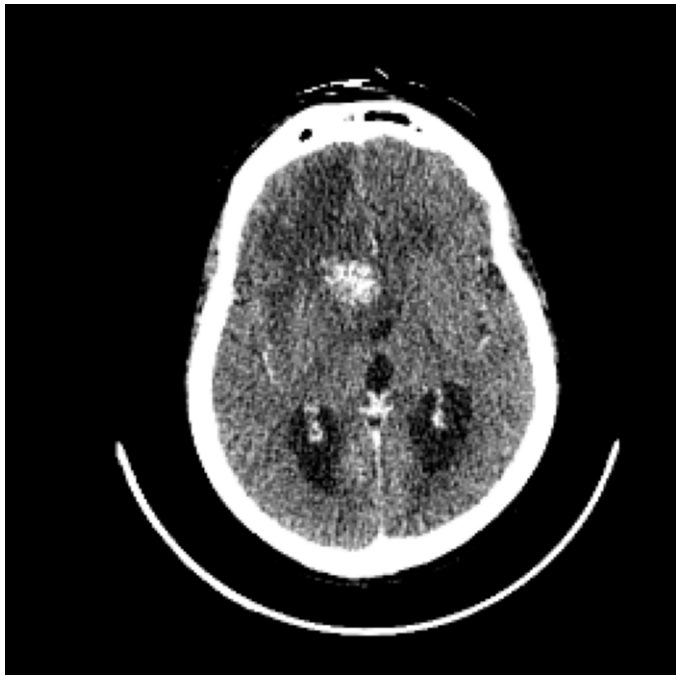

Axial Ground Truth



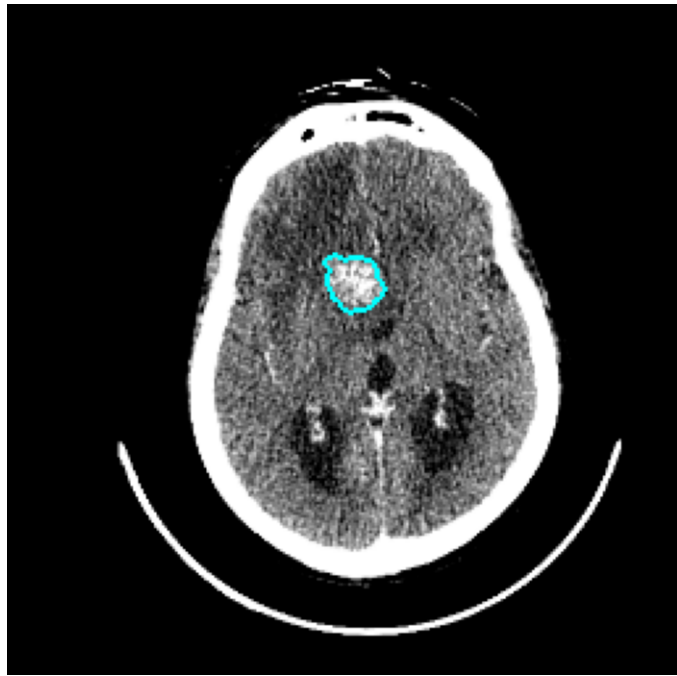

Axial Eval Composite

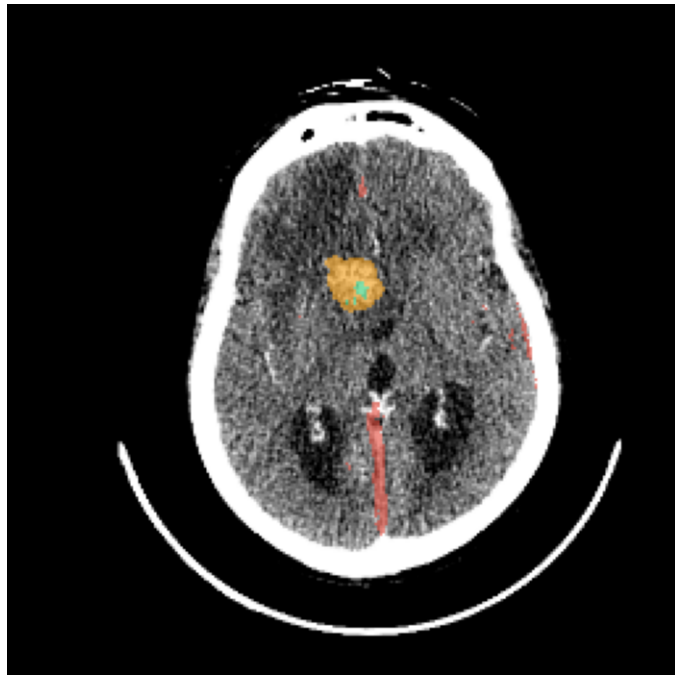

Patient: CQ500_0014
Dice: 0.0186 | $\bar{IoU}$: 0.0094
Prec: 0.0112 | Rec: 0.0546 | Spec: 0.9983
TP: 79 | FP: 6986 | FN: 1369 | TN: 4185870
GT Vol: 1448 | Pred Vol: 7065
Over-seg: +482.5% | Under-seg: -94.5%

Diagnosis:
Severe over-segmentation; spurious false-positive clusters present.

True Positive (TP)
False Positive (FP)
False Negative (FN)
Ground Truth

Coronal Image



Coronal Ground Truth



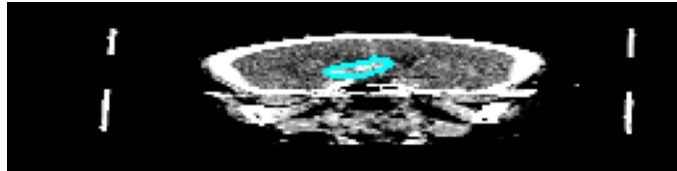

Coronal Eval Composite



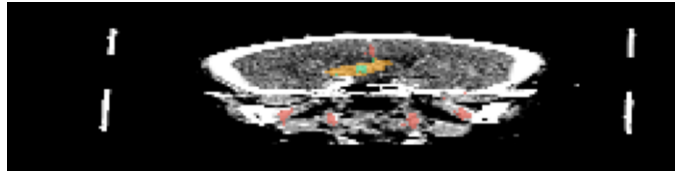

Sagittal Image



Sagittal Ground Truth



Sagittal Eval Composite

