Axial Image



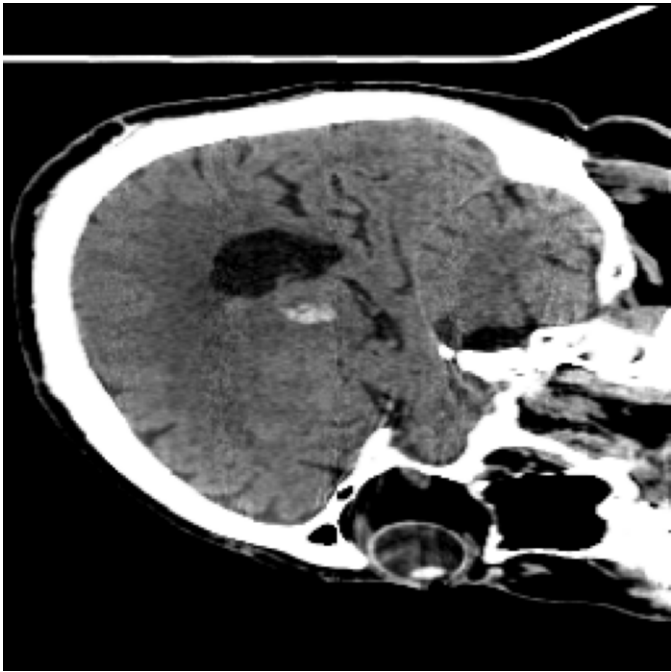

Axial Ground Truth



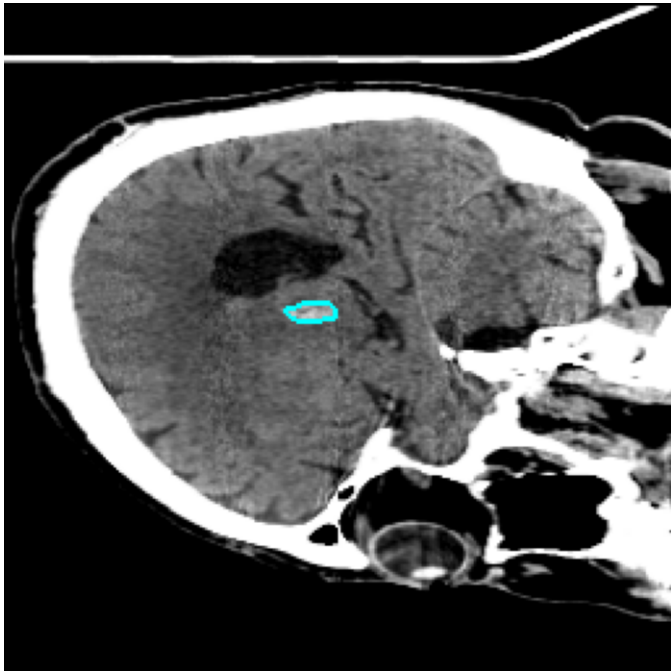

Axial Eval Composite

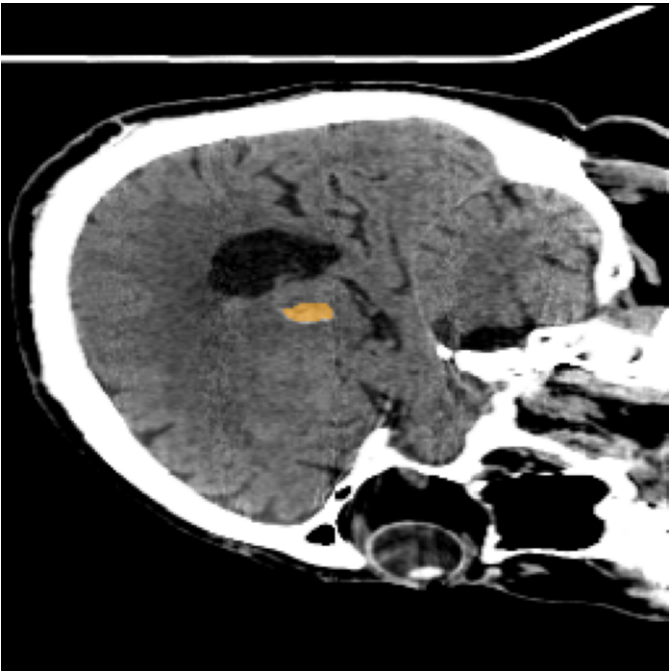

Patient: CQ500_0017
Dice: 0.0000 | $\bar{\text{IoU}}$: 0.0000
Prec: 0.0000 | Rec: 0.0000 | Spec: 0.9998
TP: 0 | FP: 669 | FN: 203 | TN: 4193432
GT Vol: 203 | Pred Vol: 669
Over-seg: +329.6% | Under-seg: -100.0%

Diagnosis:
Model struggled to segment small lesion structure.

- True Positive (TP)
- False Positive (FP)
- False Negative (FN)
- Ground Truth

Coronal Image



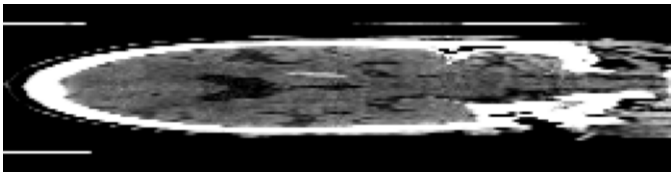

Coronal Ground Truth



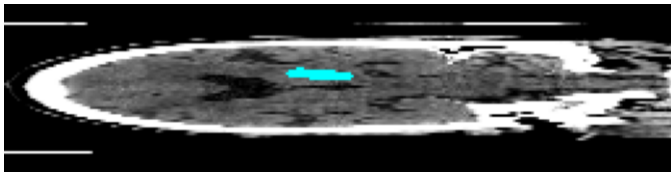

Coronal Eval Composite



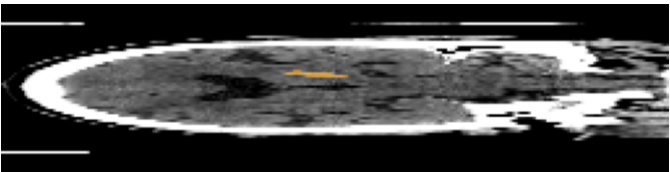

Sagittal Image



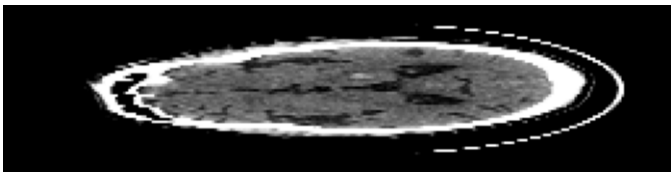

Sagittal Ground Truth



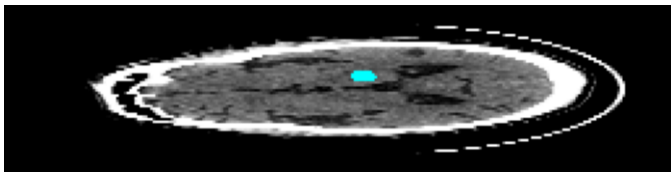

Sagittal Eval Composite

