Axial Image



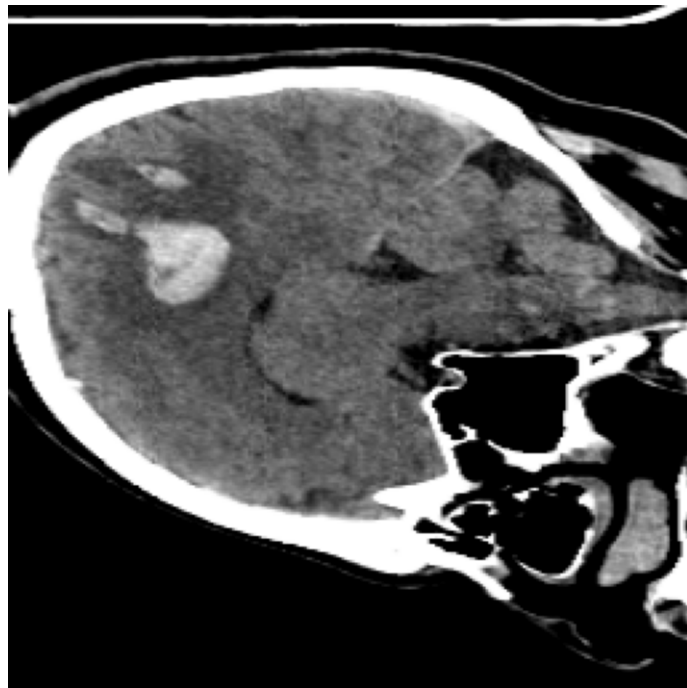

Axial Ground Truth



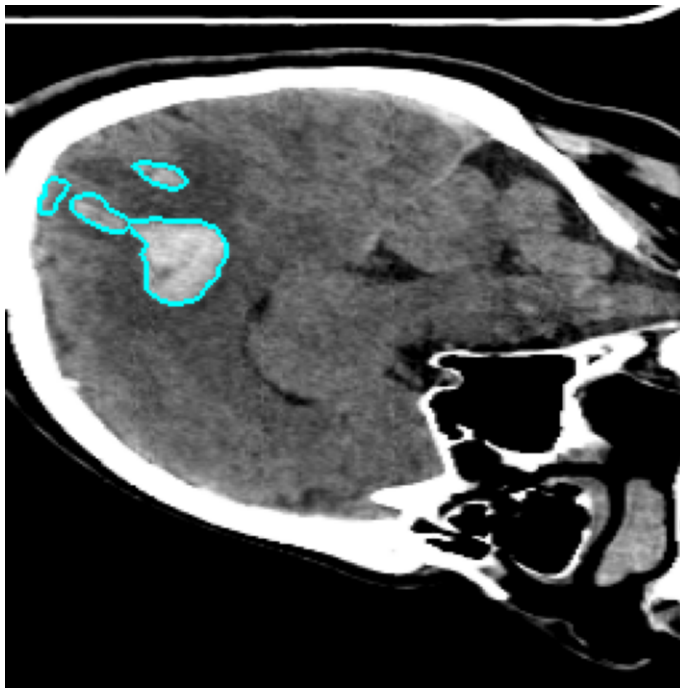

Axial Eval Composite

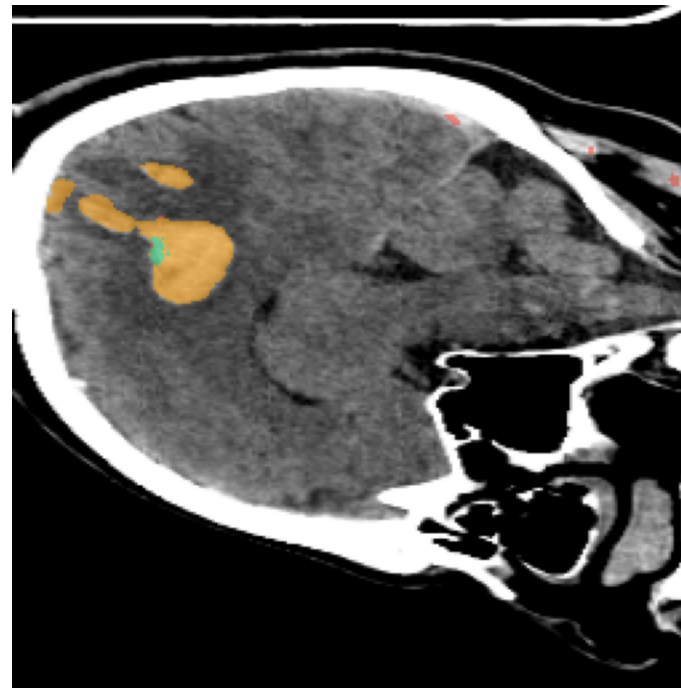

Patient: CQ500_0019
 Dice: 0.3141 | IoU: 0.1863
 Prec: 0.7312 | Rec: 0.2000 | Spec: 0.9998
 TP: 1855 | FP: 682 | FN: 7418 | TN: 4184349
 GT Vol: 9273 | Pred Vol: 2537
 Over-seg: +7.4% | Under-seg: -80.0%

Diagnosis:
 Severe under-segmentation; missed significant hemorrhage portions.

True Positive (TP)
 False Positive (FP)
 False Negative (FN)
 Ground Truth

Coronal Image



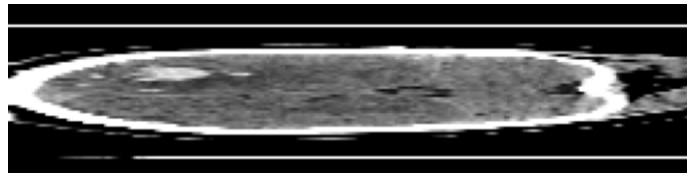

Coronal Ground Truth



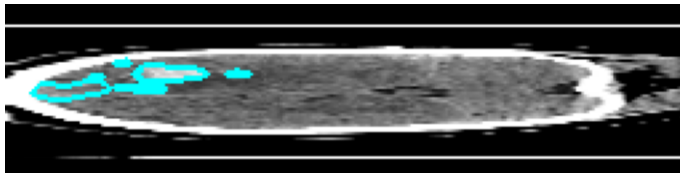

Coronal Eval Composite



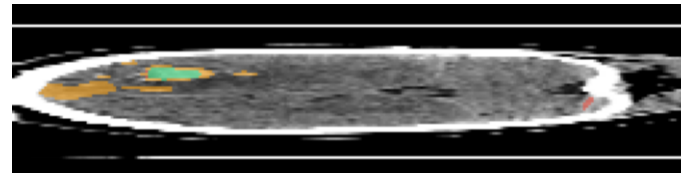

Sagittal Image



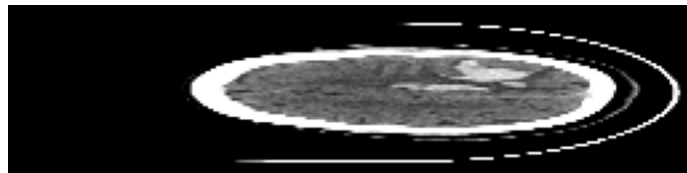

Sagittal Ground Truth



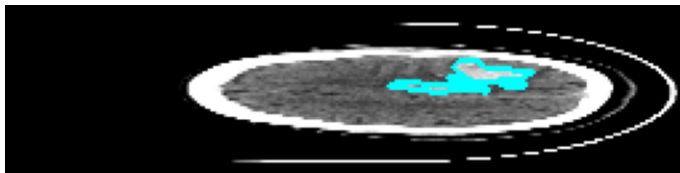

Sagittal Eval Composite

