Axial Image



Axial Ground Truth



Axial Eval Composite

Patient: CQ500_0020
Dice: 0.0000 | IoU: 0.0000
Prec: 0.0000 | Rec: 0.0000 | Spec: 0.9999
TP: 0 | FP: 292 | FN: 2072 | TN: 4191940
GT Vol: 2072 | Pred Vol: 292
Over-seg: +14.1% | Under-seg: -100.0%

Diagnosis:
Severe under-segmentation; missed significant
hemorrhage portions.

True Positive (TP)
False Positive (FP)
False Negative (FN)
Ground Truth

Coronal Image



Coronal Ground Truth



Coronal Eval Composite



Sagittal Image



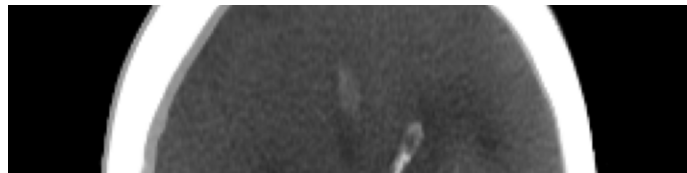

Sagittal Ground Truth



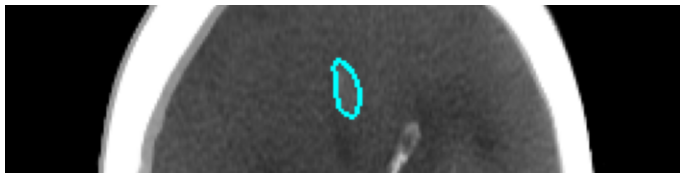

Sagittal Eval Composite

