Axial Image



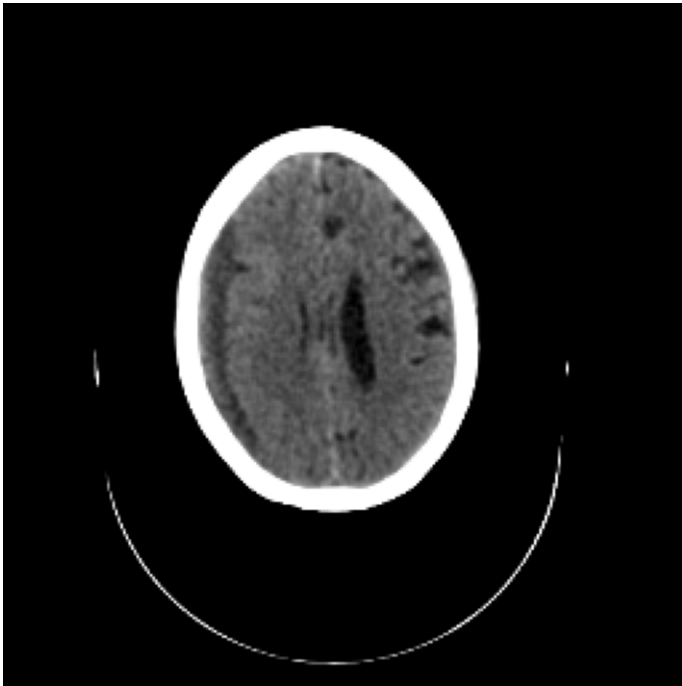

Axial Ground Truth



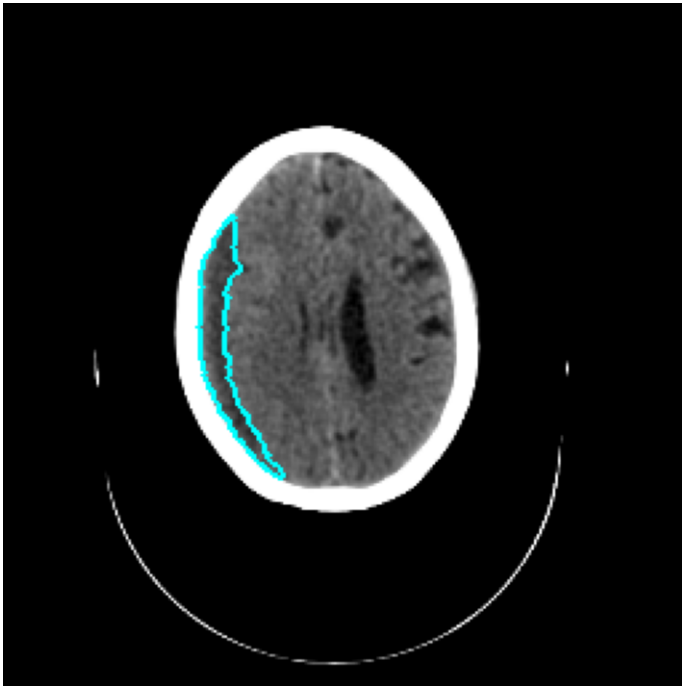

Axial Eval Composite

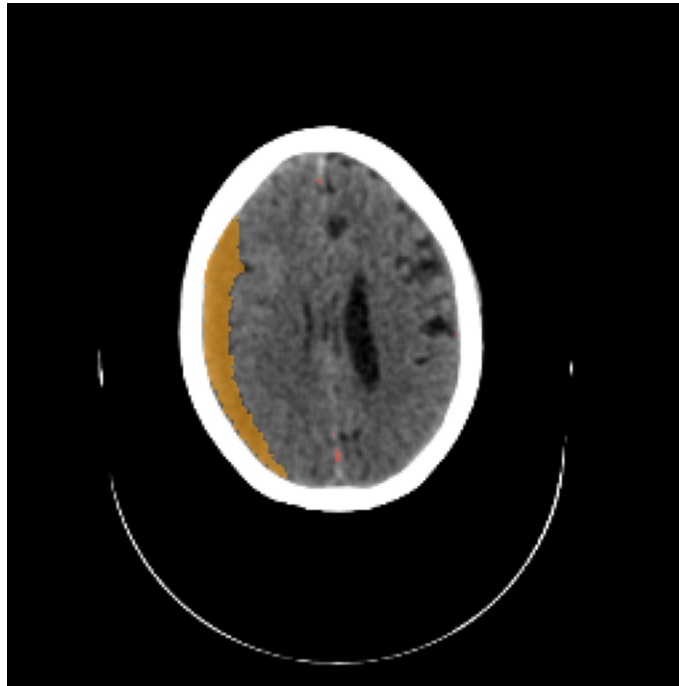

Patient: CQ500_0021
Dice: 0.0304 | IoU: 0.0154
Prec: 0.1498 | Rec: 0.0169 | Spec: 0.9997
TP: 187 | FP: 1061 | FN: 10879 | TN: 4182177
GT Vol: 11066 | Pred Vol: 1248
Over-seg: +9.6% | Under-seg: -98.3%

Diagnosis:
Severe under-segmentation; missed significant
hemorrhage portions.

True Positive (TP)
False Positive (FP)
False Negative (FN)
Ground Truth

Coronal Image



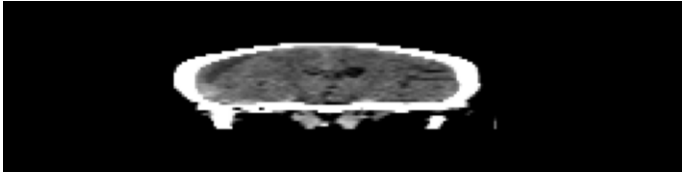

Coronal Ground Truth



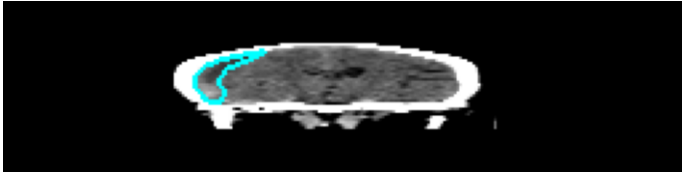

Coronal Eval Composite



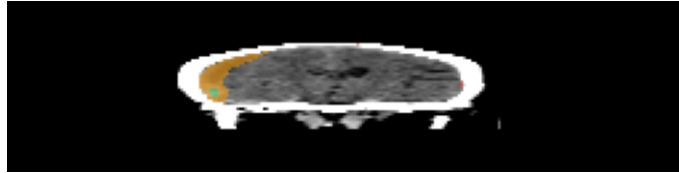

Sagittal Image



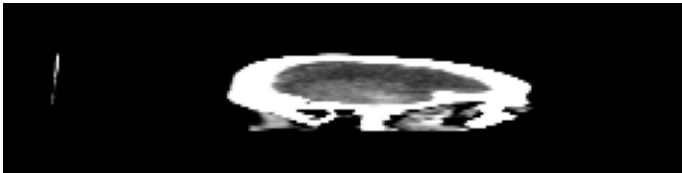

Sagittal Ground Truth



Sagittal Eval Composite

