Axial Image



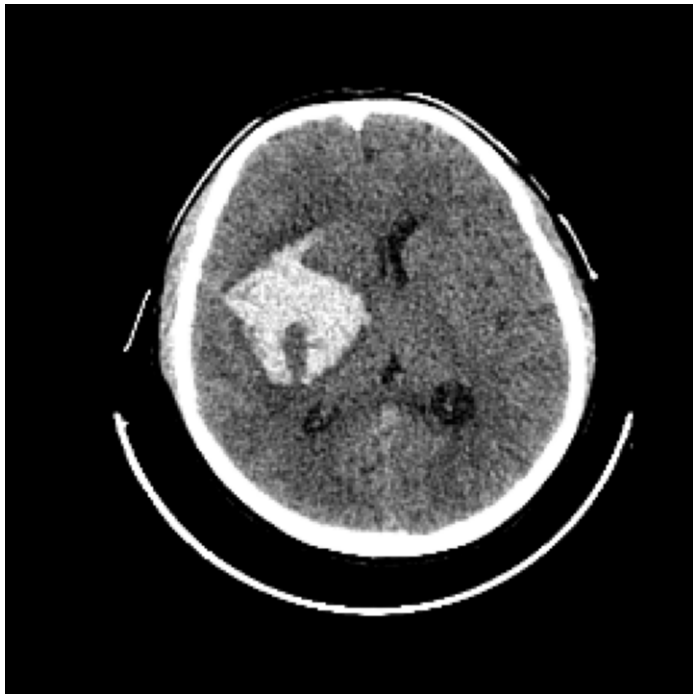

Axial Ground Truth



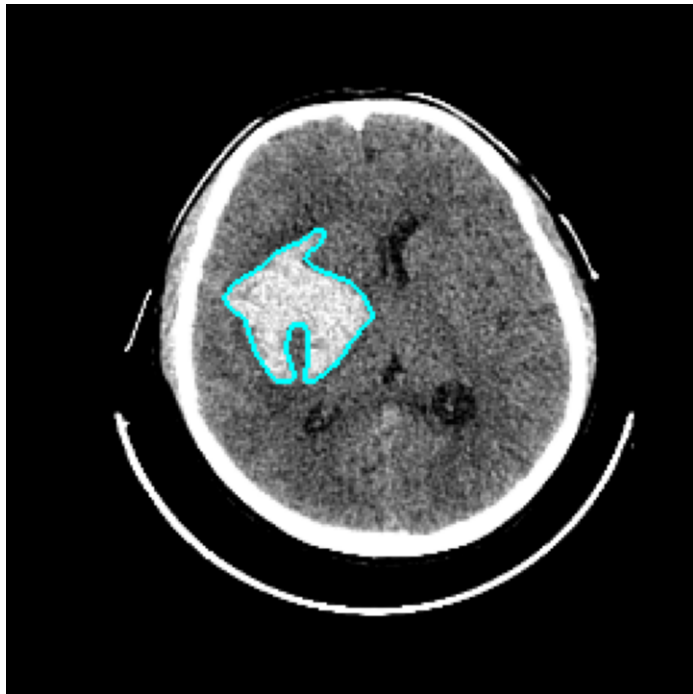

Axial Eval Composite



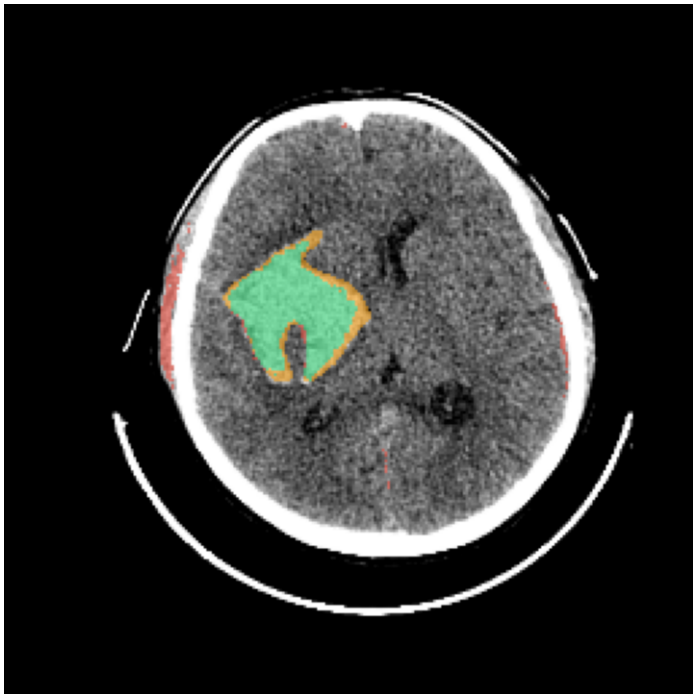

Patient: CQ500_0023
Dice: 0.6946 | IoU: 0.5321
Prec: 0.6584 | Rec: 0.7350 | Spec: 0.9990
TP: 8230 | FP: 4270 | FN: 2968 | TN: 4178836
GT Vol: 11198 | Pred Vol: 12500
Over-seg: +38.1% | Under-seg: -26.5%

Diagnosis:
Moderate agreement with mixed boundary discrepancies.

True Positive (TP)
False Positive (FP)
False Negative (FN)
Ground Truth

Coronal Image



Coronal Ground Truth



Coronal Eval Composite



Sagittal Image



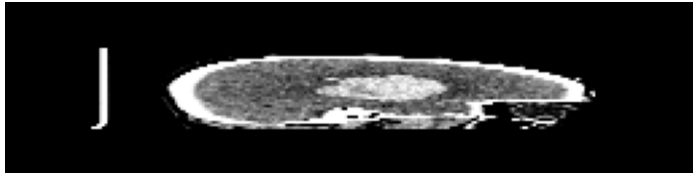

Sagittal Ground Truth



Sagittal Eval Composite

