Axial Image



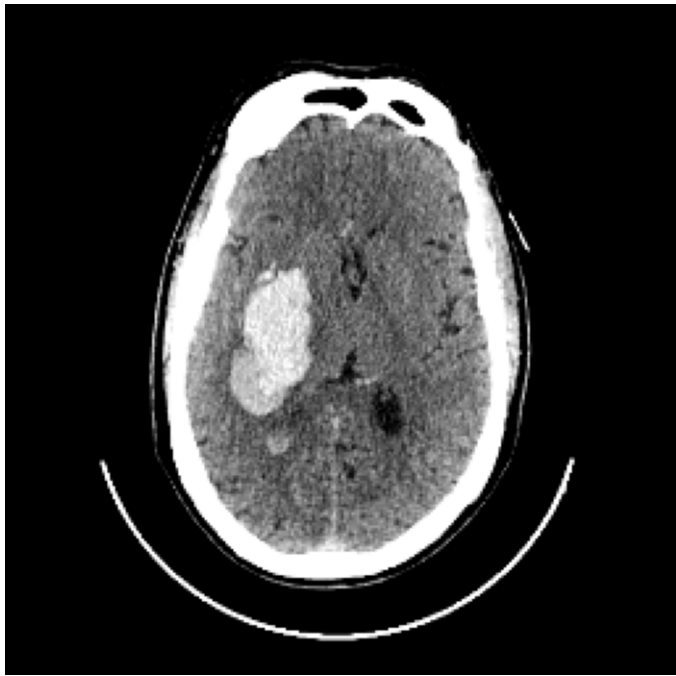

Axial Ground Truth



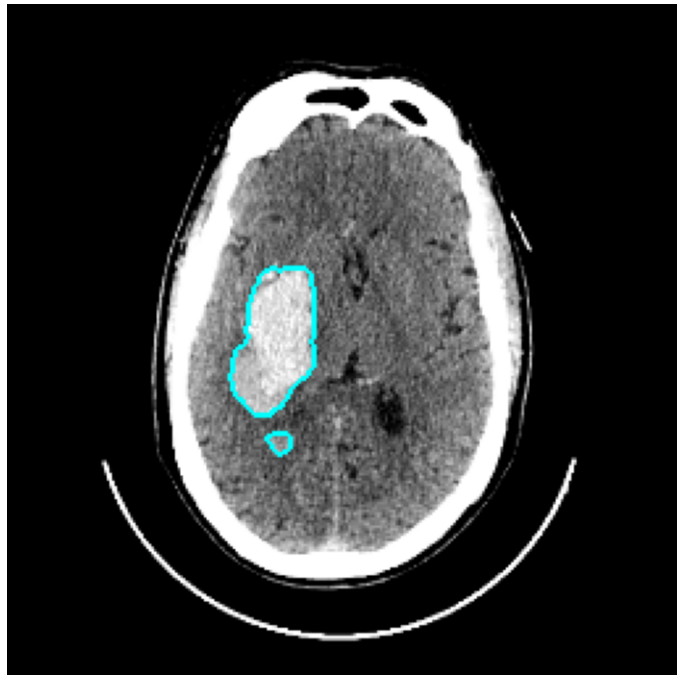

Axial Eval Composite

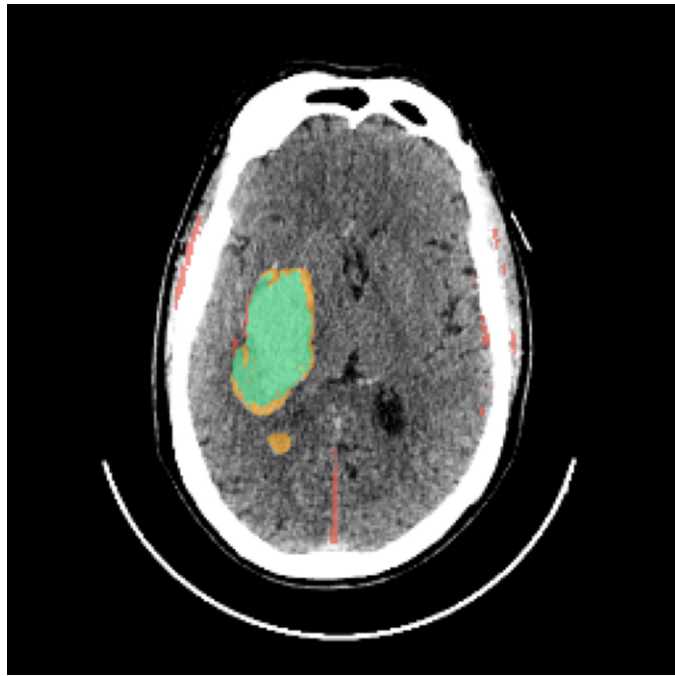

Patient: CQ500_0025
Dice: 0.5531 | $\bar{IoU}$: 0.3823
Prec: 0.4320 | Rec: 0.7686 | Spec: 0.9982
TP: 5871 | FP: 7718 | FN: 1768 | TN: 4178947
GT Vol: 7639 | Pred Vol: 13589
Over-seg: +101.0% | Under-seg: -23.1%

Diagnosis:
Severe over-segmentation; spurious false-positive clusters present.

True Positive (TP)
False Positive (FP)
False Negative (FN)
Ground Truth

Coronal Image



Coronal Ground Truth



Coronal Eval Composite



Sagittal Image



Sagittal Ground Truth



Sagittal Eval Composite

