Axial Image



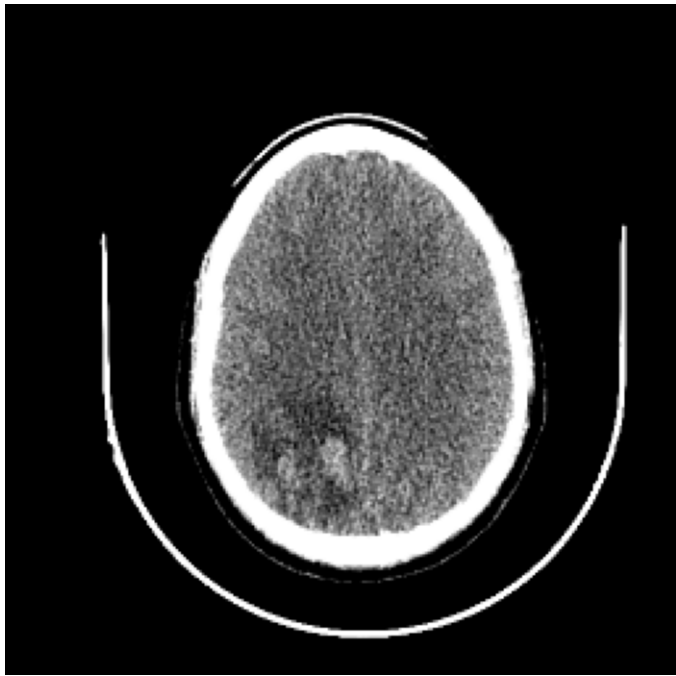

Axial Ground Truth



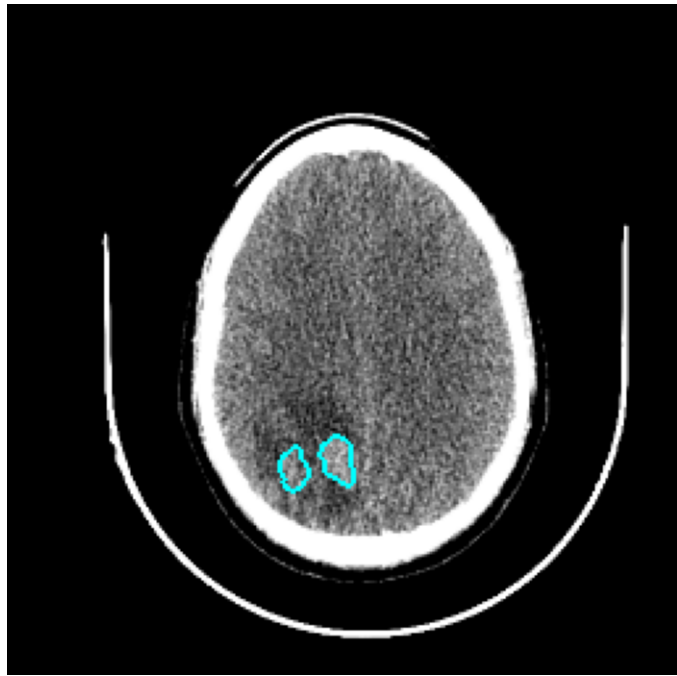

Axial Eval Composite



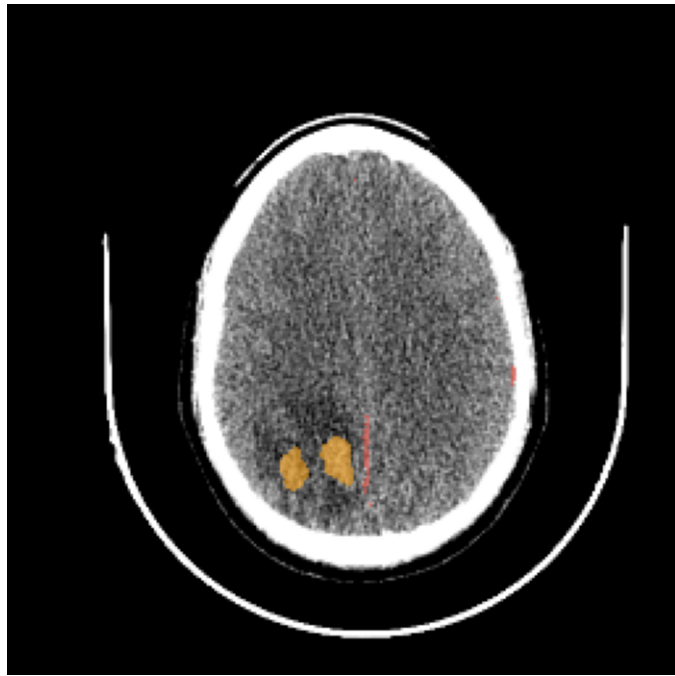

Patient: CQ500_0027
Dice: 0.0091 | $\bar{IoU}$: 0.0046
Prec: 0.0082 | Rec: 0.0101 | Spec: 0.9996
TP: 14 | FP: 1684 | FN: 1371 | TN: 4191235
GT Vol: 1385 | Pred Vol: 1698
Over-seg: +121.6% | Under-seg: -99.0%

Diagnosis:
Severe over-segmentation; spurious false-positive clusters present.

- True Positive (TP)
- False Positive (FP)
- False Negative (FN)
- Ground Truth

Coronal Image



Coronal Ground Truth



Coronal Eval Composite



Sagittal Image



Sagittal Ground Truth



Sagittal Eval Composite

