Axial Image



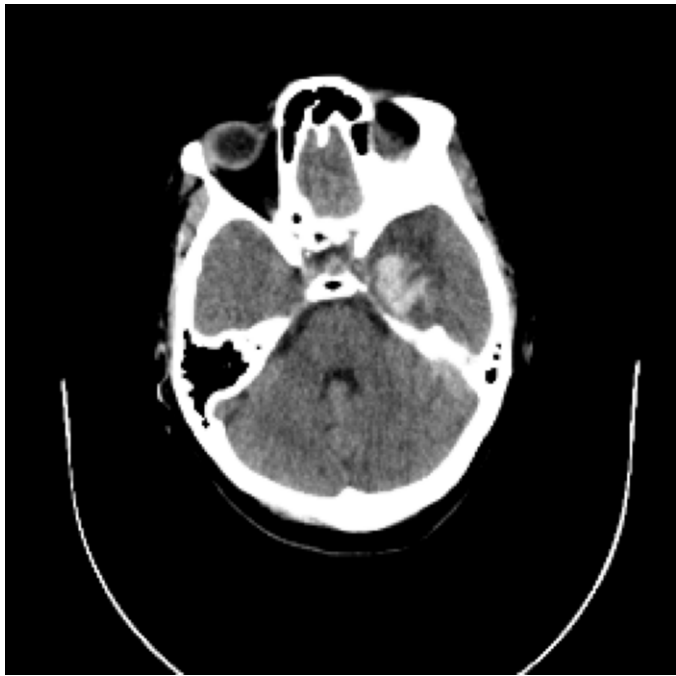

Axial Ground Truth



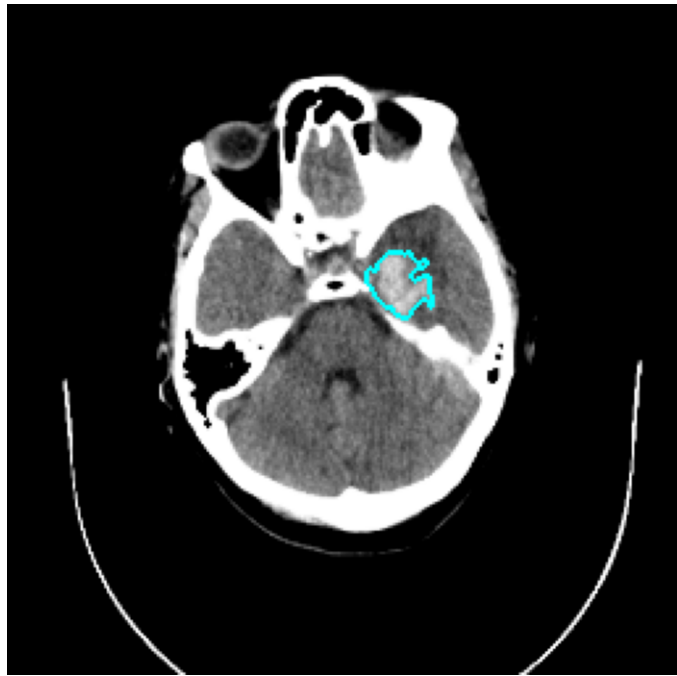

Axial Eval Composite

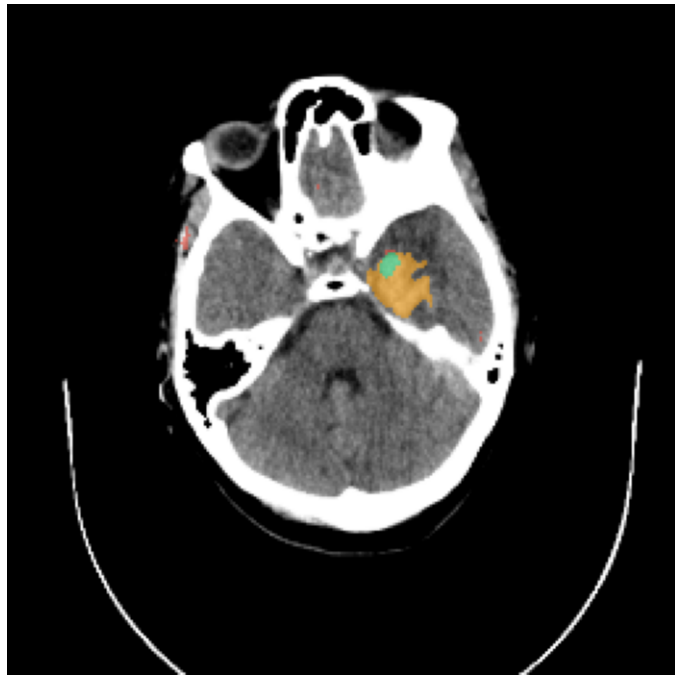

Patient: CQ500\_0029  
Dice: 0.0608 |  $\bar{IoU}$ : 0.0314  
Prec: 0.0436 | Rec: 0.1007 | Spec: 0.9992  
TP: 155 | FP: 3402 | FN: 1384 | TN: 4189363  
GT Vol: 1539 | Pred Vol: 3557  
Over-seg: +221.1% | Under-seg: -89.9%

Diagnosis:  
Severe over-segmentation; spurious false-positive clusters present.

True Positive (TP)  
False Positive (FP)  
False Negative (FN)  
Ground Truth

Coronal Image



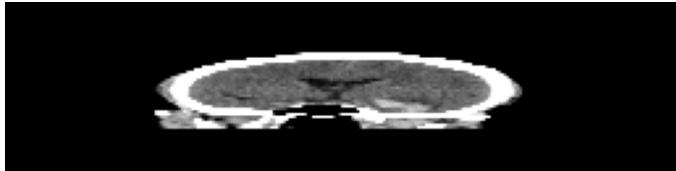

Coronal Ground Truth



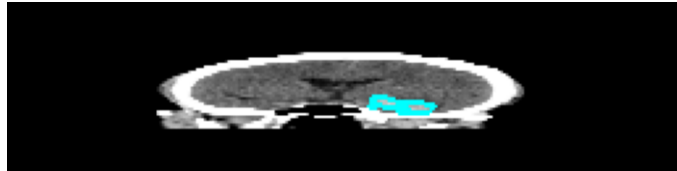

Coronal Eval Composite



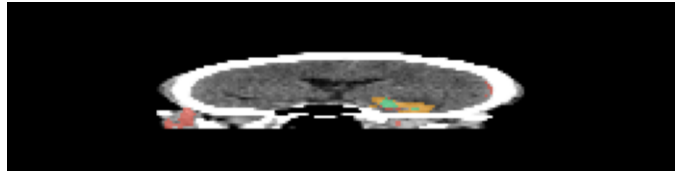

Sagittal Image



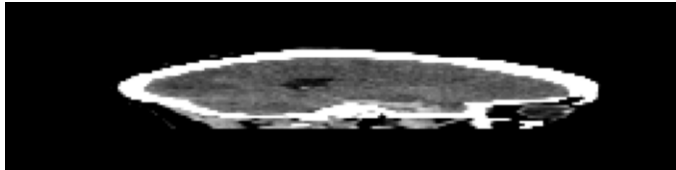

Sagittal Ground Truth



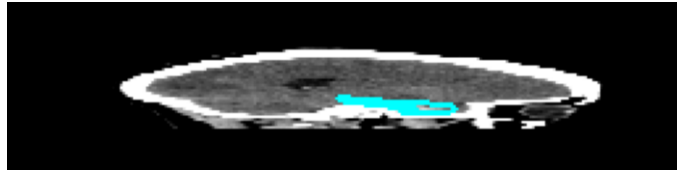

Sagittal Eval Composite

