

Axial Image



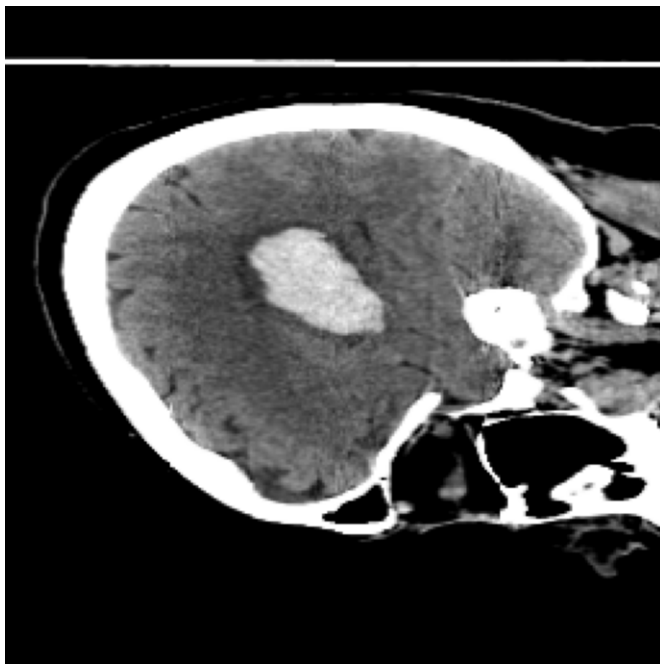

Axial Ground Truth



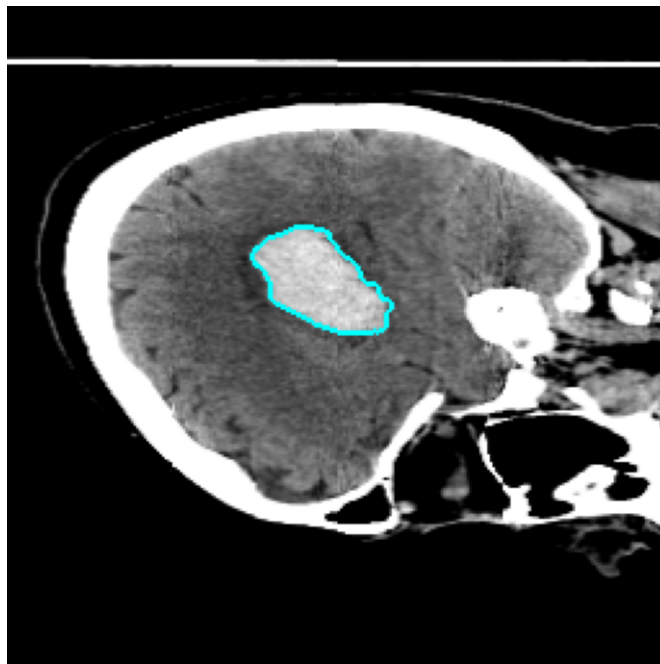

Axial Eval Composite

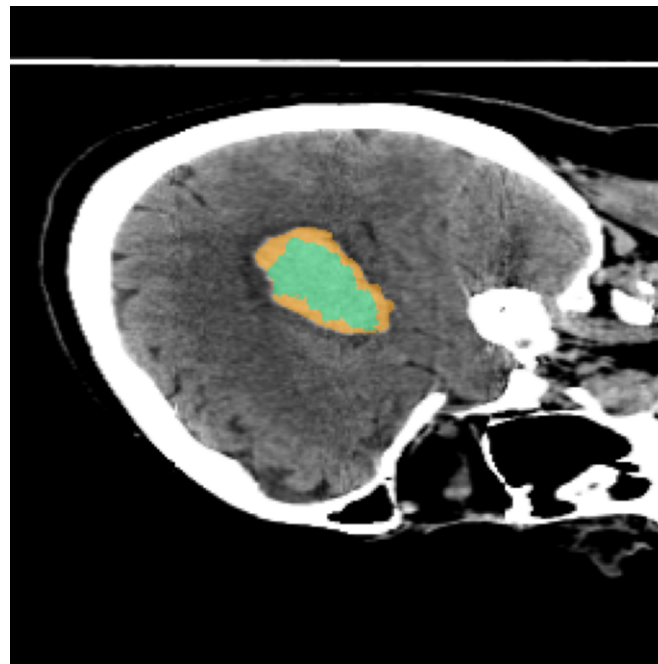

Patient: CQ500_0030
Dice: 0.7113 | $\bar{\text{IoU}}$: 0.5520
Prec: 0.7915 | Rec: 0.6459 | Spec: 0.9998
TP: 3765 | FP: 992 | FN: 2064 | TN: 4187483
GT Vol: 5829 | Pred Vol: 4757
Over-seg: +17.0% | Under-seg: -35.4%

Diagnosis:
Tendency toward under-segmentation; missing lesion boundaries.

True Positive (TP)
False Positive (FP)
False Negative (FN)
Ground Truth

Coronal Image



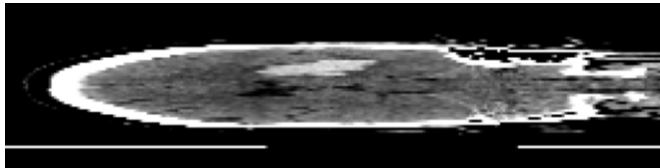

Coronal Ground Truth



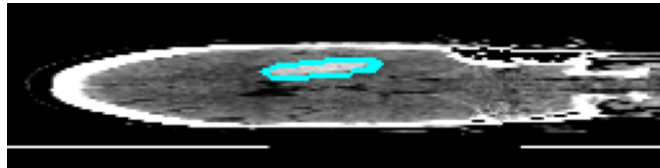

Coronal Eval Composite



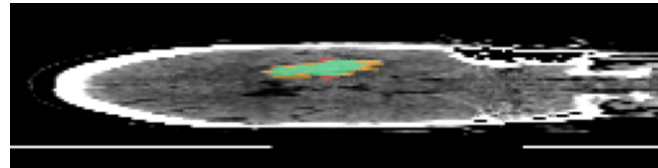

Sagittal Image



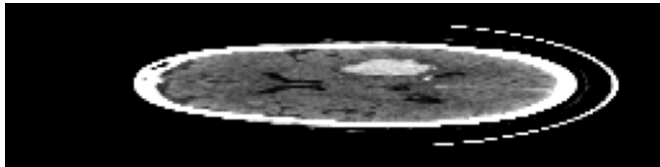

Sagittal Ground Truth



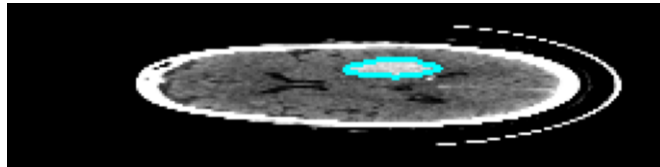

Sagittal Eval Composite

