Axial Image



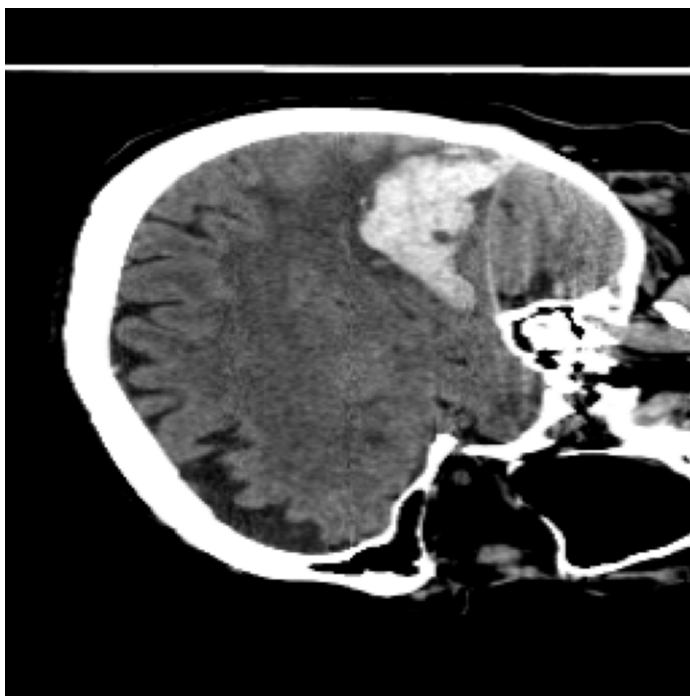

Axial Ground Truth



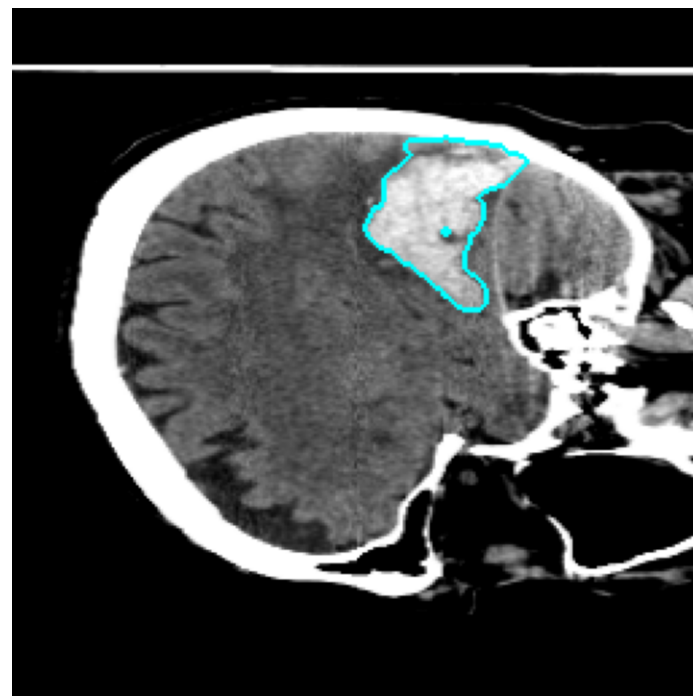

Axial Eval Composite

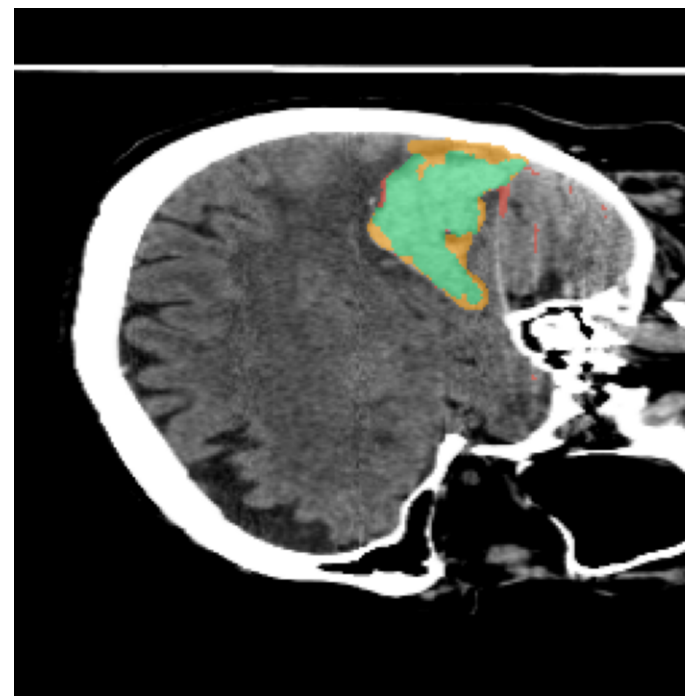

Patient: CQ500_0032
 Dice: 0.6396 | IoU: 0.4701
 Prec: 0.6178 | Rec: 0.6630 | Spec: 0.9988
 TP: 8423 | FP: 5211 | FN: 4282 | TN: 4176388
 GT Vol: 12705 | Pred Vol: 13634
 Over-seg: +41.0% | Under-seg: -33.7%

Diagnosis:
 Moderate agreement with mixed boundary discrepancies.

True Positive (TP)
 False Positive (FP)
 False Negative (FN)
 Ground Truth

Coronal Image



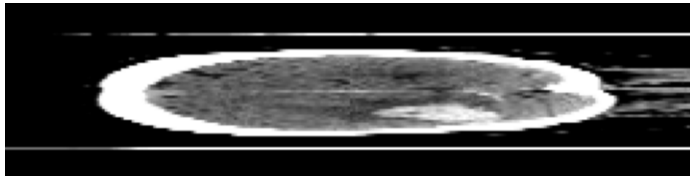

Coronal Ground Truth



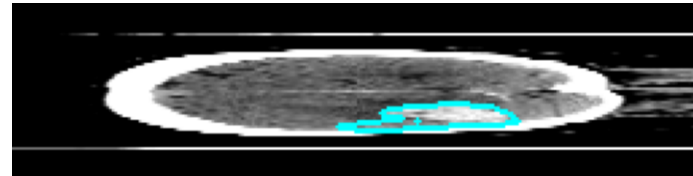

Coronal Eval Composite



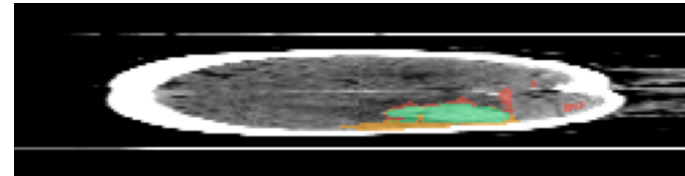

Sagittal Image



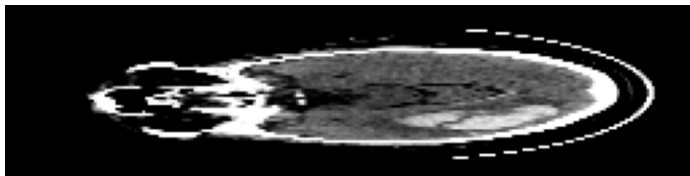

Sagittal Ground Truth



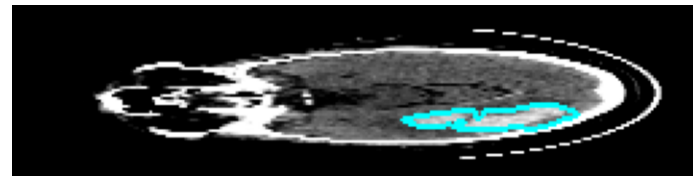

Sagittal Eval Composite

