Axial Image



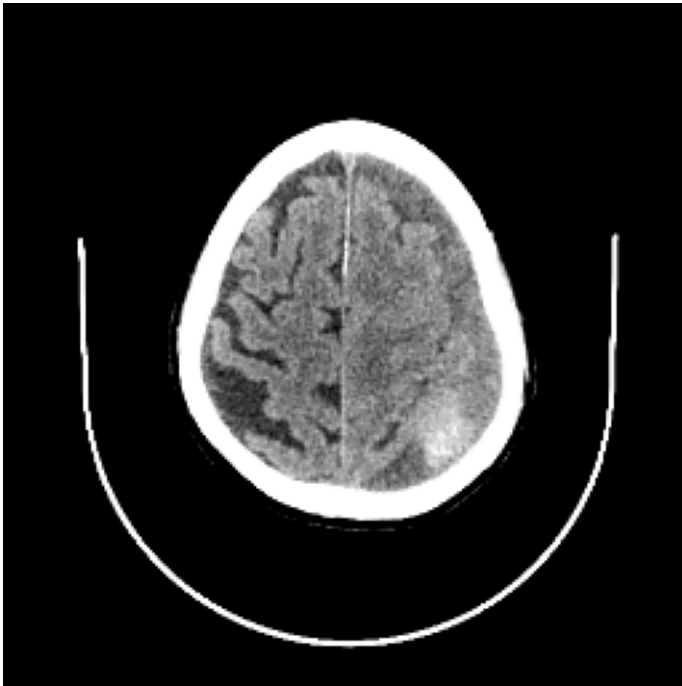

Axial Ground Truth



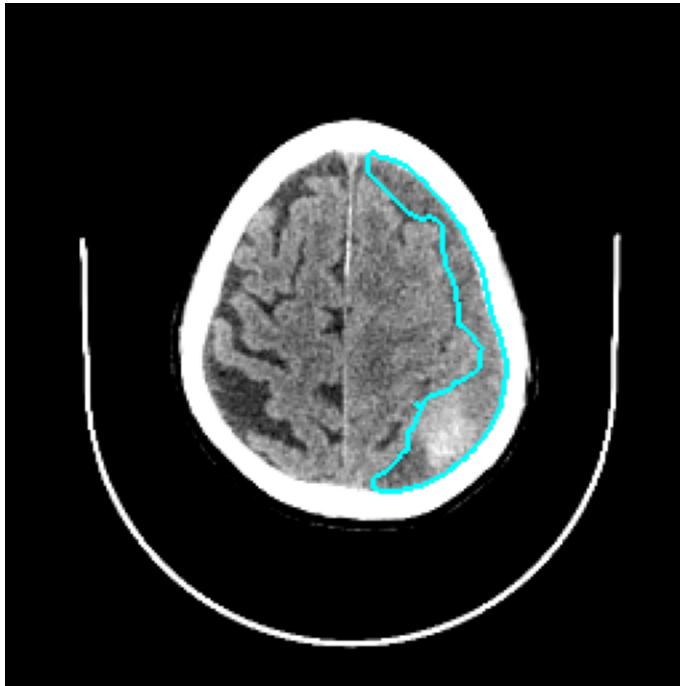

Axial Eval Composite

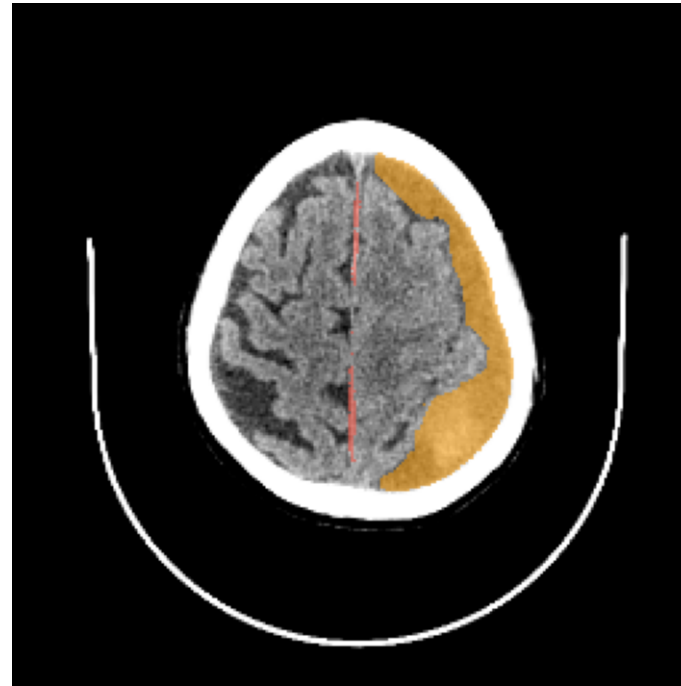

Patient: CQ500_0037
Dice: 0.0159 | IoU: 0.0080
Prec: 0.0717 | Rec: 0.0090 | Spec: 0.9993
TP: 217 | FP: 2808 | FN: 23998 | TN: 4167281
GT Vol: 24215 | Pred Vol: 3025
Over-seg: +11.6% | Under-seg: -99.1%

Diagnosis:
Severe under-segmentation; missed significant hemorrhage portions.

True Positive (TP)
False Positive (FP)
False Negative (FN)
Ground Truth

Coronal Image



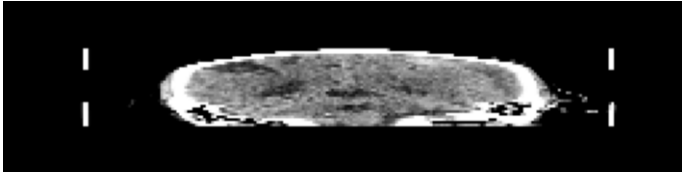

Coronal Ground Truth



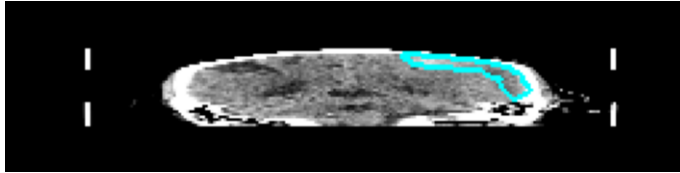

Coronal Eval Composite



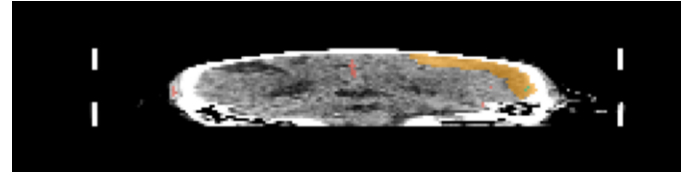

Sagittal Image



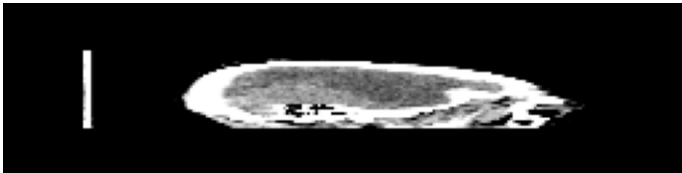

Sagittal Ground Truth



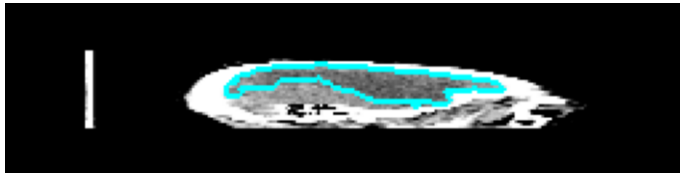

Sagittal Eval Composite

