Axial Image



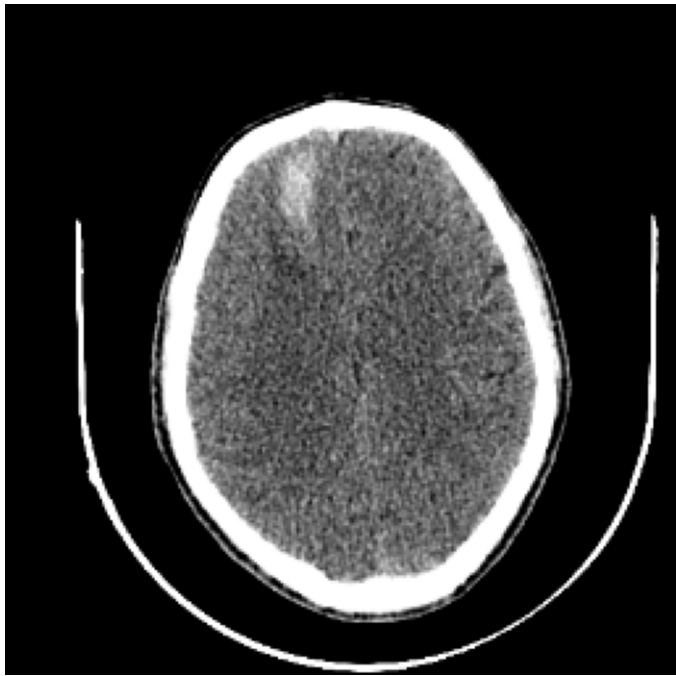

Axial Ground Truth



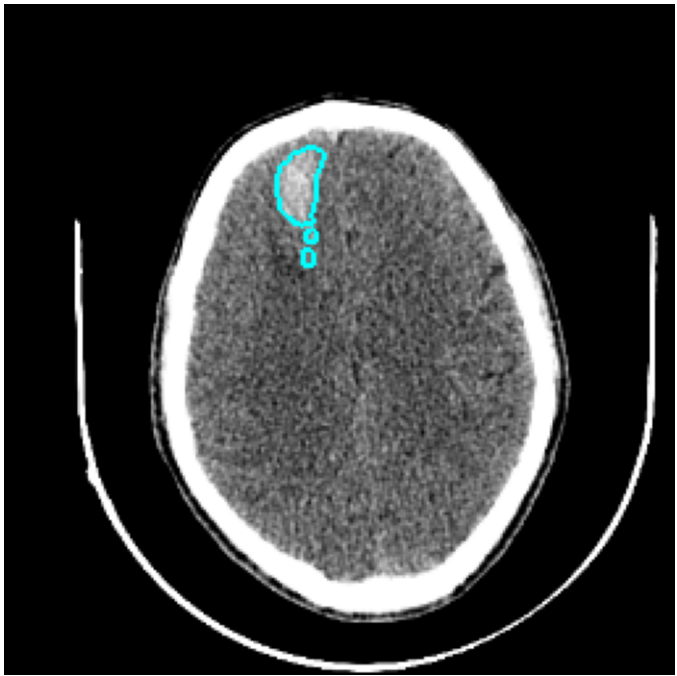

Axial Eval Composite

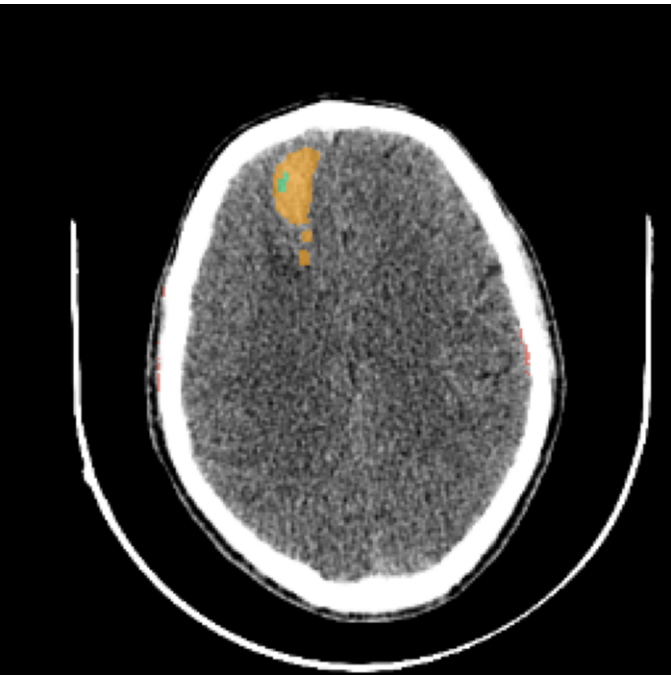

Patient: CQ500_0038
Dice: 0.0323 | $\bar{IoU}$: 0.0164
Prec: 0.0227 | Rec: 0.0554 | Spec: 0.9991
TP: 85 | FP: 3652 | FN: 1448 | TN: 4189119
GT Vol: 1533 | Pred Vol: 3737
Over-seg: +238.2% | Under-seg: -94.5%

Diagnosis:
Severe over-segmentation; spurious false-positive clusters present.

- True Positive (TP)
- False Positive (FP)
- False Negative (FN)
- Ground Truth

Coronal Image



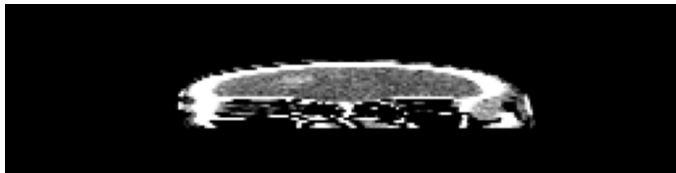

Coronal Ground Truth



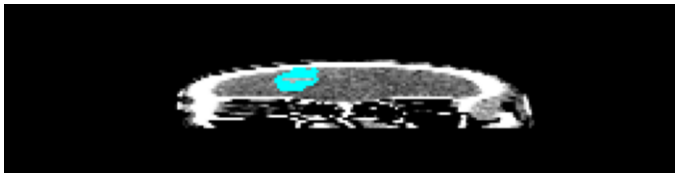

Coronal Eval Composite



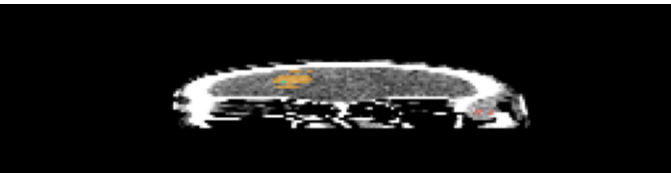

Sagittal Image



Sagittal Ground Truth



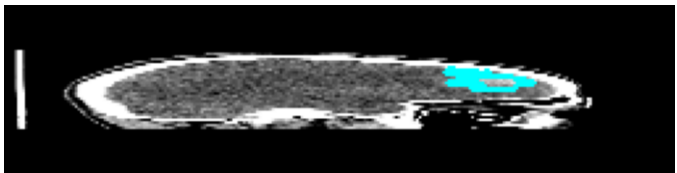

Sagittal Eval Composite

