Axial Image



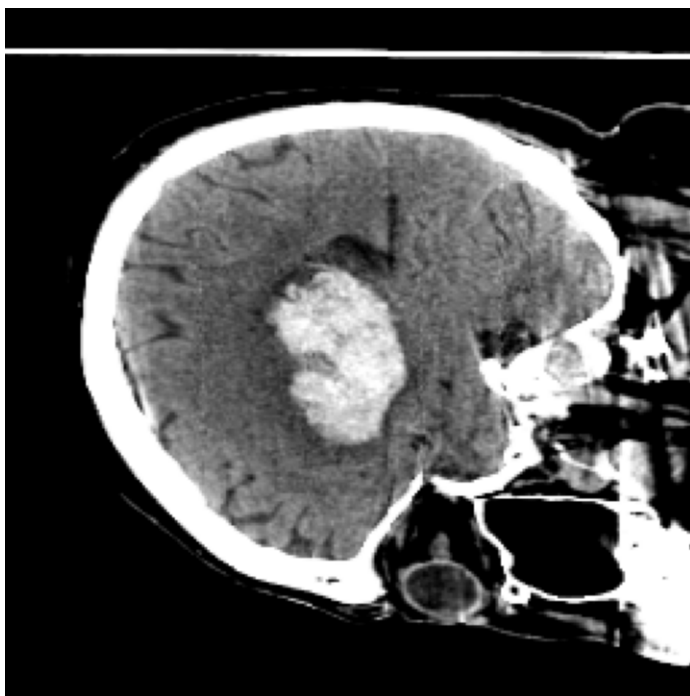

Axial Ground Truth



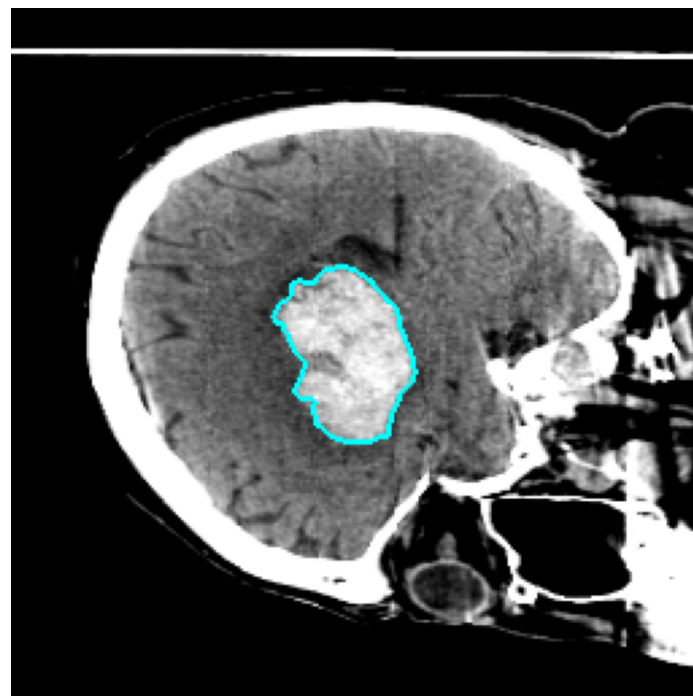

Axial Eval Composite

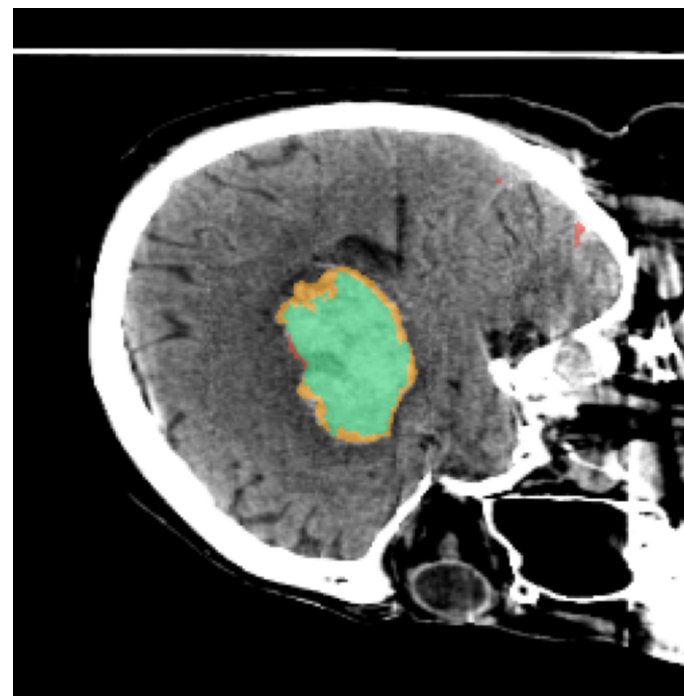

Patient: CQ500_0042
 Dice: 0.7517 | IoU: 0.6022
 Prec: 0.7474 | Rec: 0.7560 | Spec: 0.9993
 TP: 9096 | FP: 3074 | FN: 2935 | TN: 4179199
 GT Vol: 12031 | Pred Vol: 12170
 Over-seg: +25.6% | Under-seg: -24.4%

Diagnosis:
 Moderate agreement with mixed boundary discrepancies.

True Positive (TP)
 False Positive (FP)
 False Negative (FN)
 Ground Truth

Coronal Image



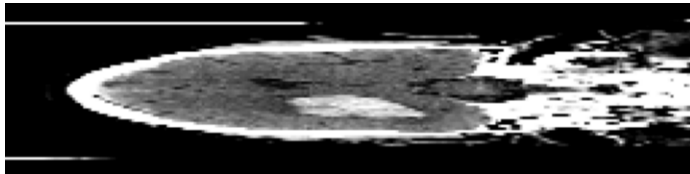

Coronal Ground Truth



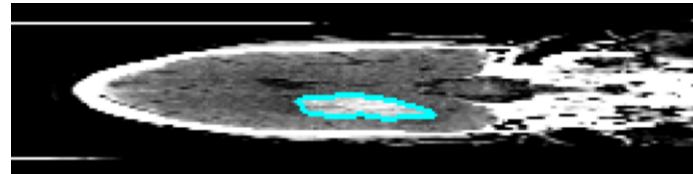

Coronal Eval Composite



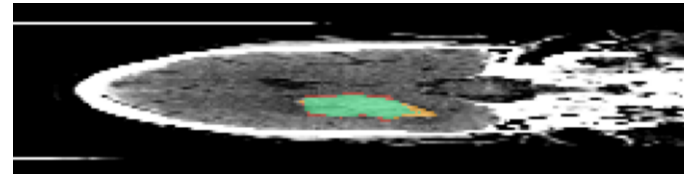

Sagittal Image



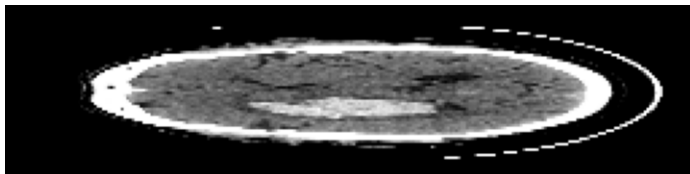

Sagittal Ground Truth



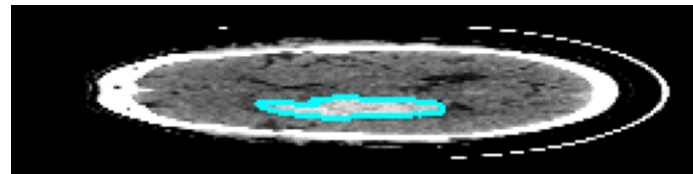

Sagittal Eval Composite

