

Axial Image



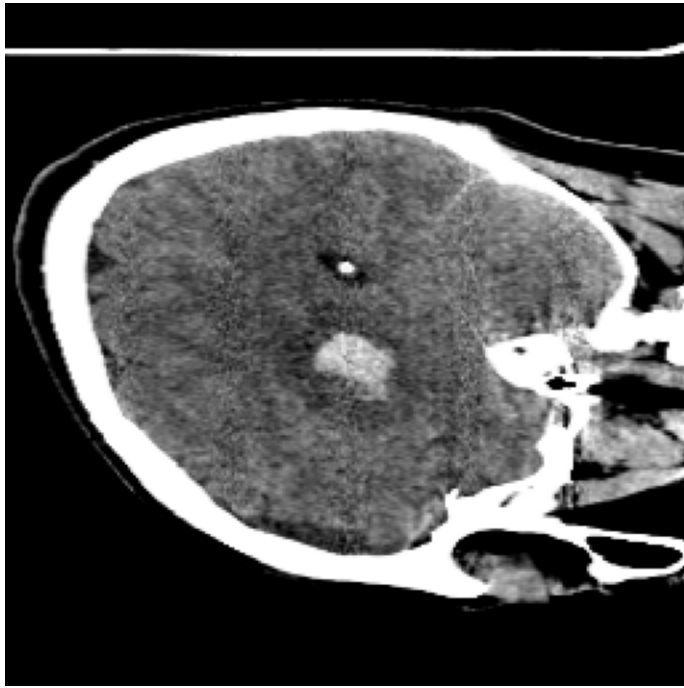

Axial Ground Truth



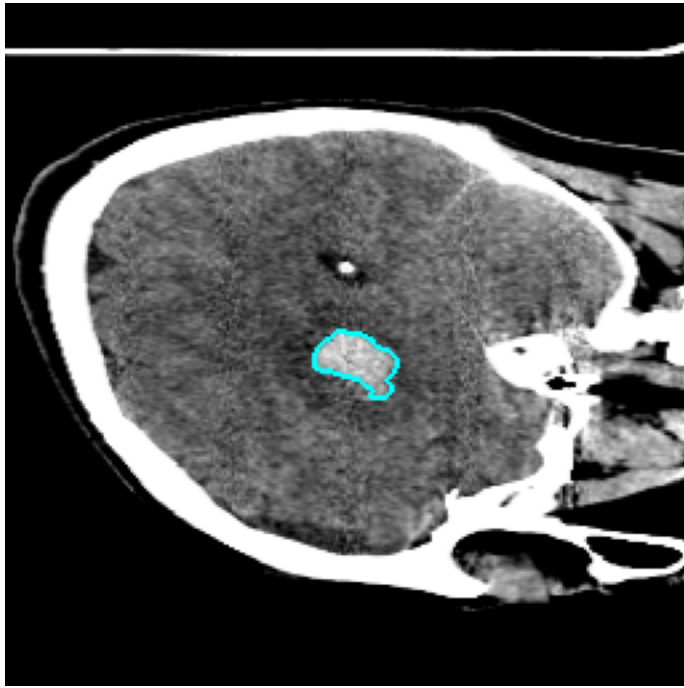

Axial Eval Composite

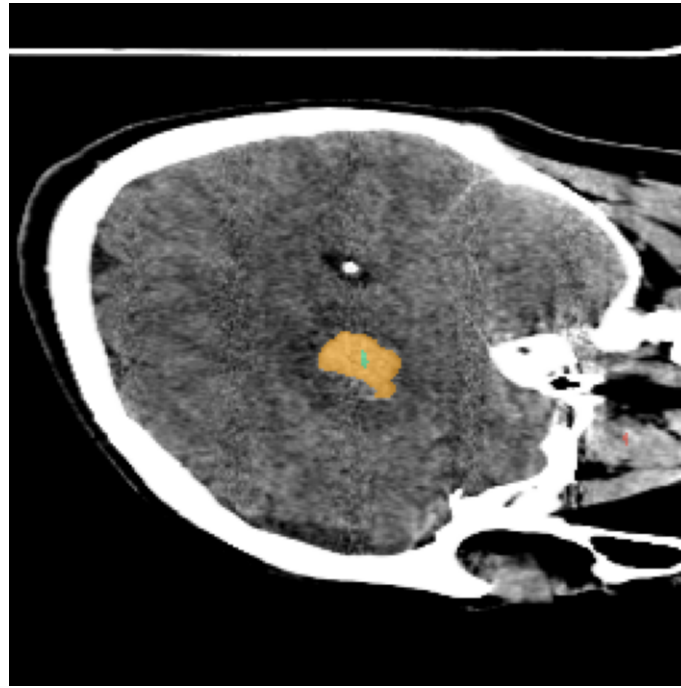

Patient: CQ500_0043
 Dice: 0.0293 | IoU: 0.0149
 Prec: 0.0375 | Rec: 0.0240 | Spec: 0.9998
 TP: 39 | FP: 1002 | FN: 1584 | TN: 4191679
 GT Vol: 1623 | Pred Vol: 1041
 Over-seg: +61.7% | Under-seg: -97.6%

Diagnosis:
 Severe under-segmentation; missed significant hemorrhage portions.

True Positive (TP)
 False Positive (FP)
 False Negative (FN)
 Ground Truth

Coronal Image



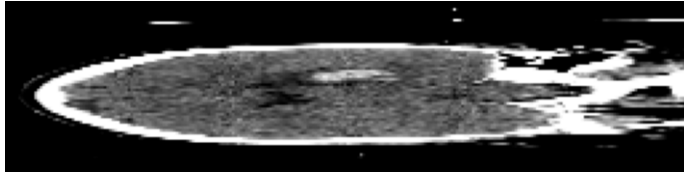

Coronal Ground Truth



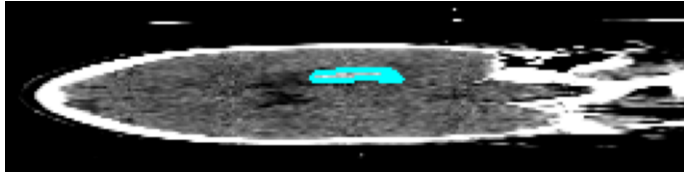

Coronal Eval Composite



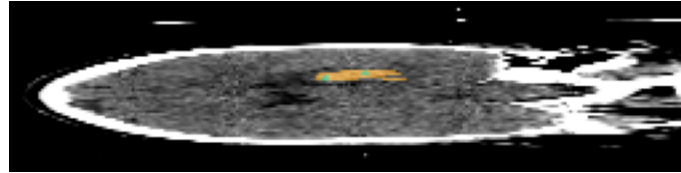

Sagittal Image



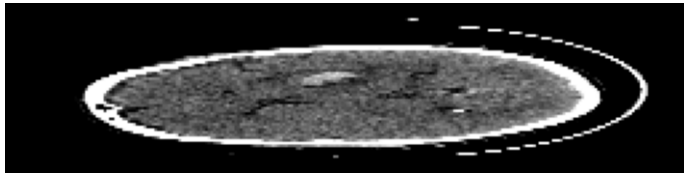

Sagittal Ground Truth



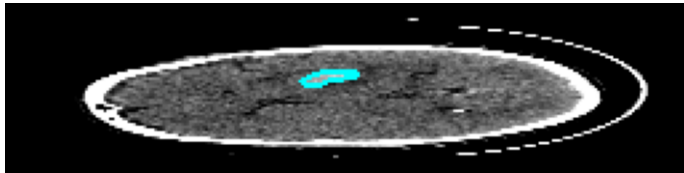

Sagittal Eval Composite

