Axial Image



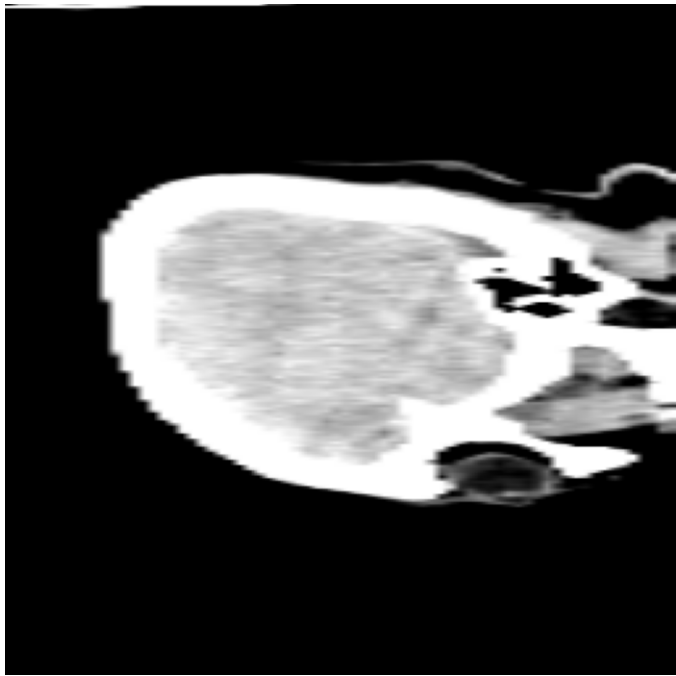

Axial Ground Truth



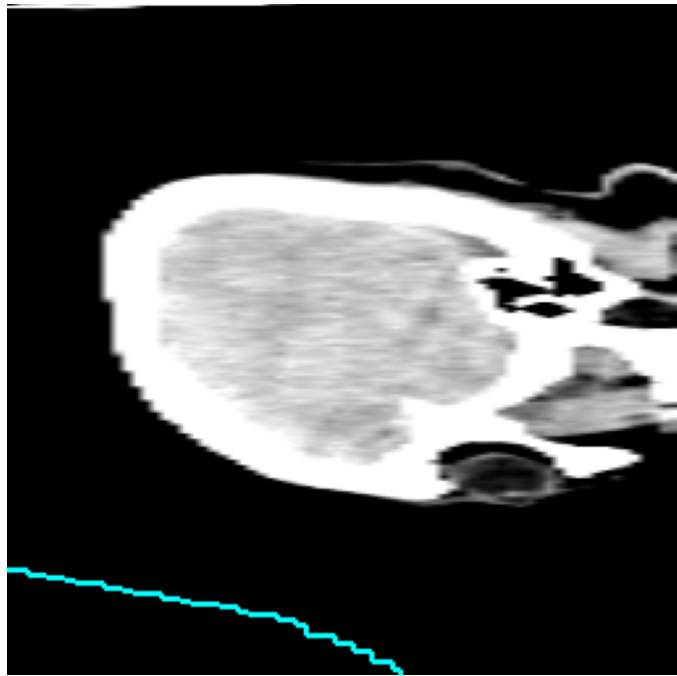

Axial Eval Composite

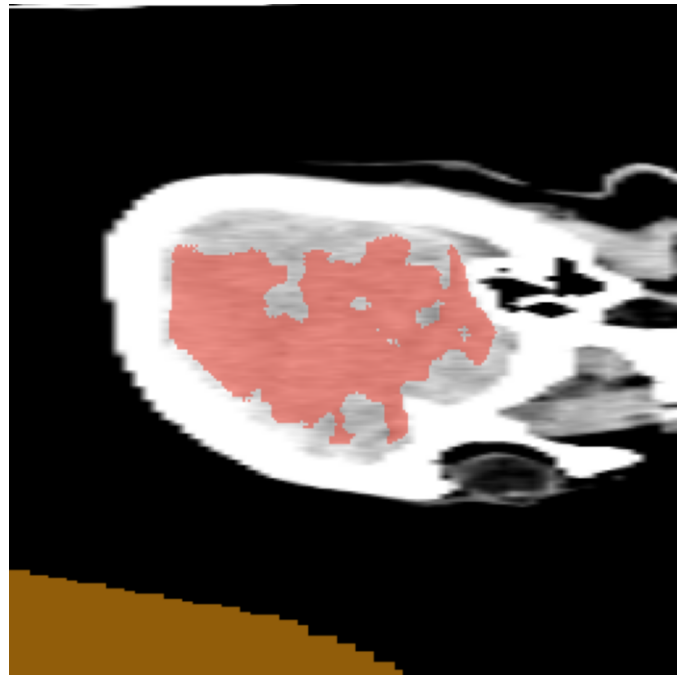

Patient: CQ500_0045
Dice: 0.0000 | IoU: 0.0000
Prec: 0.0000 | Rec: 0.0000 | Spec: 0.9840
TP: 0 | FP: 66758 | FN: 13242 | TN: 4114304
GT Vol: 13242 | Pred Vol: 66758
Over-seg: +504.1% | Under-seg: -100.0%

Diagnosis:
Severe over-segmentation; spurious false-positive clusters present.

- True Positive (TP)
- False Positive (FP)
- False Negative (FN)
- Ground Truth

Coronal Image



Coronal Ground Truth



Coronal Eval Composite



Sagittal Image



Sagittal Ground Truth



Sagittal Eval Composite

