Axial Image



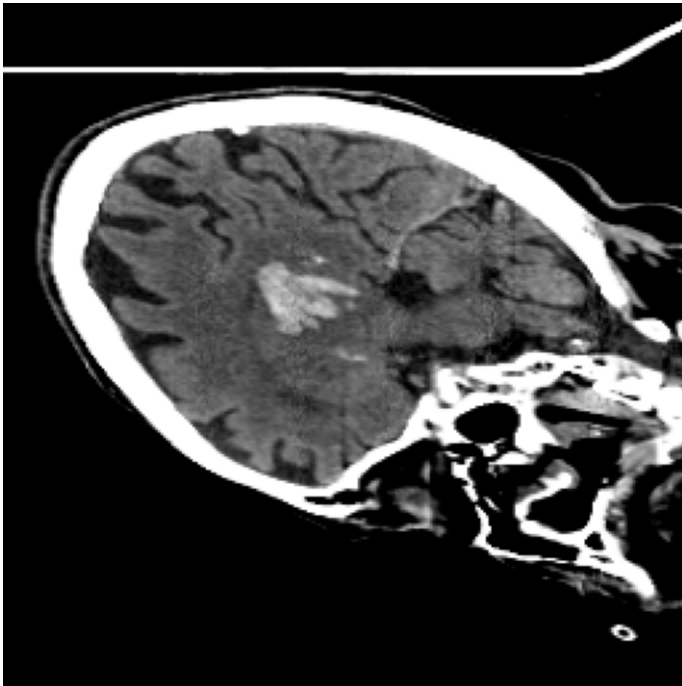

Axial Ground Truth



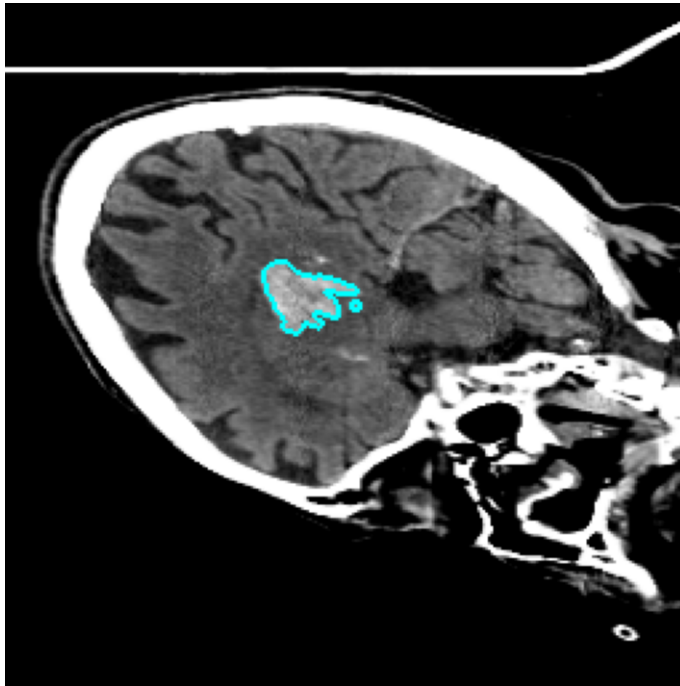

Axial Eval Composite

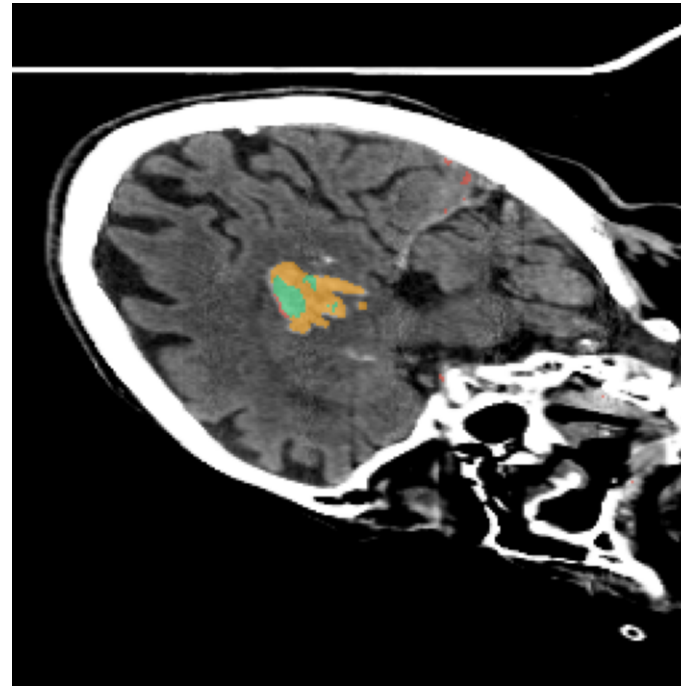

Patient: CQ500\_0049  
 Dice: 0.2349 | IoU: 0.1331  
 Prec: 0.2808 | Rec: 0.2019 | Spec: 0.9997  
 TP: 451 | FP: 1155 | FN: 1783 | TN: 4190915  
 GT Vol: 2234 | Pred Vol: 1606  
 Over-seg: +51.7% | Under-seg: -79.8%

Diagnosis:  
 Severe under-segmentation; missed significant hemorrhage portions.

True Positive (TP)  
 False Positive (FP)  
 False Negative (FN)  
 Ground Truth

Coronal Image



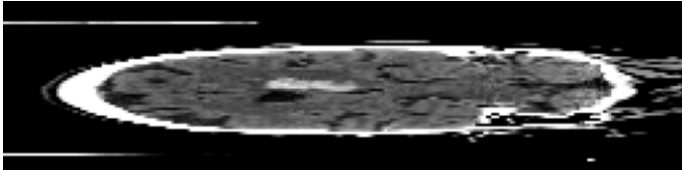

Coronal Ground Truth



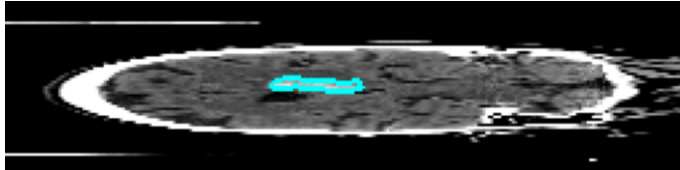

Coronal Eval Composite



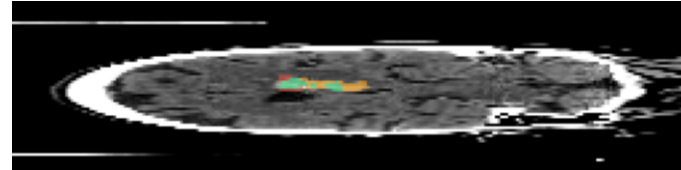

Sagittal Image



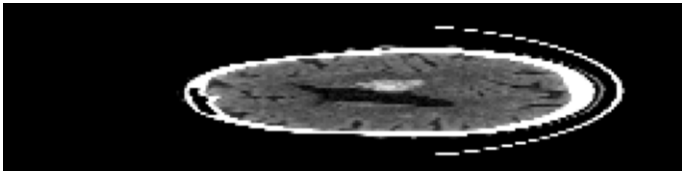

Sagittal Ground Truth



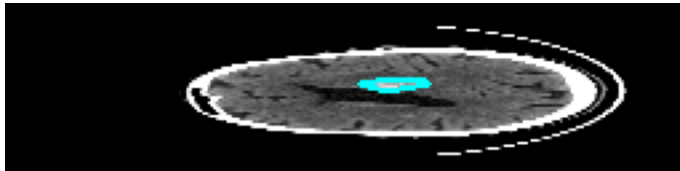

Sagittal Eval Composite

