Axial Image



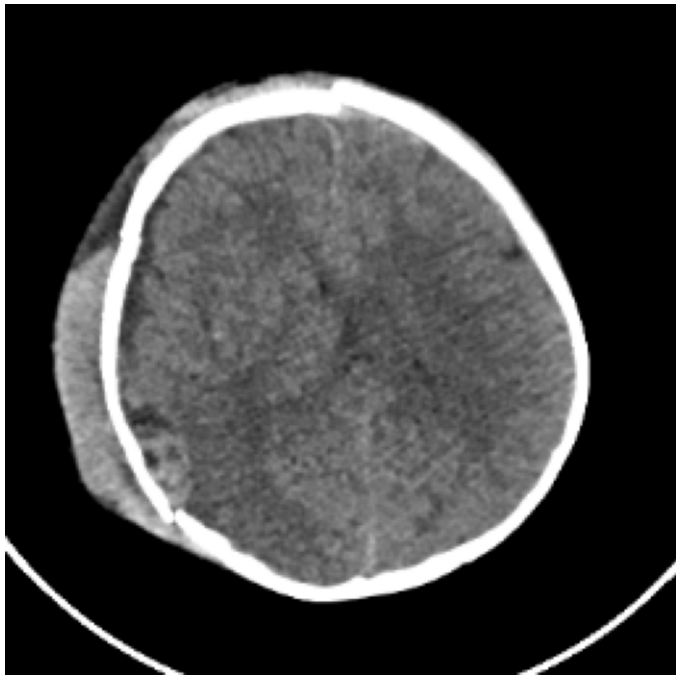

Axial Ground Truth



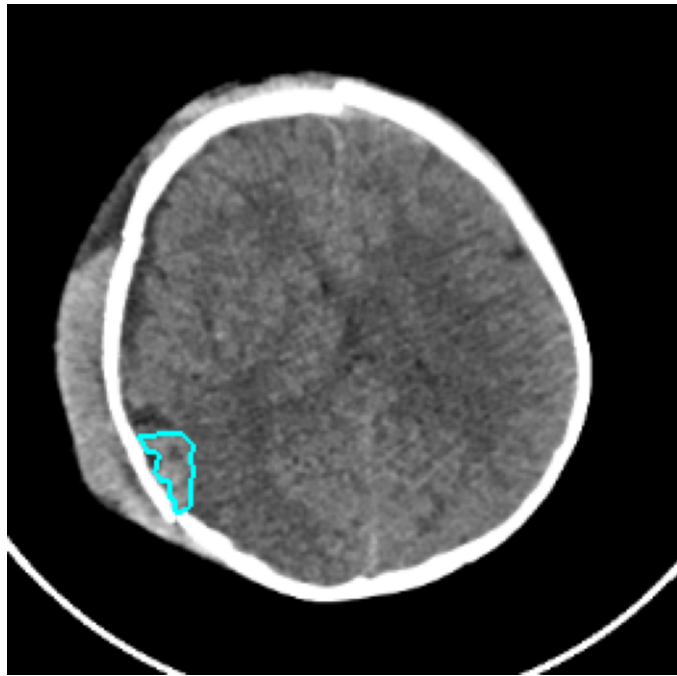

Axial Eval Composite

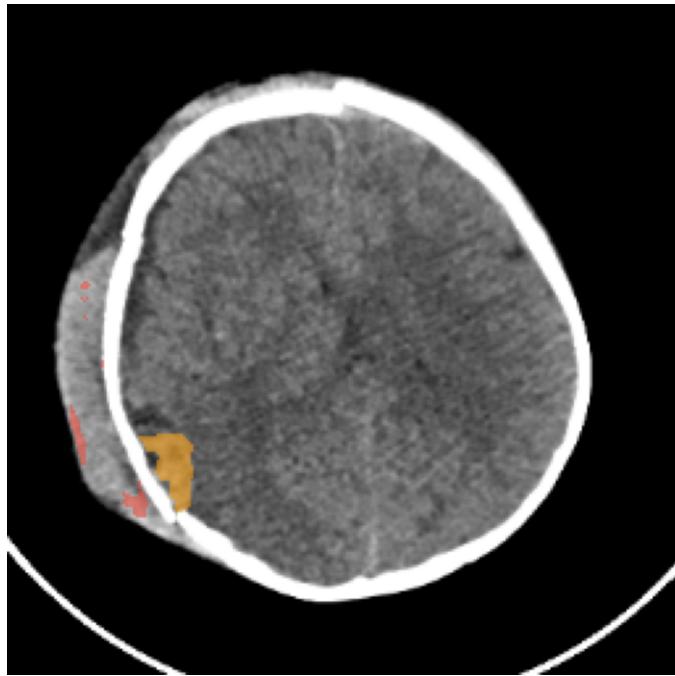

Patient: PHYSIO_0002
Dice: 0.0000 | IoU: 0.0000
Prec: 0.0000 | Rec: 0.0000 | Spec: 0.9993
TP: 0 | FP: 2784 | FN: 1728 | TN: 4189792
GT Vol: 1728 | Pred Vol: 2784
Over-seg: +161.1% | Under-seg: -100.0%

Diagnosis:
Severe over-segmentation; spurious false-positive clusters present.

- True Positive (TP)
- False Positive (FP)
- False Negative (FN)
- Ground Truth

Coronal Image



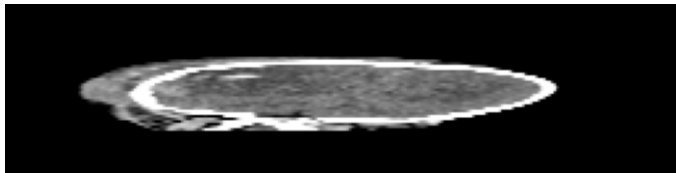

Coronal Ground Truth



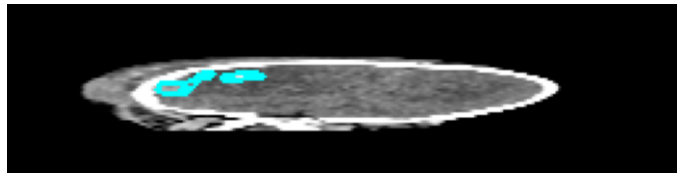

Coronal Eval Composite



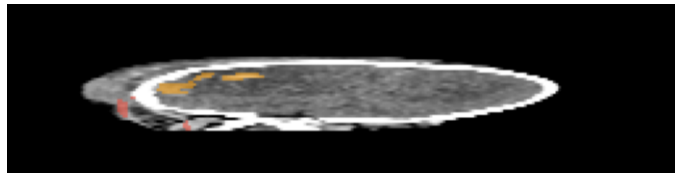

Sagittal Image



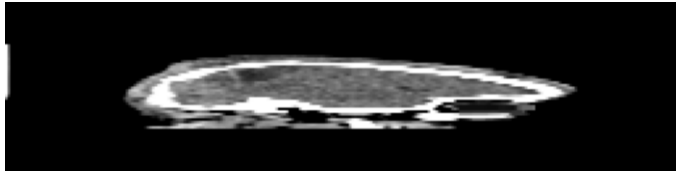

Sagittal Ground Truth



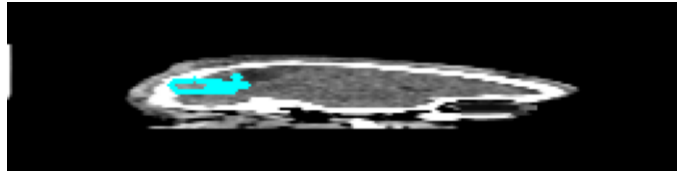

Sagittal Eval Composite

