Axial Image



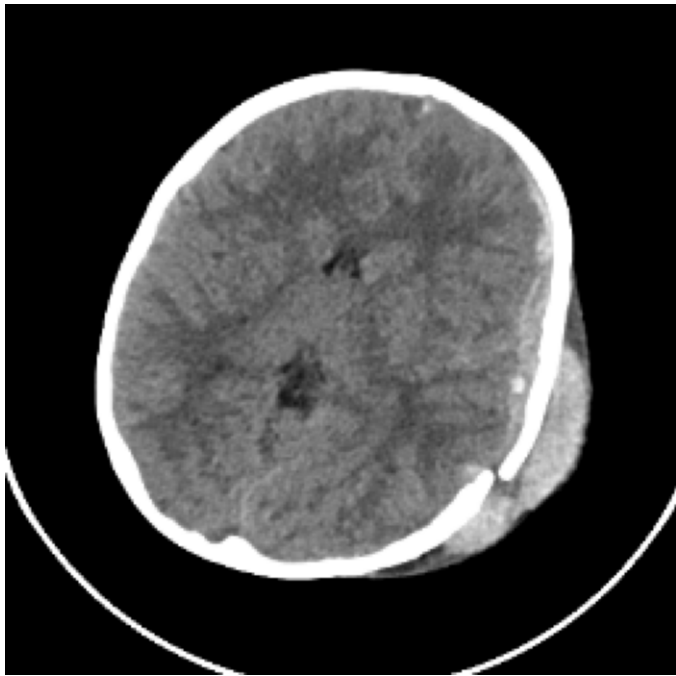

Axial Ground Truth



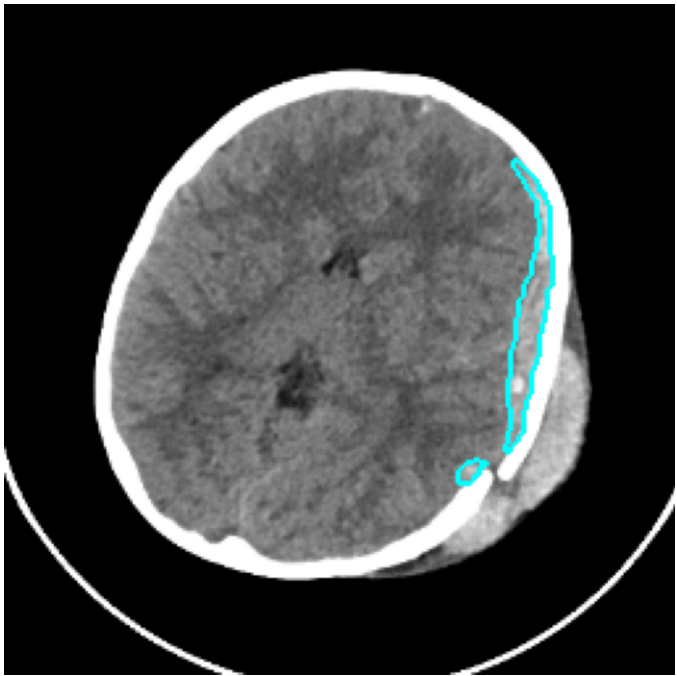

Axial Eval Composite

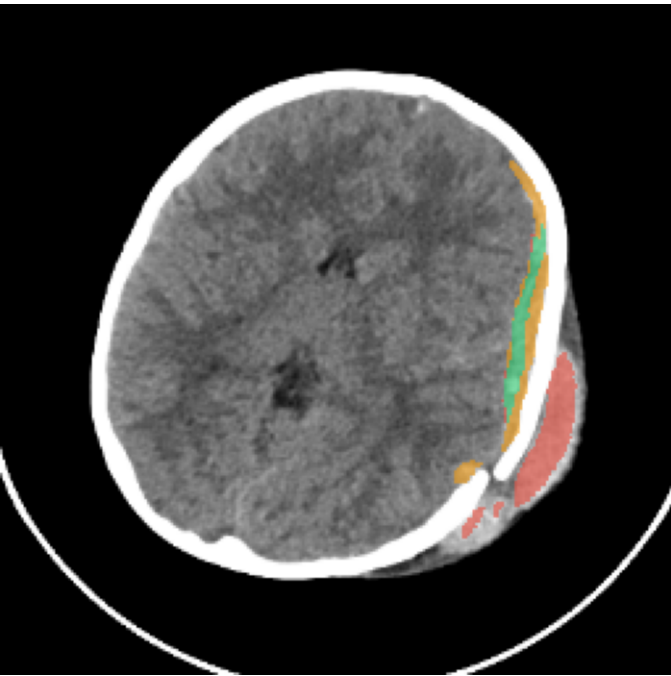

Patient: PHYSIO_0003
Dice: 0.1207 | IoU: 0.0642
Prec: 0.0879 | Rec: 0.1928 | Spec: 0.9954
TP: 1842 | FP: 19119 | FN: 7712 | TN: 4165631
GT Vol: 9554 | Pred Vol: 20961
Over-seg: +200.1% | Under-seg: -80.7%

Diagnosis:
Severe over-segmentation; spurious false-positive clusters present.

- True Positive (TP)
- False Positive (FP)
- False Negative (FN)
- Ground Truth

Coronal Image



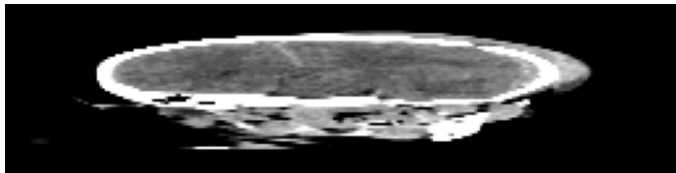

Coronal Ground Truth



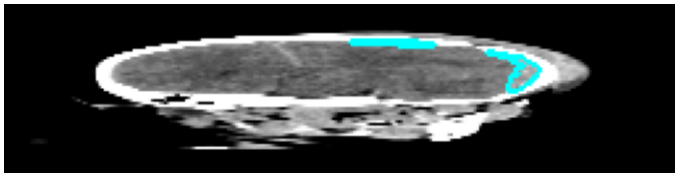

Coronal Eval Composite



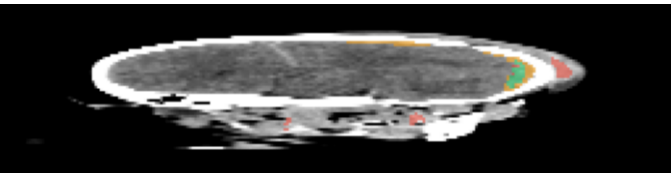

Sagittal Image



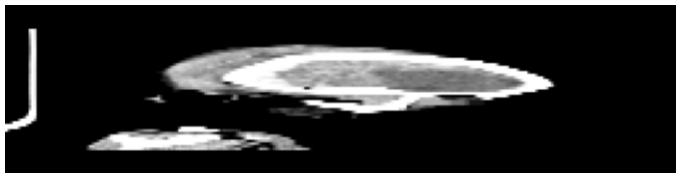

Sagittal Ground Truth



Sagittal Eval Composite

