Axial Image



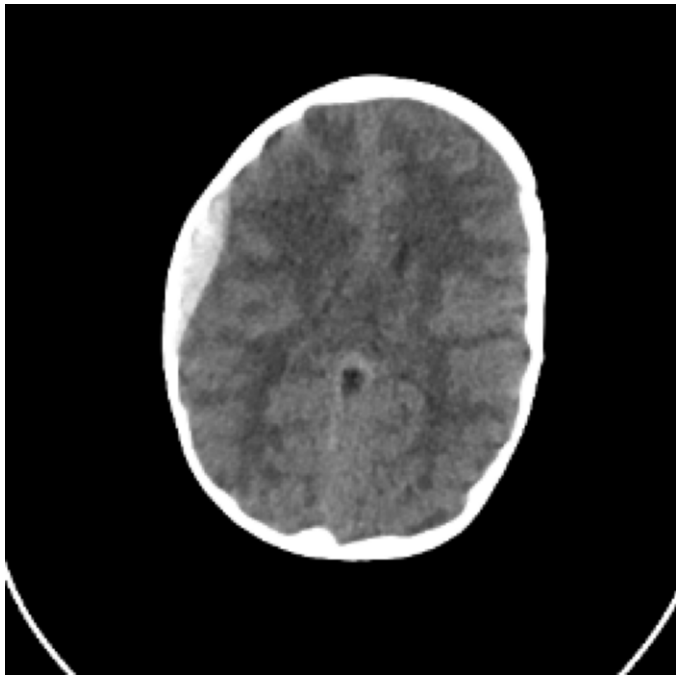

Axial Ground Truth



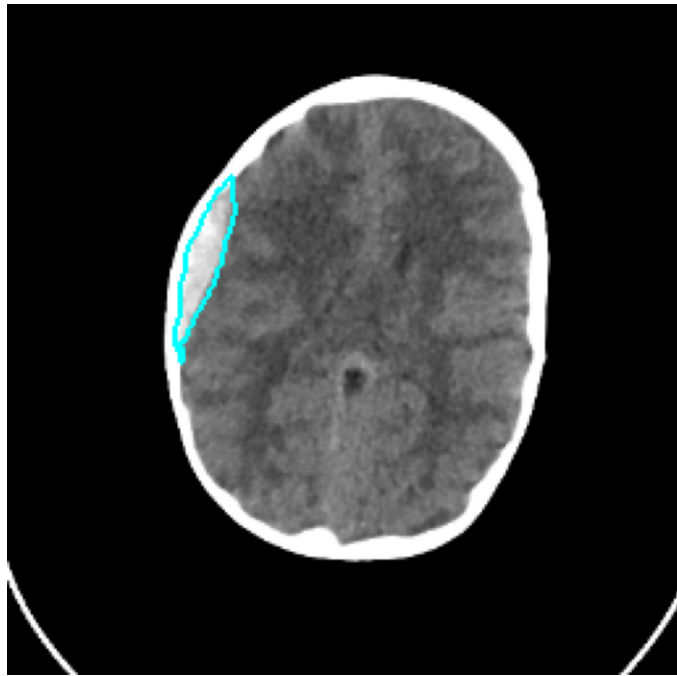

Axial Eval Composite



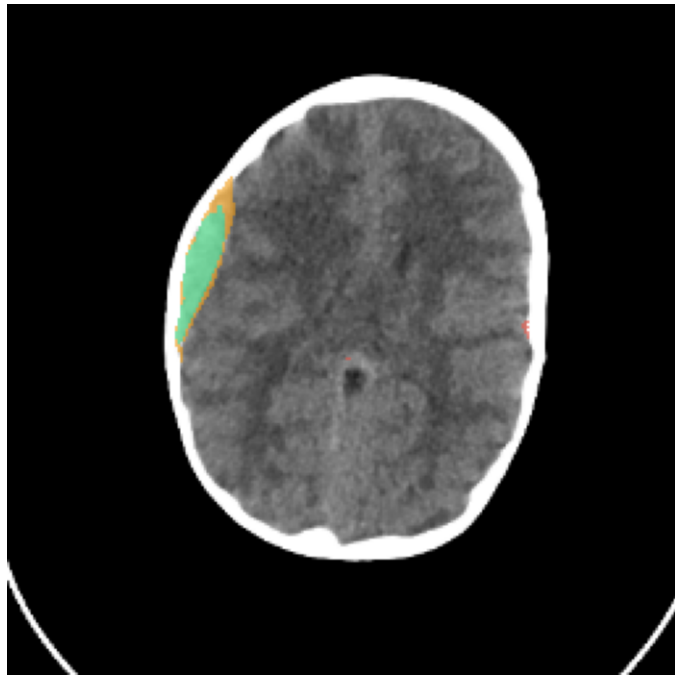

Patient: PHYSIO_0011
Dice: 0.5135 | IoU: 0.3454
Prec: 0.4214 | Rec: 0.6570 | Spec: 0.9991
TP: 2866 | FP: 3935 | FN: 1496 | TN: 4186007
GT Vol: 4362 | Pred Vol: 6801
Over-seg: +90.2% | Under-seg: -34.3%

Diagnosis:
Severe over-segmentation; spurious false-positive clusters present.

- True Positive (TP)
- False Positive (FP)
- False Negative (FN)
- Ground Truth

Coronal Image



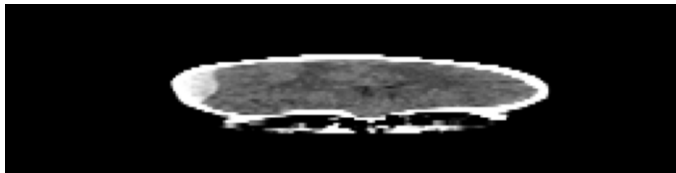

Coronal Ground Truth



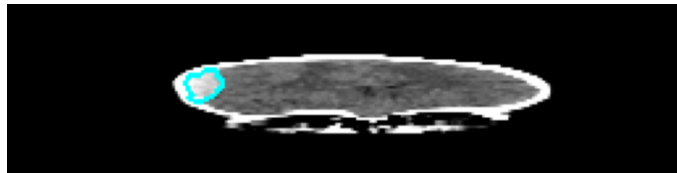

Coronal Eval Composite



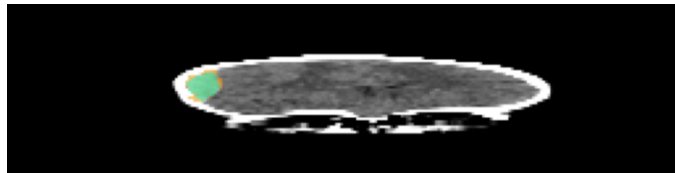

Sagittal Image



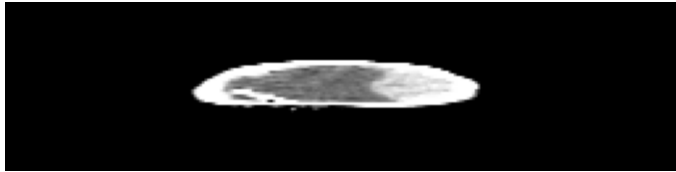

Sagittal Ground Truth



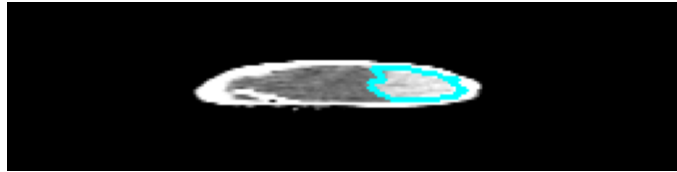

Sagittal Eval Composite

