Axial Image



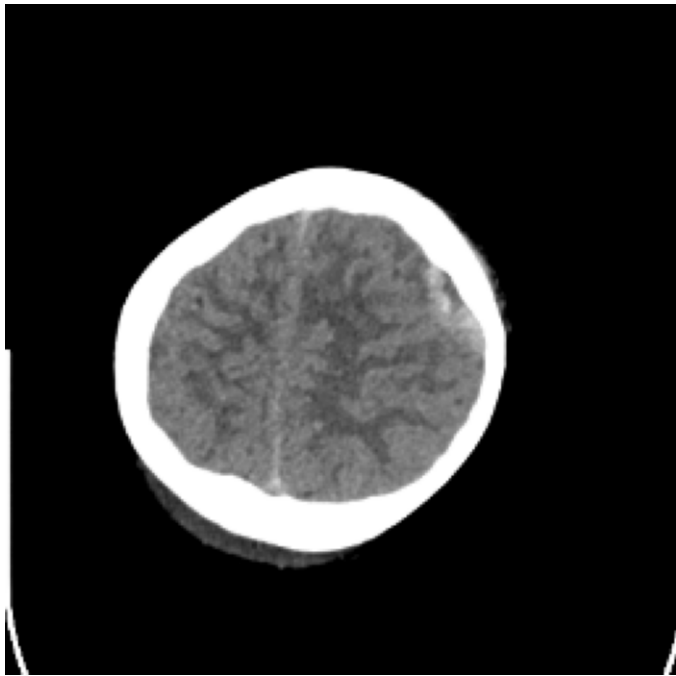

Axial Ground Truth



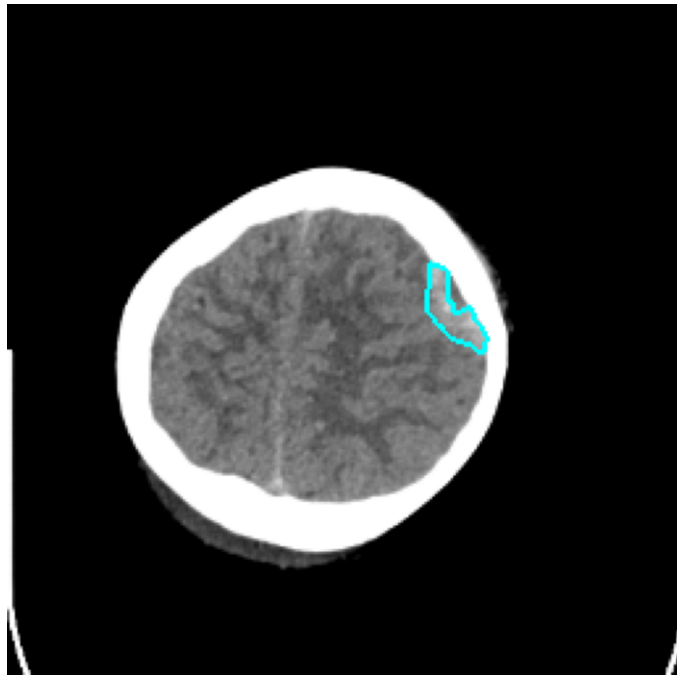

Axial Eval Composite

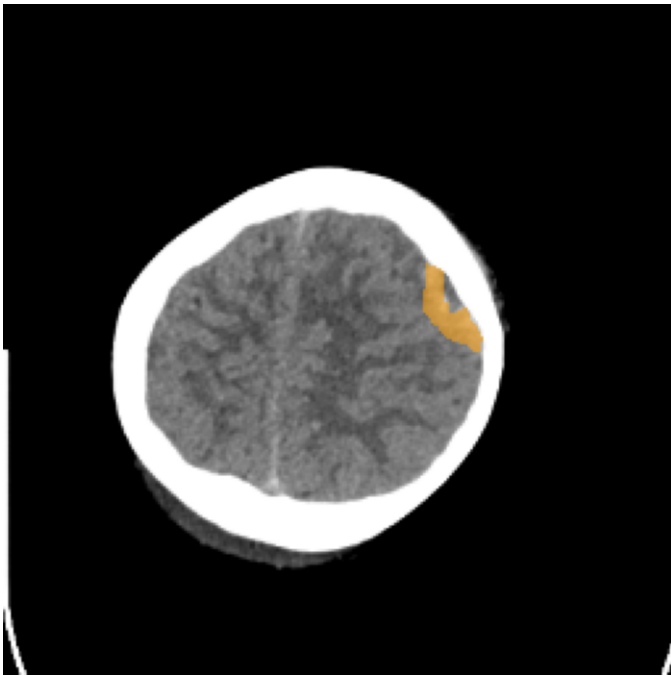

Patient: PHYSIO_0018
Dice: 0.0000 | IoU: 0.0000
Prec: 0.0000 | Rec: 0.0000 | Spec: 0.9988
TP: 0 | FP: 4843 | FN: 1280 | TN: 4188181
GT Vol: 1280 | Pred Vol: 4843
Over-seg: +378.4% | Under-seg: -100.0%

Diagnosis:
Severe over-segmentation; spurious false-positive clusters present.

- True Positive (TP)
- False Positive (FP)
- False Negative (FN)
- Ground Truth

Coronal Image



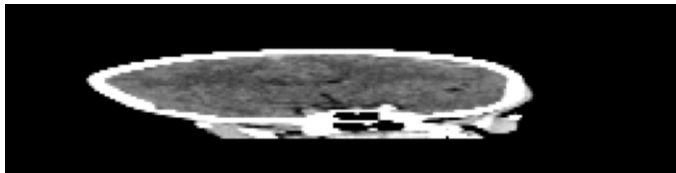

Coronal Ground Truth



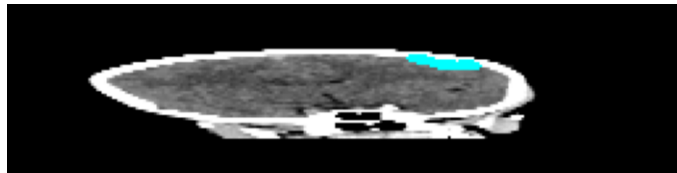

Coronal Eval Composite



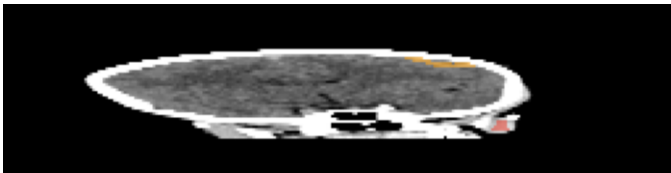

Sagittal Image



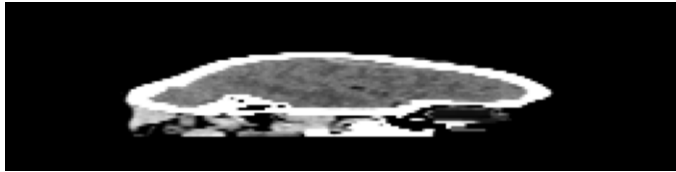

Sagittal Ground Truth



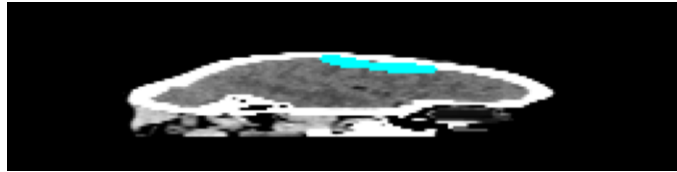

Sagittal Eval Composite

