Axial Image



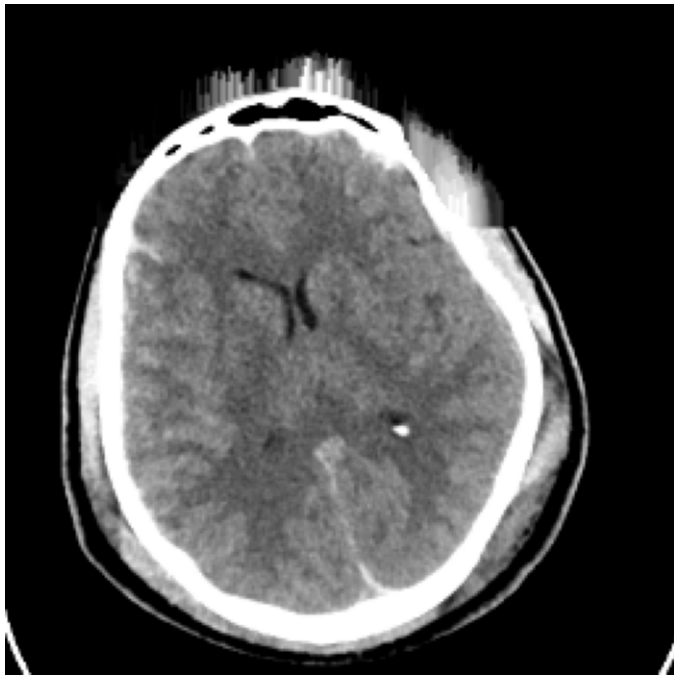

Axial Ground Truth



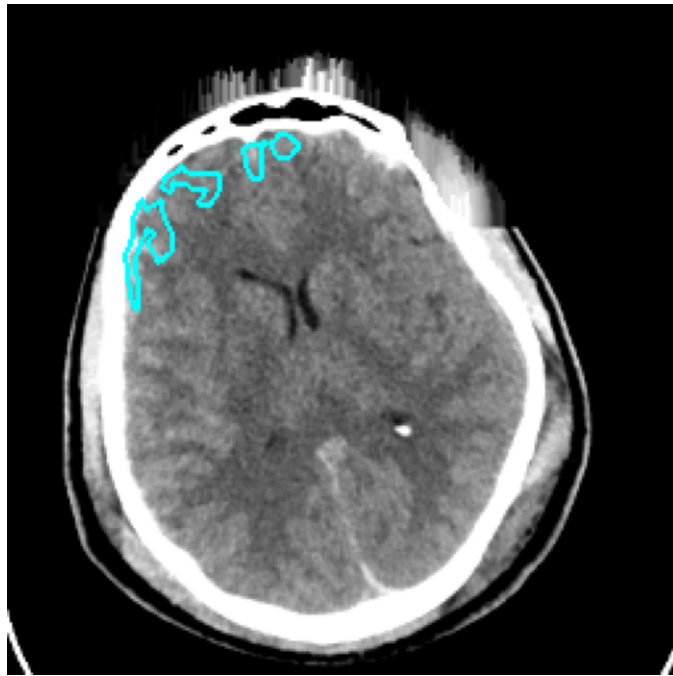

Axial Eval Composite

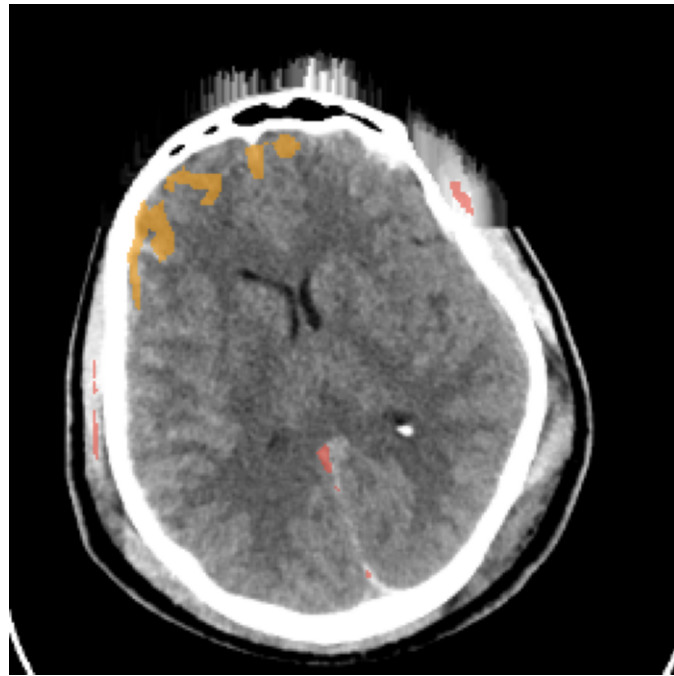

Patient: PHYSIO_0021
Dice: 0.0000 | IoU: 0.0000
Prec: 0.0000 | Rec: 0.0000 | Spec: 0.9962
TP: 0 | FP: 15989 | FN: 4138 | TN: 4174177
GT Vol: 4138 | Pred Vol: 15989
Over-seg: +386.4% | Under-seg: -100.0%

Diagnosis:
Severe over-segmentation; spurious false-positive clusters present.

True Positive (TP)
False Positive (FP)
False Negative (FN)
Ground Truth

Coronal Image



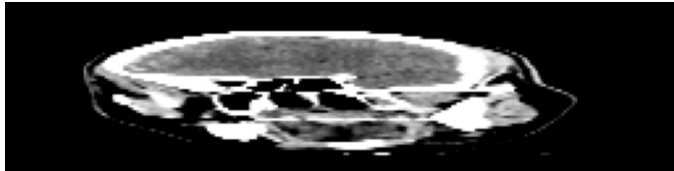

Coronal Ground Truth



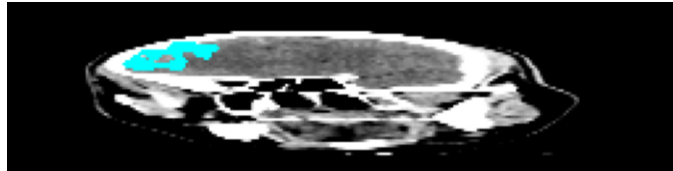

Coronal Eval Composite



Sagittal Image



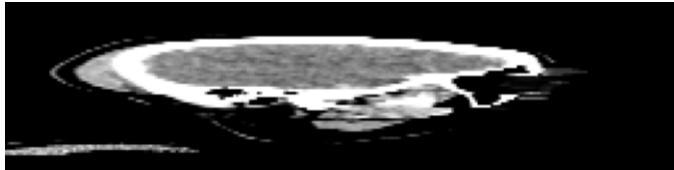

Sagittal Ground Truth



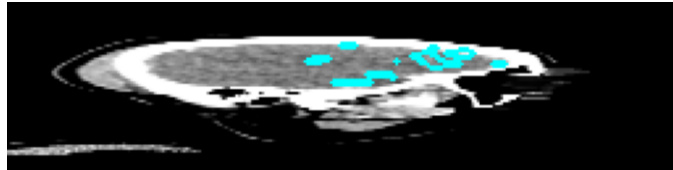

Sagittal Eval Composite

