Axial Image



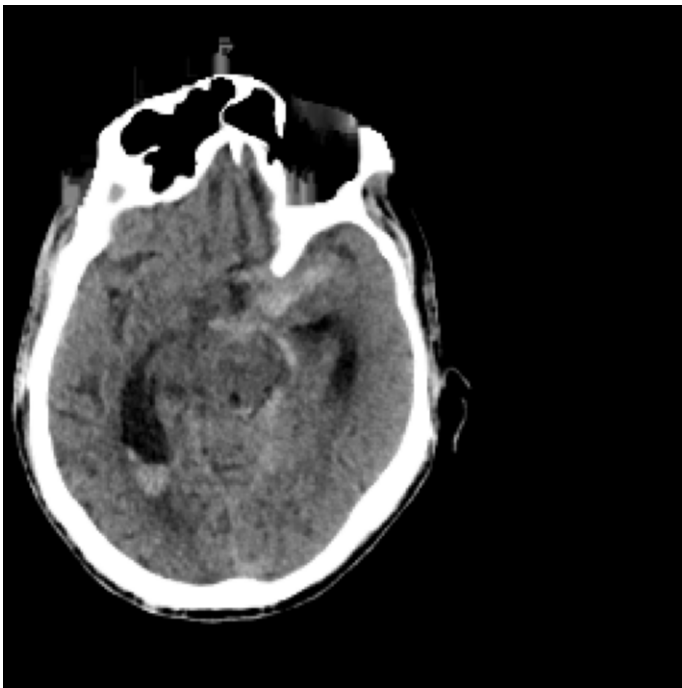

Axial Ground Truth



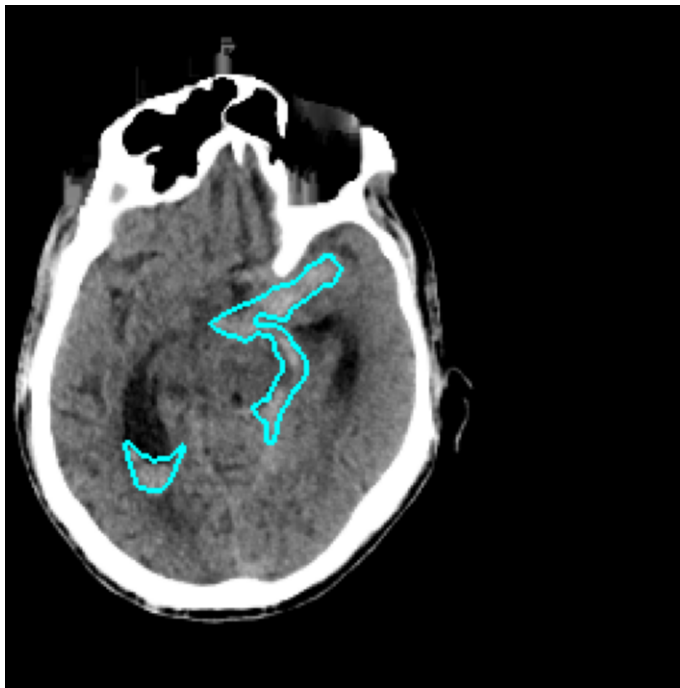

Axial Eval Composite



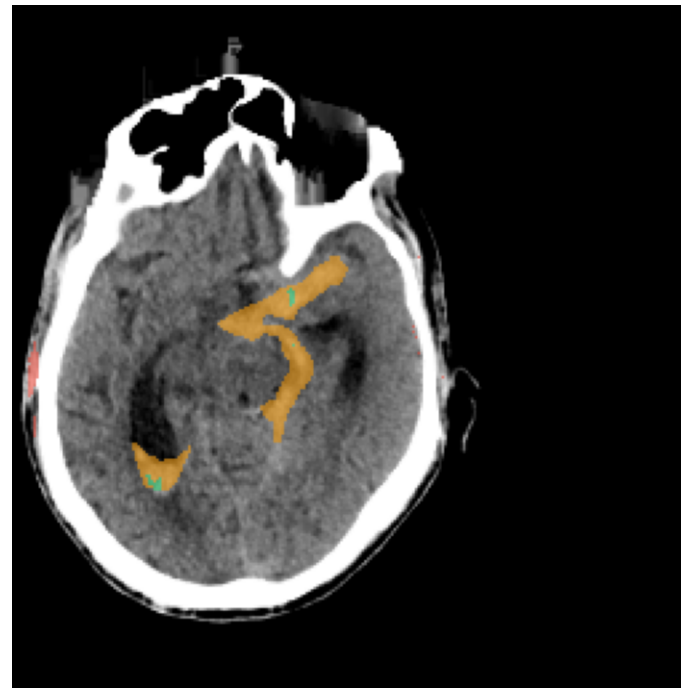

Patient: PHYSIO\_0025  
 Dice: 0.0312 | IoU: 0.0159  
 Prec: 0.0349 | Rec: 0.0283 | Spec: 0.9994  
 TP: 95 | FP: 2626 | FN: 3265 | TN: 4188318  
 GT Vol: 3360 | Pred Vol: 2721  
 Over-seg: +78.2% | Under-seg: -97.2%

Diagnosis:  
 Severe under-segmentation; missed significant  
 hemorrhage portions.

True Positive (TP)  
 False Positive (FP)  
 False Negative (FN)  
 Ground Truth

Coronal Image



Coronal Ground Truth



Coronal Eval Composite



Sagittal Image



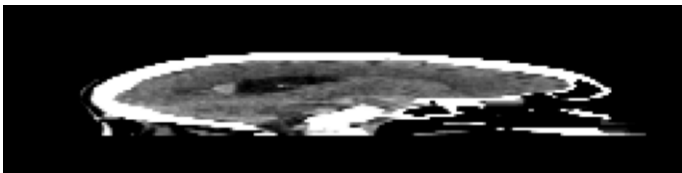

Sagittal Ground Truth



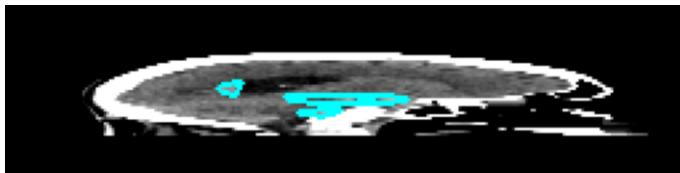

Sagittal Eval Composite

