Axial Image



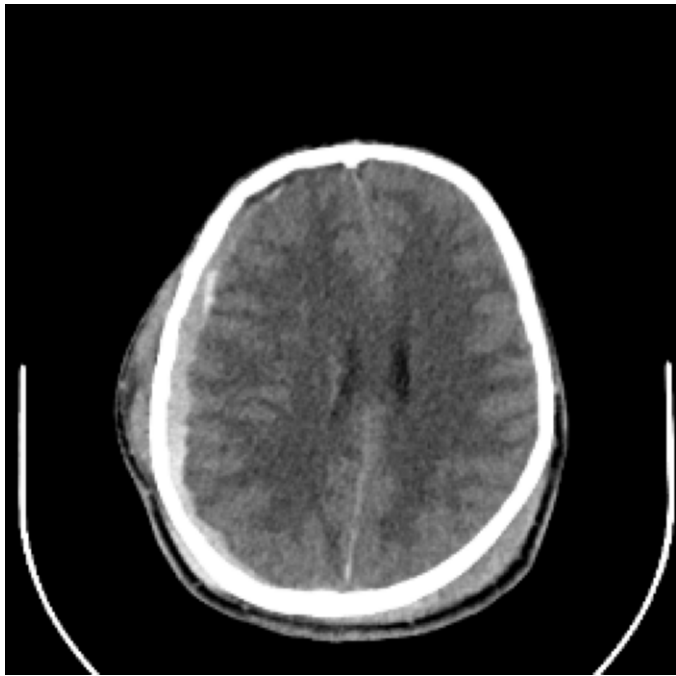

Axial Ground Truth



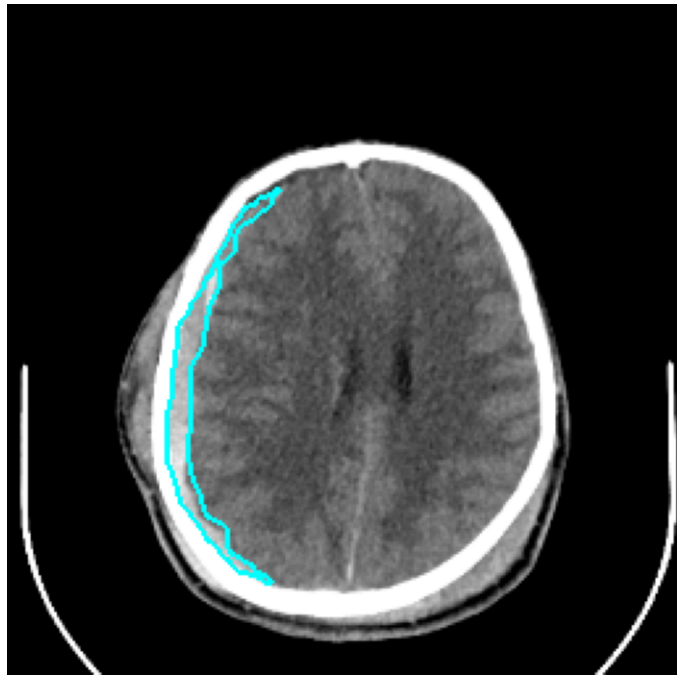

Axial Eval Composite



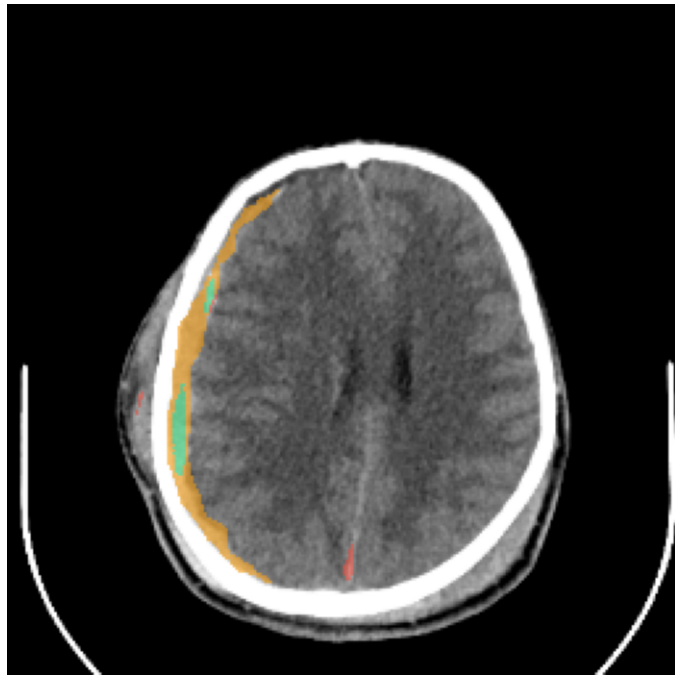

Patient: PHYSIO_0026
Dice: 0.0542 | IoU: 0.0278
Prec: 0.0344 | Rec: 0.1275 | Spec: 0.9915
TP: 1273 | FP: 35759 | FN: 8712 | TN: 4148560
GT Vol: 9985 | Pred Vol: 37032
Over-seg: +358.1% | Under-seg: -87.3%

Diagnosis:
Severe over-segmentation; spurious false-positive clusters present.

True Positive (TP)
False Positive (FP)
False Negative (FN)
Ground Truth

Coronal Image



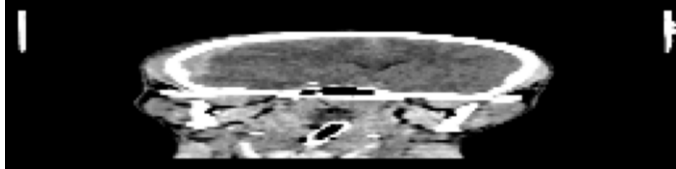

Coronal Ground Truth



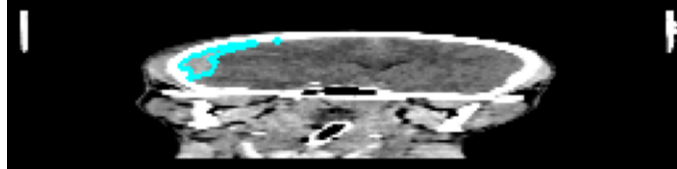

Coronal Eval Composite



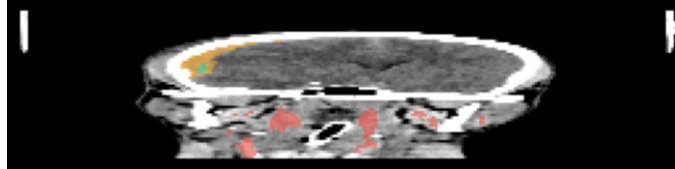

Sagittal Image



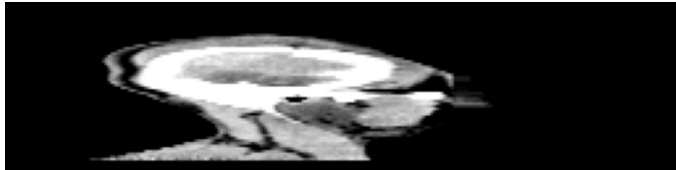

Sagittal Ground Truth



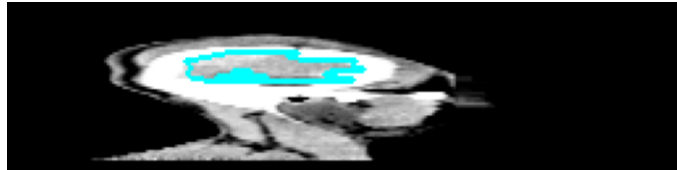

Sagittal Eval Composite

