Axial Image



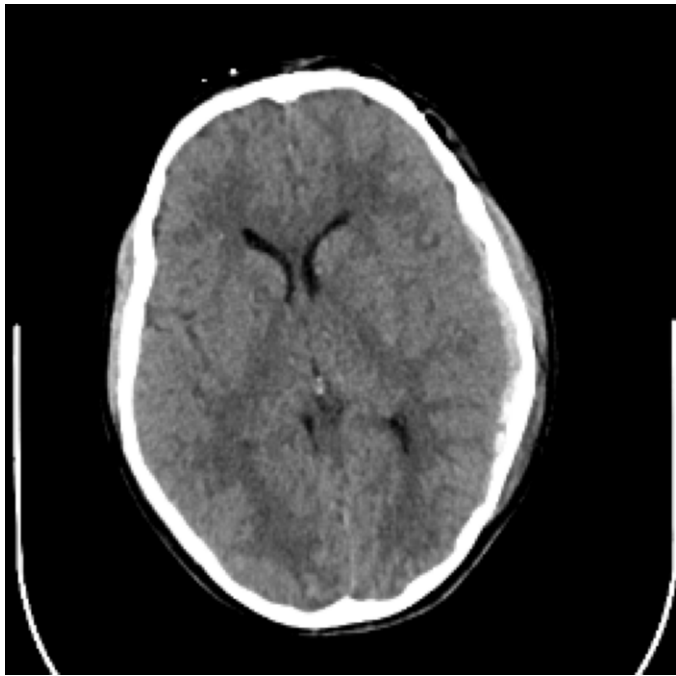

Axial Ground Truth



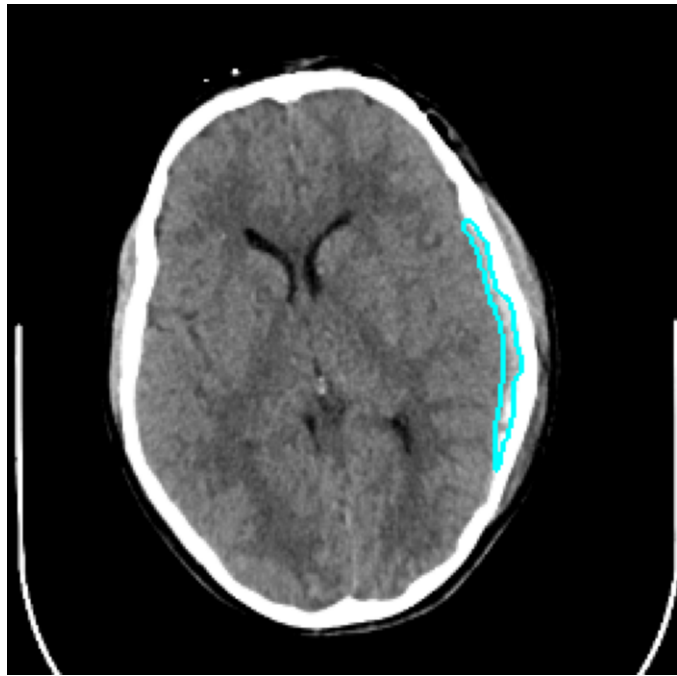

Axial Eval Composite



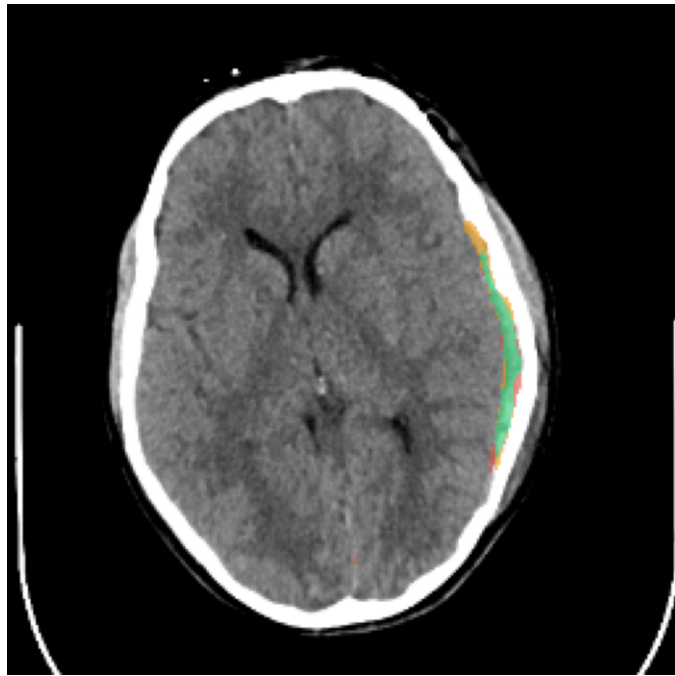

Patient: PHYSIO_0034
Dice: 0.2262 | IoU: 0.1275
Prec: 0.1351 | Rec: 0.6934 | Spec: 0.9979
TP: 1355 | FP: 8671 | FN: 599 | TN: 4183679
GT Vol: 1954 | Pred Vol: 10026
Over-seg: +443.8% | Under-seg: -30.7%

Diagnosis:
Severe over-segmentation; spurious false-positive clusters present.

True Positive (TP)
False Positive (FP)
False Negative (FN)
Ground Truth

Coronal Image



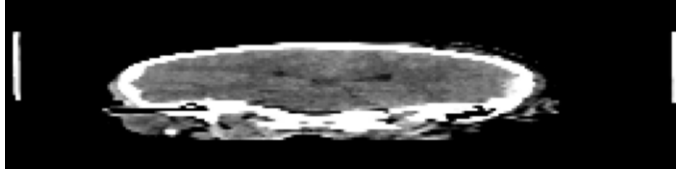

Coronal Ground Truth



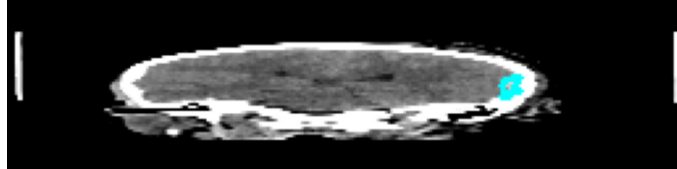

Coronal Eval Composite



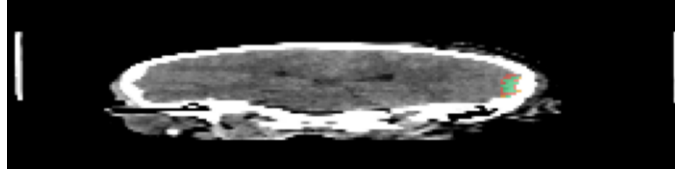

Sagittal Image



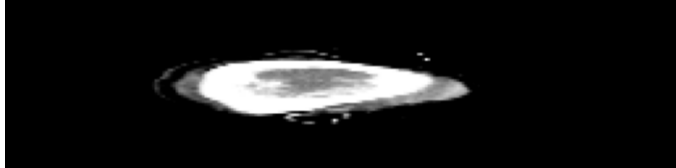

Sagittal Ground Truth



Sagittal Eval Composite

