

Axial Image



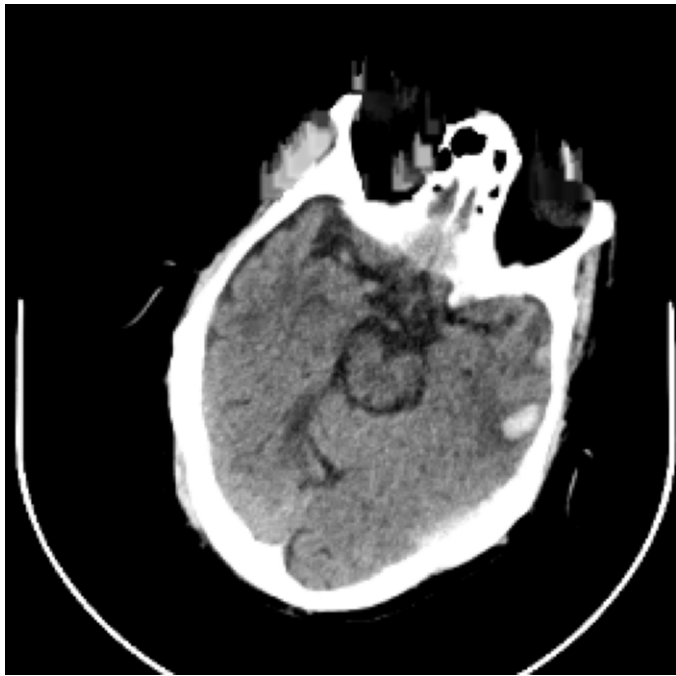

Axial Ground Truth



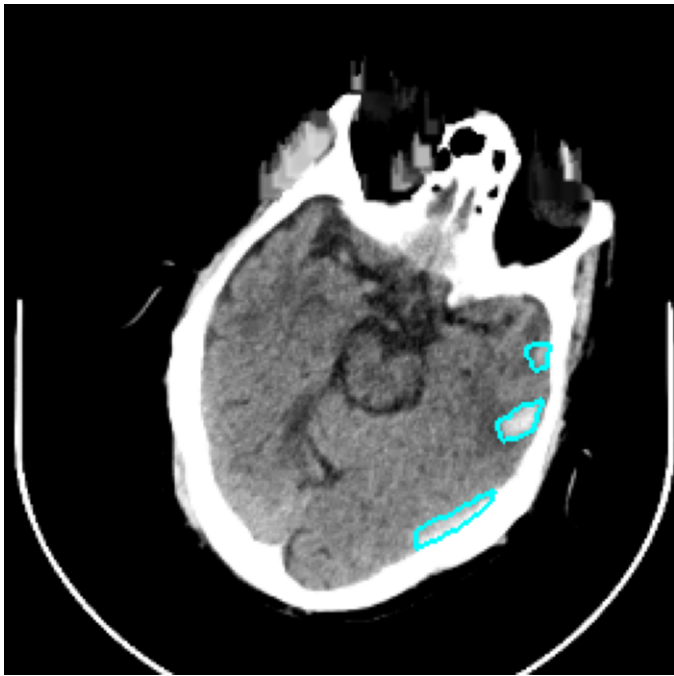

Axial Eval Composite



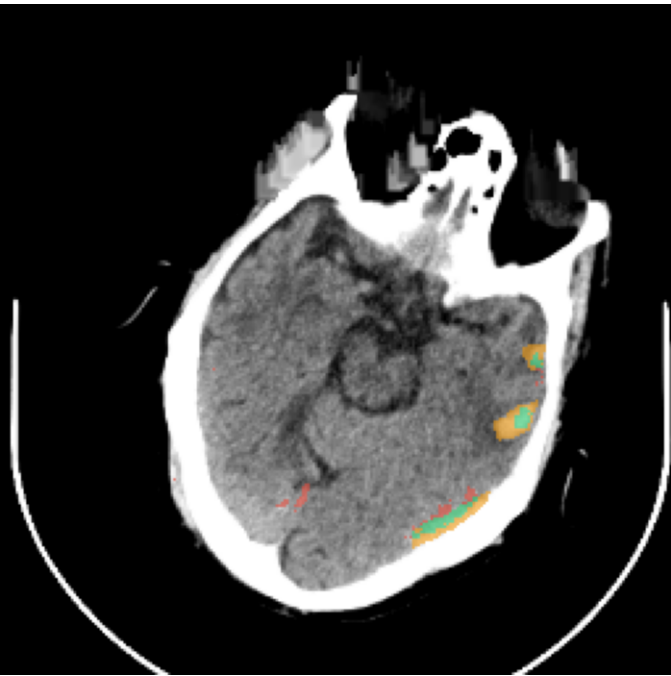

Patient: PHYSIO_0037
Dice: 0.2153 | IoU: 0.1206
Prec: 0.1553 | Rec: 0.3508 | Spec: 0.9990
TP: 789 | FP: 4292 | FN: 1460 | TN: 4187763
GT Vol: 2249 | Pred Vol: 5081
Over-seg: +190.8% | Under-seg: -64.9%

Diagnosis:
Severe over-segmentation; spurious false-positive clusters present.

- True Positive (TP)
- False Positive (FP)
- False Negative (FN)
- Ground Truth

Coronal Image



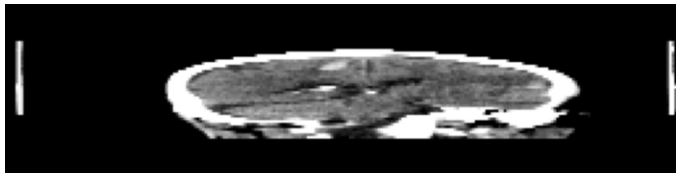

Coronal Ground Truth



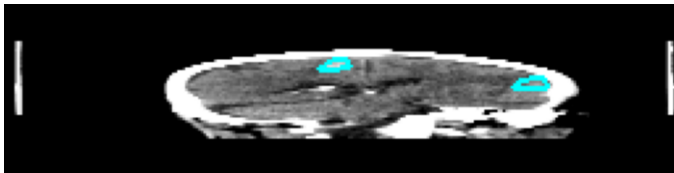

Coronal Eval Composite



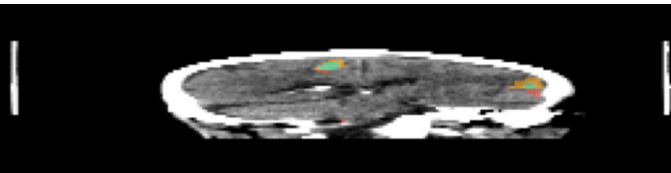

Sagittal Image



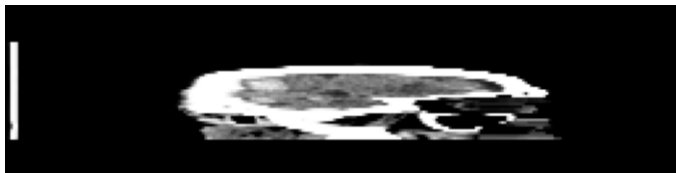

Sagittal Ground Truth



Sagittal Eval Composite

