Axial Image



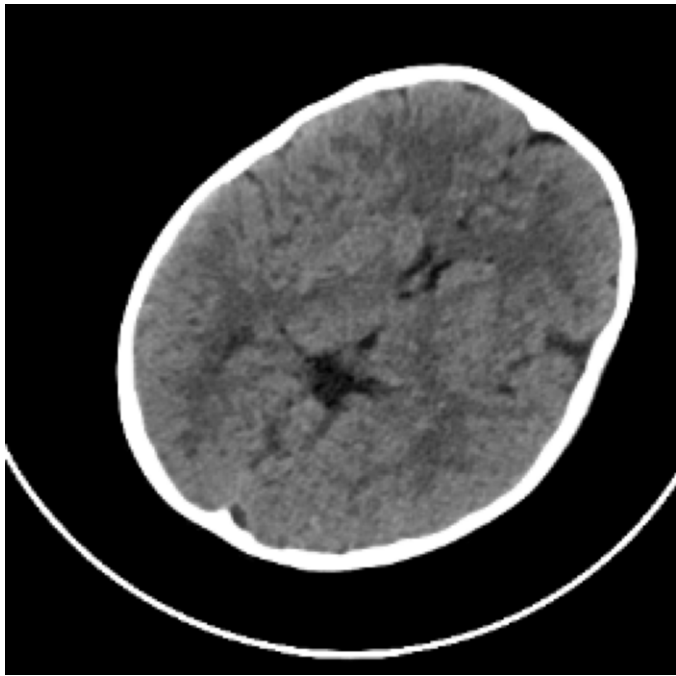

Axial Ground Truth



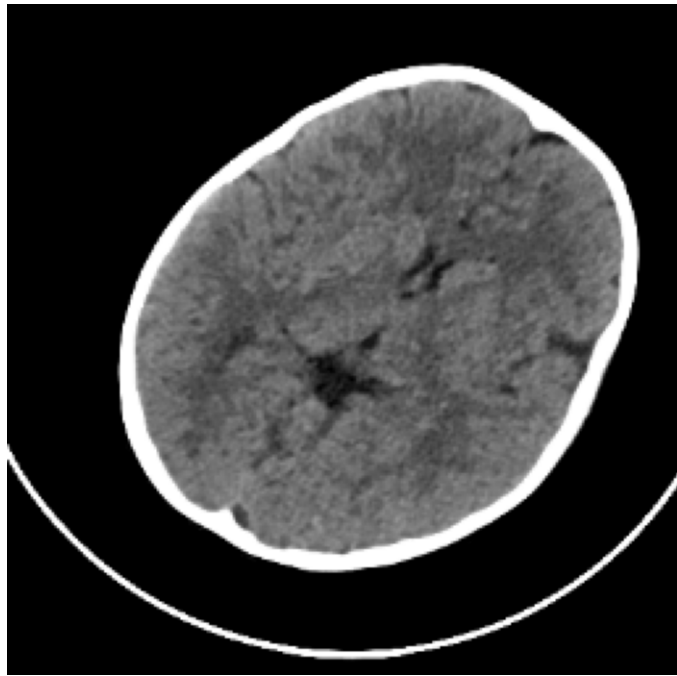

Axial Eval Composite

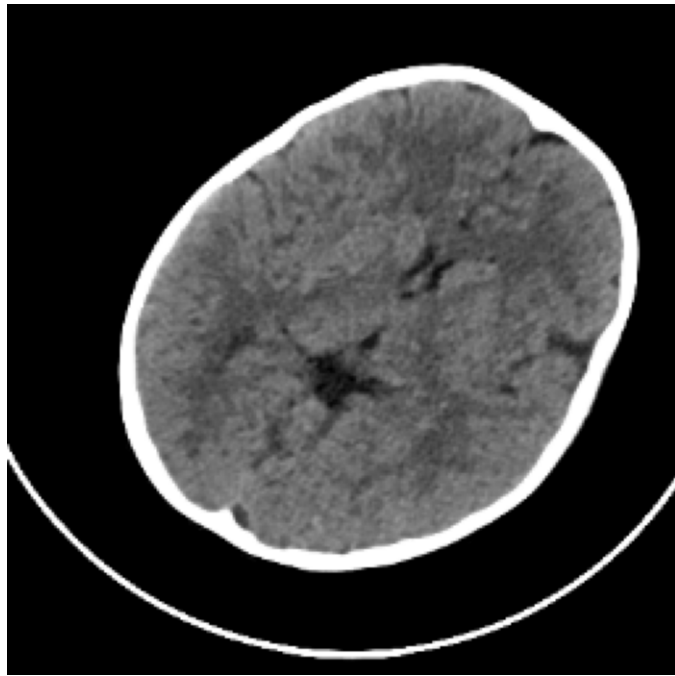

Patient: PHYSIO_0072
Dice: nan | IoU: nan
Prec: 0.0000 | Rec: 0.0000 | Spec: 0.9990
TP: 0 | FP: 4102 | FN: 0 | TN: 4190202
GT Vol: 0 | Pred Vol: 4102
Over-seg: +0.0% | Under-seg: -0.0%

Diagnosis:
Severe over-segmentation; spurious false-positive clusters present.

- True Positive (TP)
- False Positive (FP)
- False Negative (FN)
- Ground Truth

Coronal Image



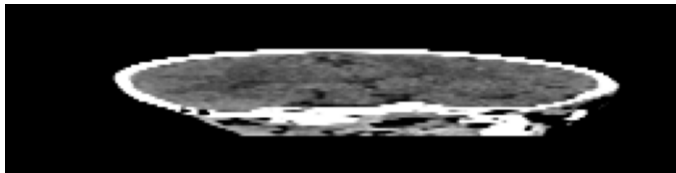

Coronal Ground Truth



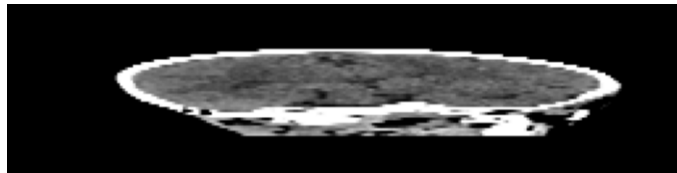

Coronal Eval Composite



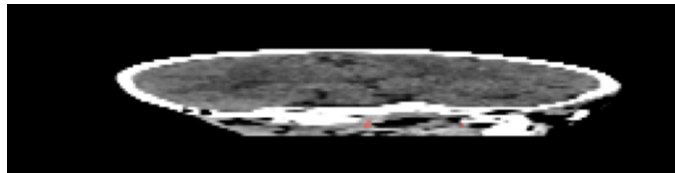

Sagittal Image



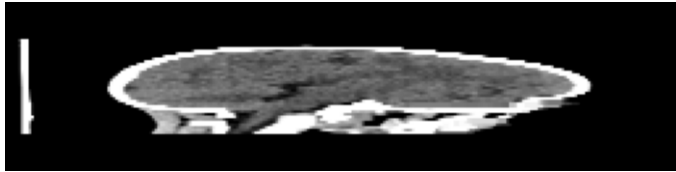

Sagittal Ground Truth



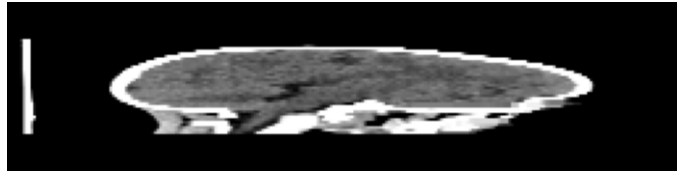

Sagittal Eval Composite

