Axial Image



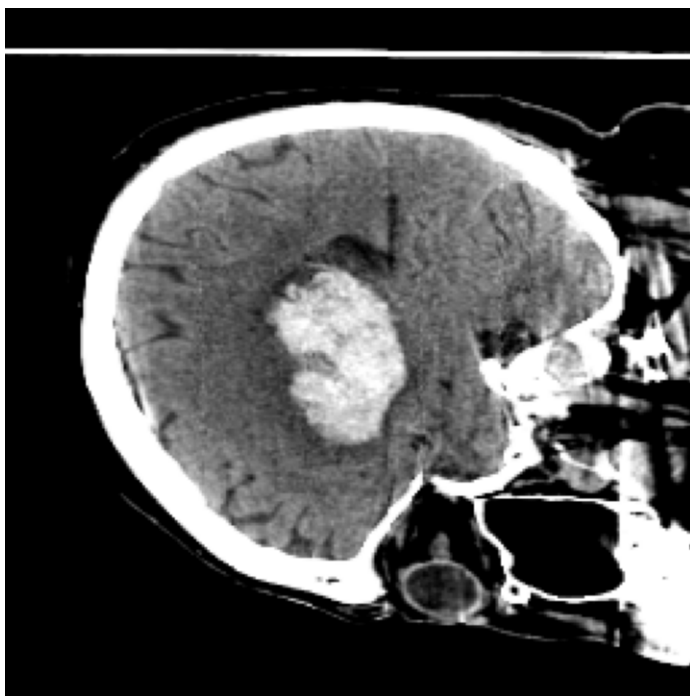

Axial Ground Truth



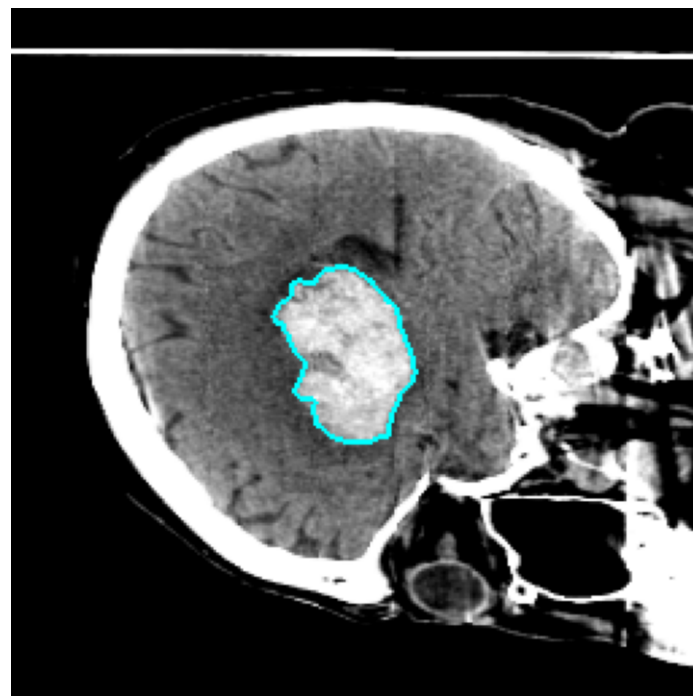

Axial Eval Composite

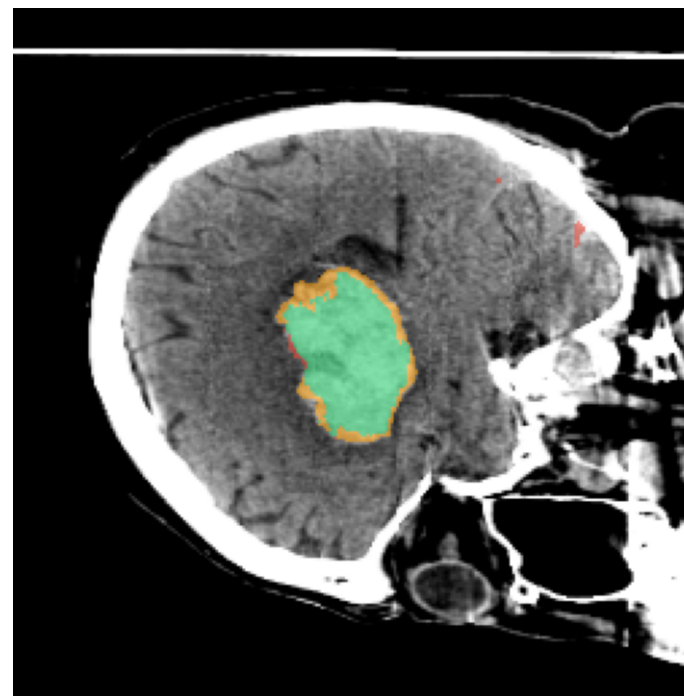

Patient: CQ500_0042
 Dice: 0.7517 | IoU: 0.6022
 Prec: 0.7474 | Rec: 0.7560 | Spec: 0.9993
 TP: 9096 | FP: 3074 | FN: 2935 | TN: 4179199
 GT Vol: 12031 | Pred Vol: 12170
 Over-seg: +25.6% | Under-seg: -24.4%

Diagnosis:
 Moderate agreement with mixed boundary discrepancies.

■ True Positive (TP)
■ False Positive (FP)
■ False Negative (FN)
■ Ground Truth

Coronal Image



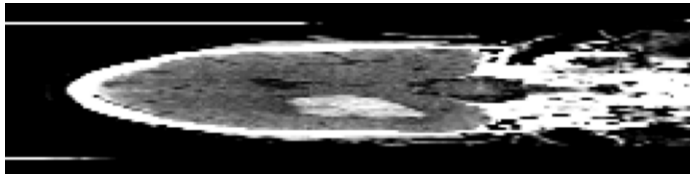

Coronal Ground Truth



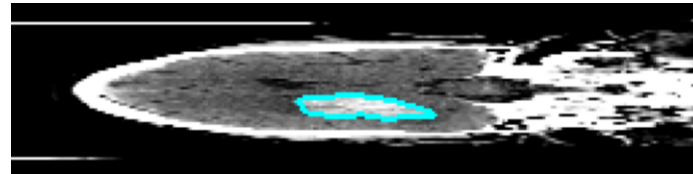

Coronal Eval Composite



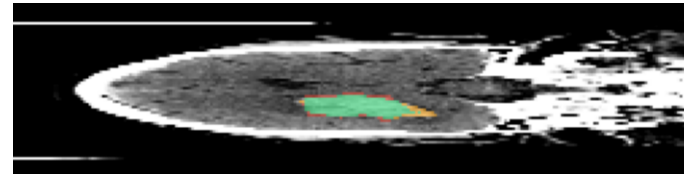

Sagittal Image



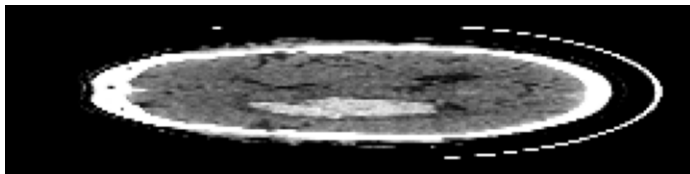

Sagittal Ground Truth



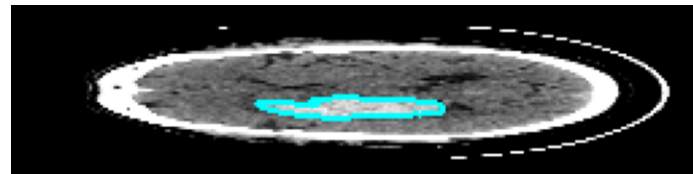

Sagittal Eval Composite

