Axial Image



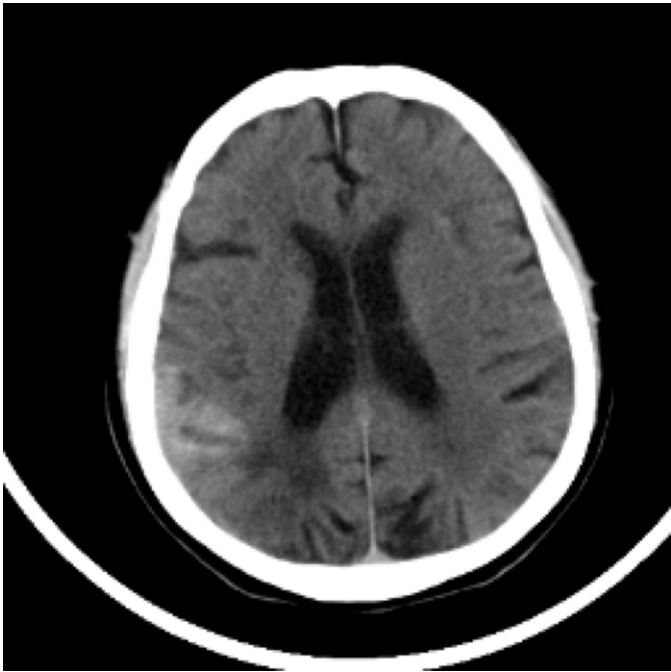

Axial Ground Truth



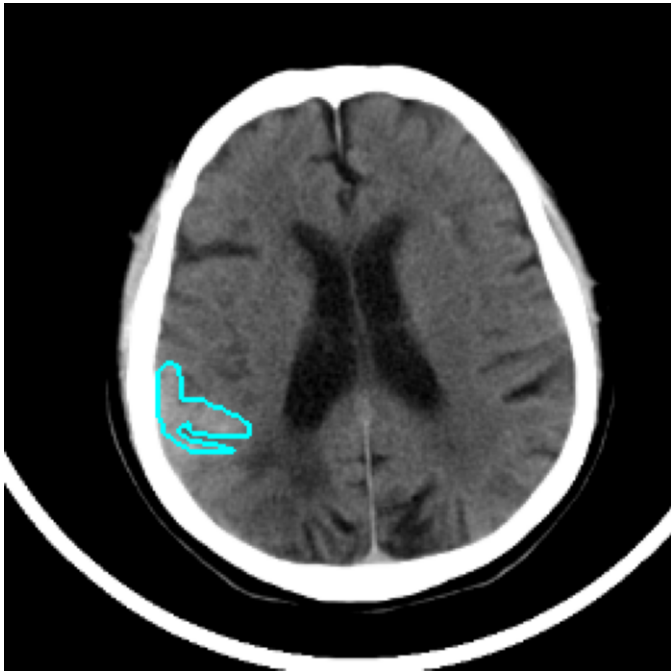

Axial Eval Composite

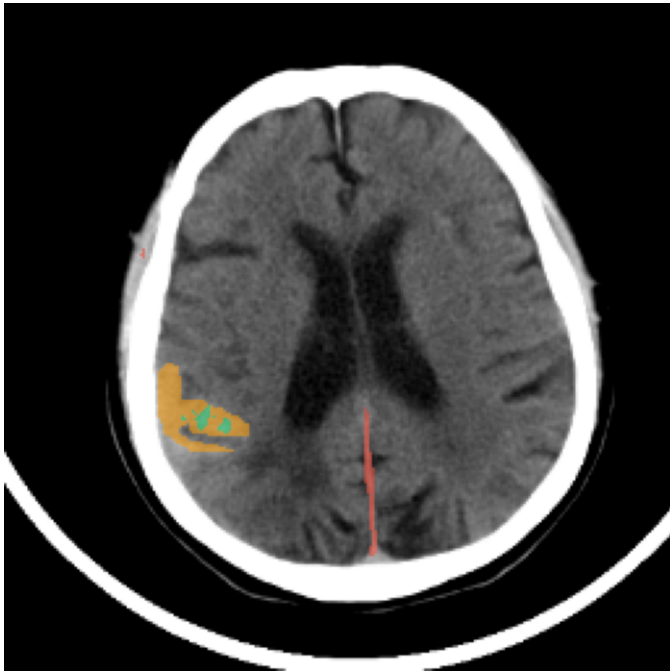

Patient: BHSD_0077
Dice: 0.0143 | IoU: 0.0072
Prec: 0.0077 | Rec: 0.1054 | Spec: 0.9982
TP: 59 | FP: 7636 | FN: 501 | TN: 4186108
GT Vol: 560 | Pred Vol: 7695
Over-seg: +1363.6% | Under-seg: -89.5%

Diagnosis:
Model struggled to segment small lesion structure.

- True Positive (TP)
- False Positive (FP)
- False Negative (FN)
- Ground Truth

Coronal Image



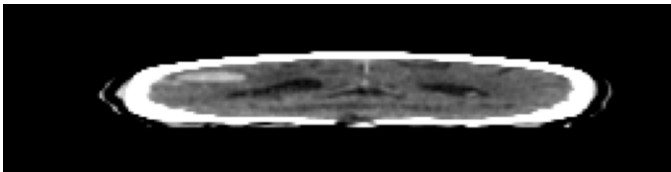

Coronal Ground Truth



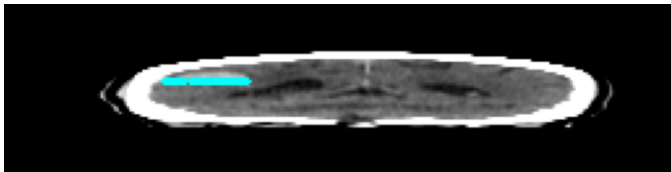

Coronal Eval Composite



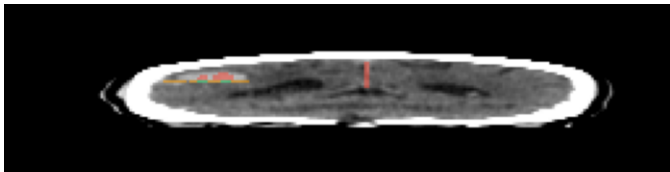

Sagittal Image



Sagittal Ground Truth



Sagittal Eval Composite

