Axial Image



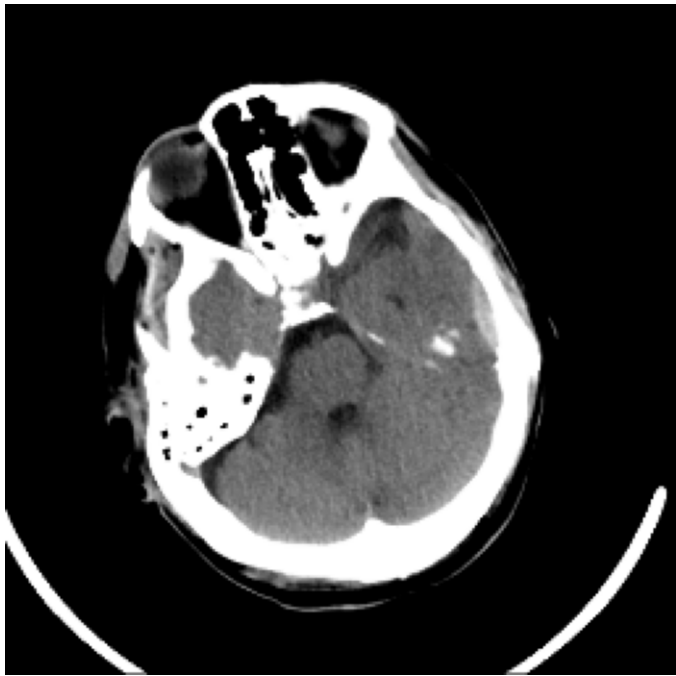

Axial Ground Truth



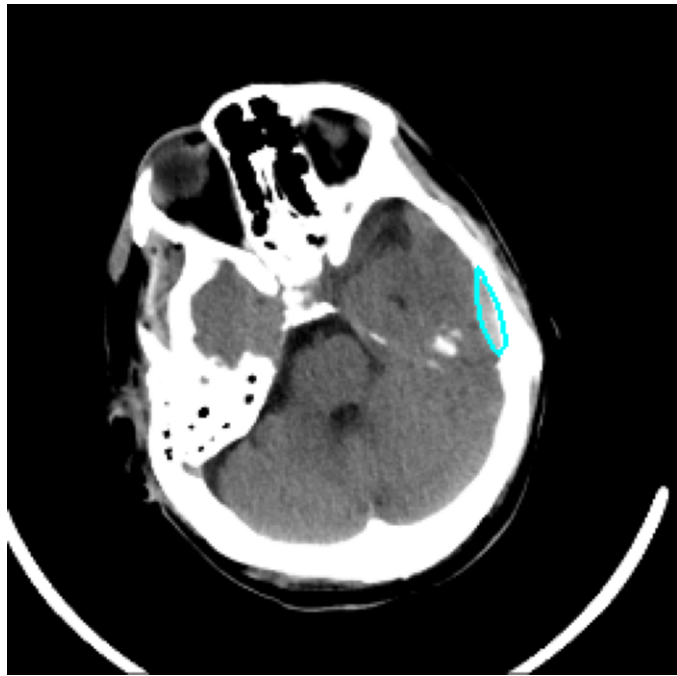

Axial Eval Composite

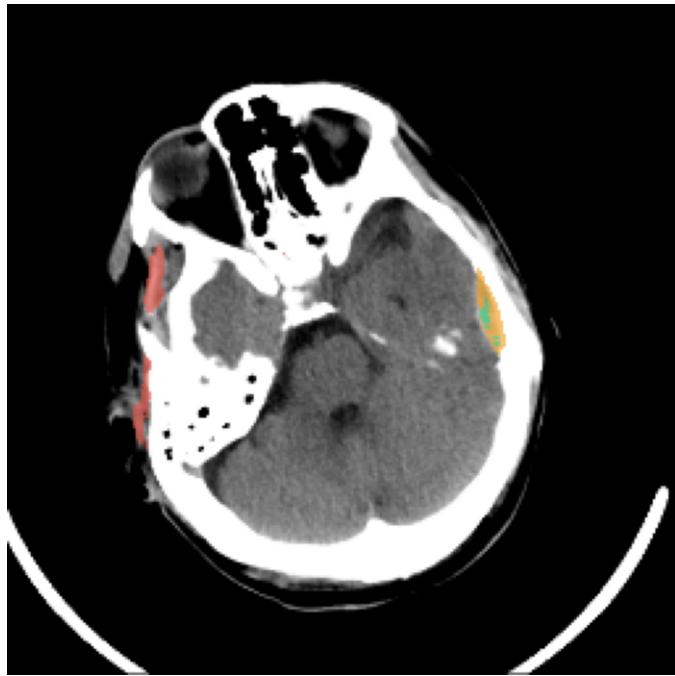

Patient: BHSD_0074
Dice: 0.0729 | IoU: 0.0378
Prec: 0.0400 | Rec: 0.4074 | Spec: 0.9977
TP: 409 | FP: 9806 | FN: 595 | TN: 4183494
GT Vol: 1004 | Pred Vol: 10215
Over-seg: +976.7% | Under-seg: -59.3%

Diagnosis:
Severe over-segmentation; spurious false-positive clusters present.

True Positive (TP)
False Positive (FP)
False Negative (FN)
Ground Truth

Coronal Image



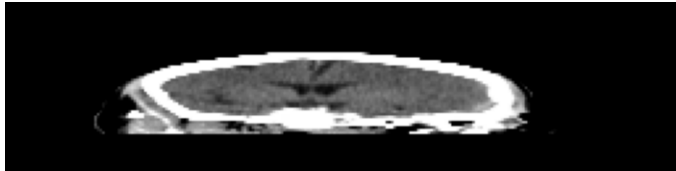

Coronal Ground Truth



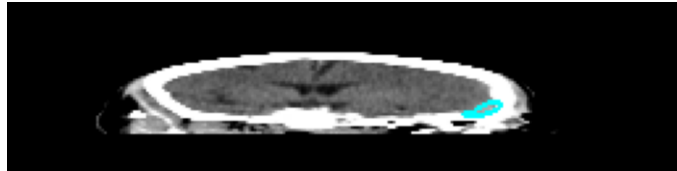

Coronal Eval Composite



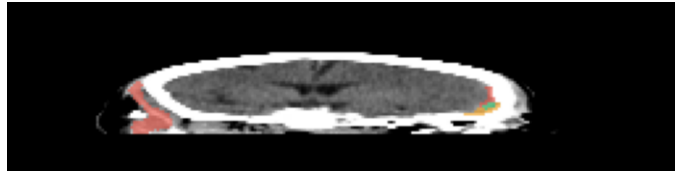

Sagittal Image



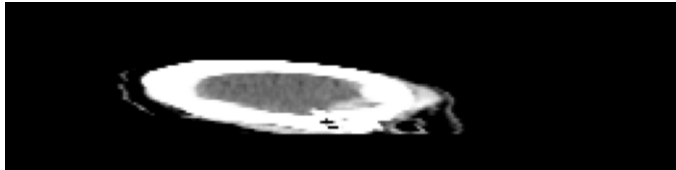

Sagittal Ground Truth



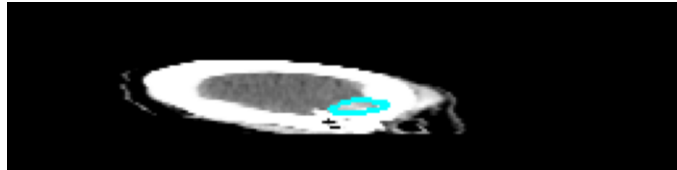

Sagittal Eval Composite

