Axial Image



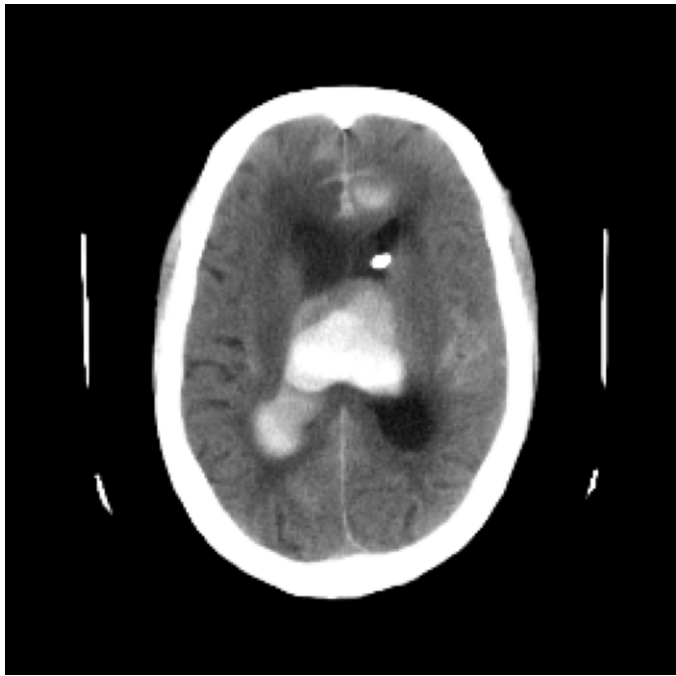

Axial Ground Truth



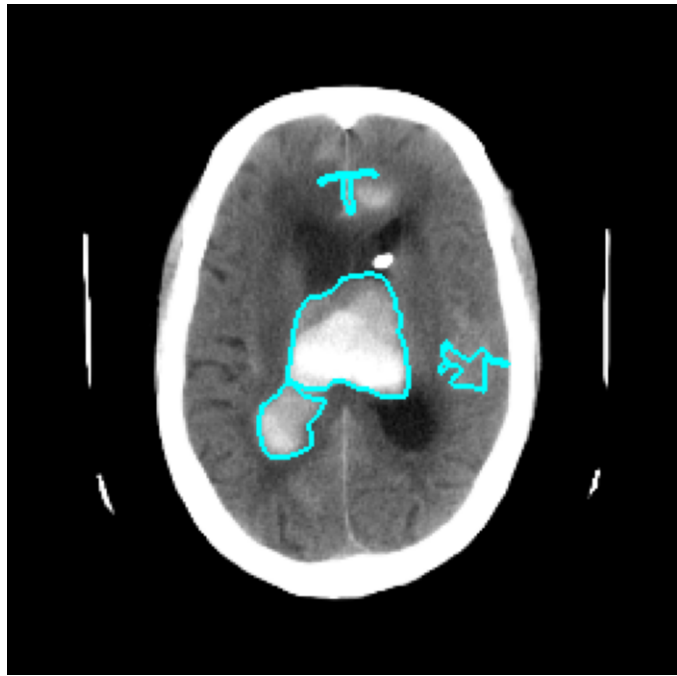

Axial Eval Composite

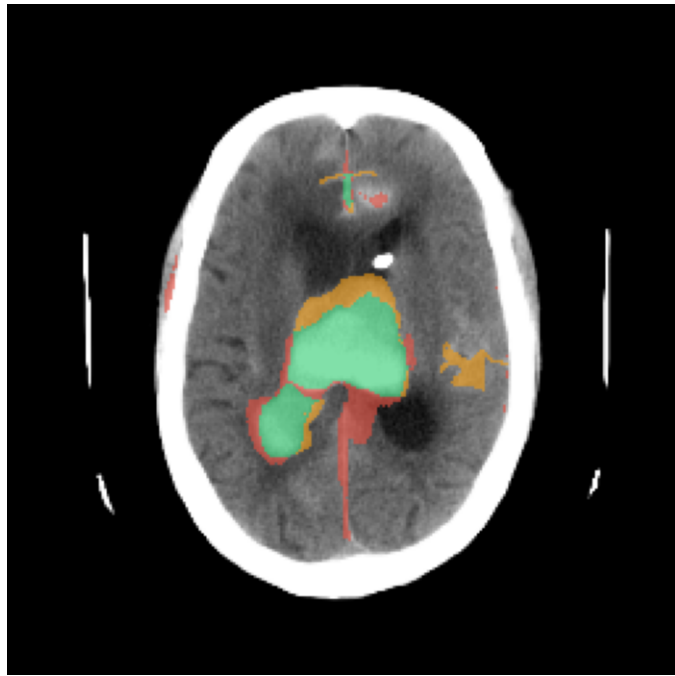

Patient: BHSD_0003
Dice: 0.4435 | IoU: 0.2849
Prec: 0.3129 | Rec: 0.7611 | Spec: 0.9951
TP: 9311 | FP: 20449 | FN: 2922 | TN: 4161622
GT Vol: 12233 | Pred Vol: 29760
Over-seg: +167.2% | Under-seg: -23.9%

Diagnosis:
Severe over-segmentation; spurious false-positive clusters present.

True Positive (TP)
False Positive (FP)
False Negative (FN)
Ground Truth

Coronal Image



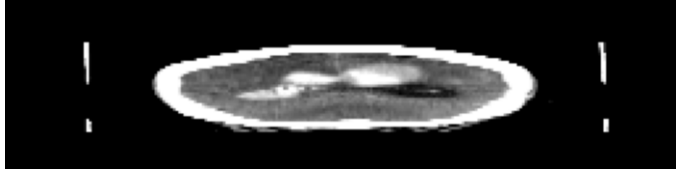

Coronal Ground Truth



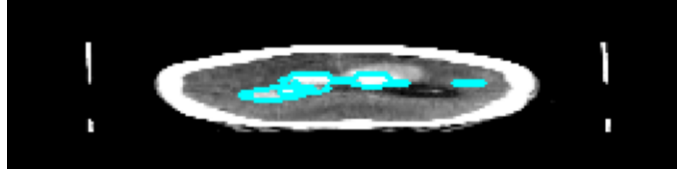

Coronal Eval Composite



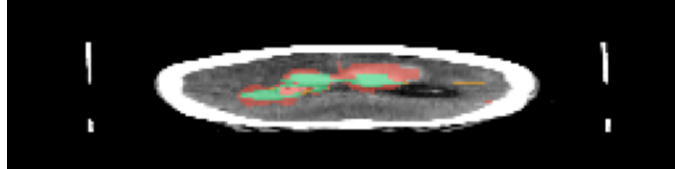

Sagittal Image



Sagittal Ground Truth



Sagittal Eval Composite

