Axial Image



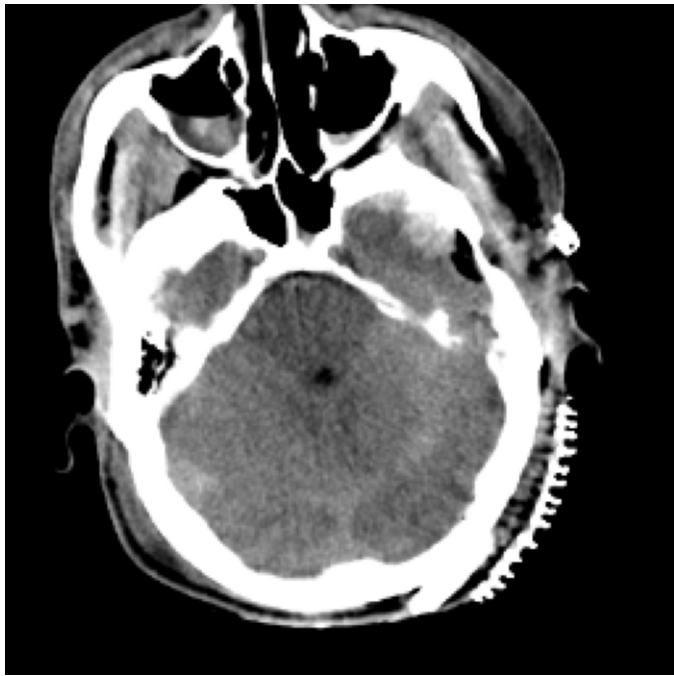

Axial Ground Truth



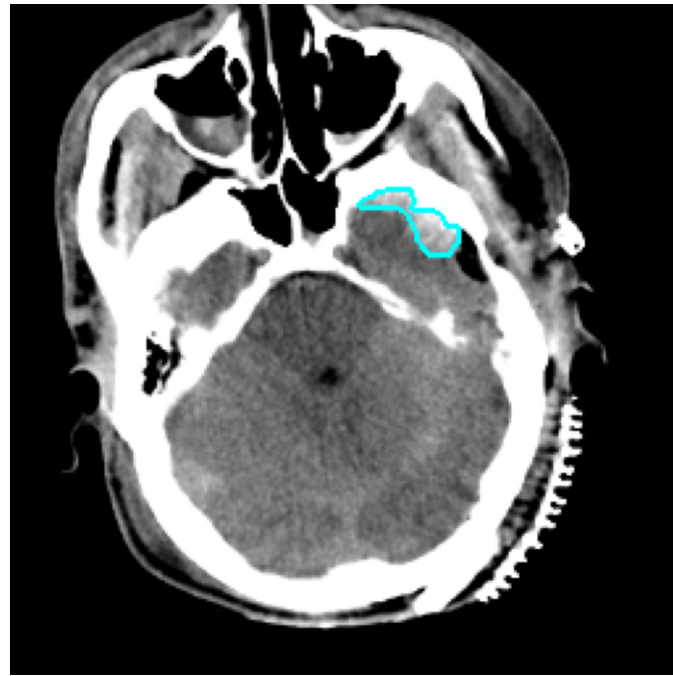

Axial Eval Composite

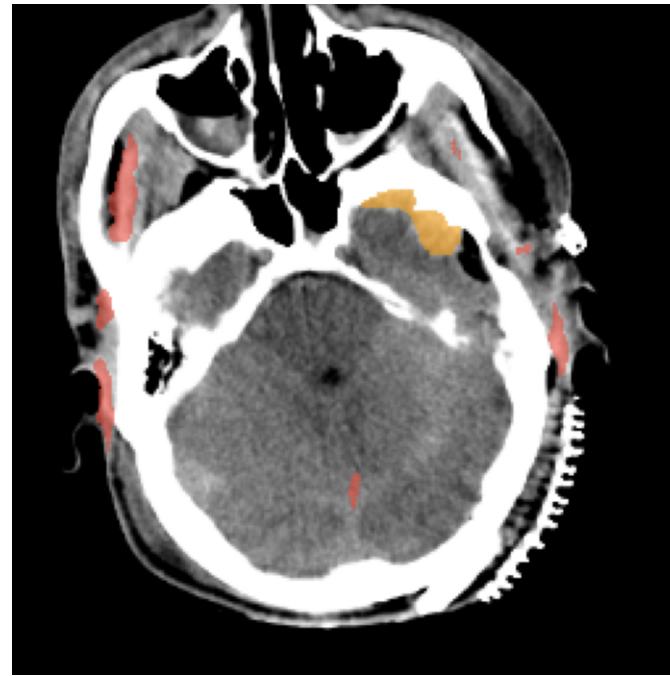

Patient: BHSD_0005
 Dice: 0.0000 | IoU: 0.0000
 Prec: 0.0000 | Rec: 0.0000 | Spec: 0.9955
 TP: 0 | FP: 18946 | FN: 1928 | TN: 4173430
 GT Vol: 1928 | Pred Vol: 18946
 Over-seg: +982.7% | Under-seg: -100.0%

Diagnosis:
 Severe over-segmentation; spurious false-positive clusters present.

True Positive (TP)
 False Positive (FP)
 False Negative (FN)
 Ground Truth

Coronal Image



Coronal Ground Truth



Coronal Eval Composite



Sagittal Image



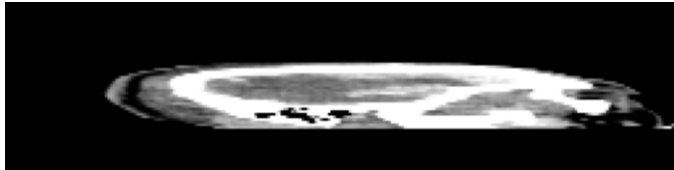

Sagittal Ground Truth



Sagittal Eval Composite

